CNS2 Pathology lab

Rosenthal fibers



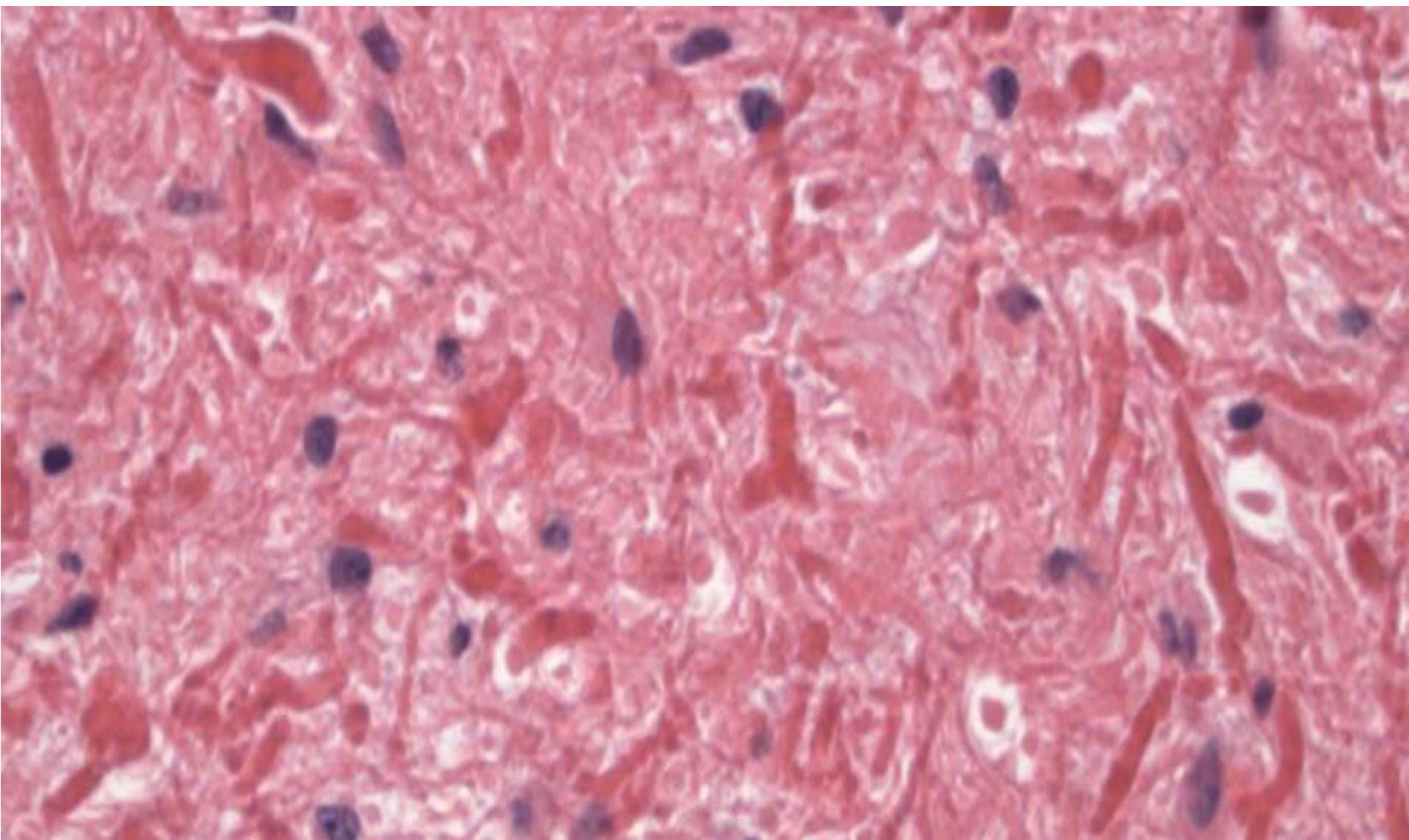

Uncal Herniation



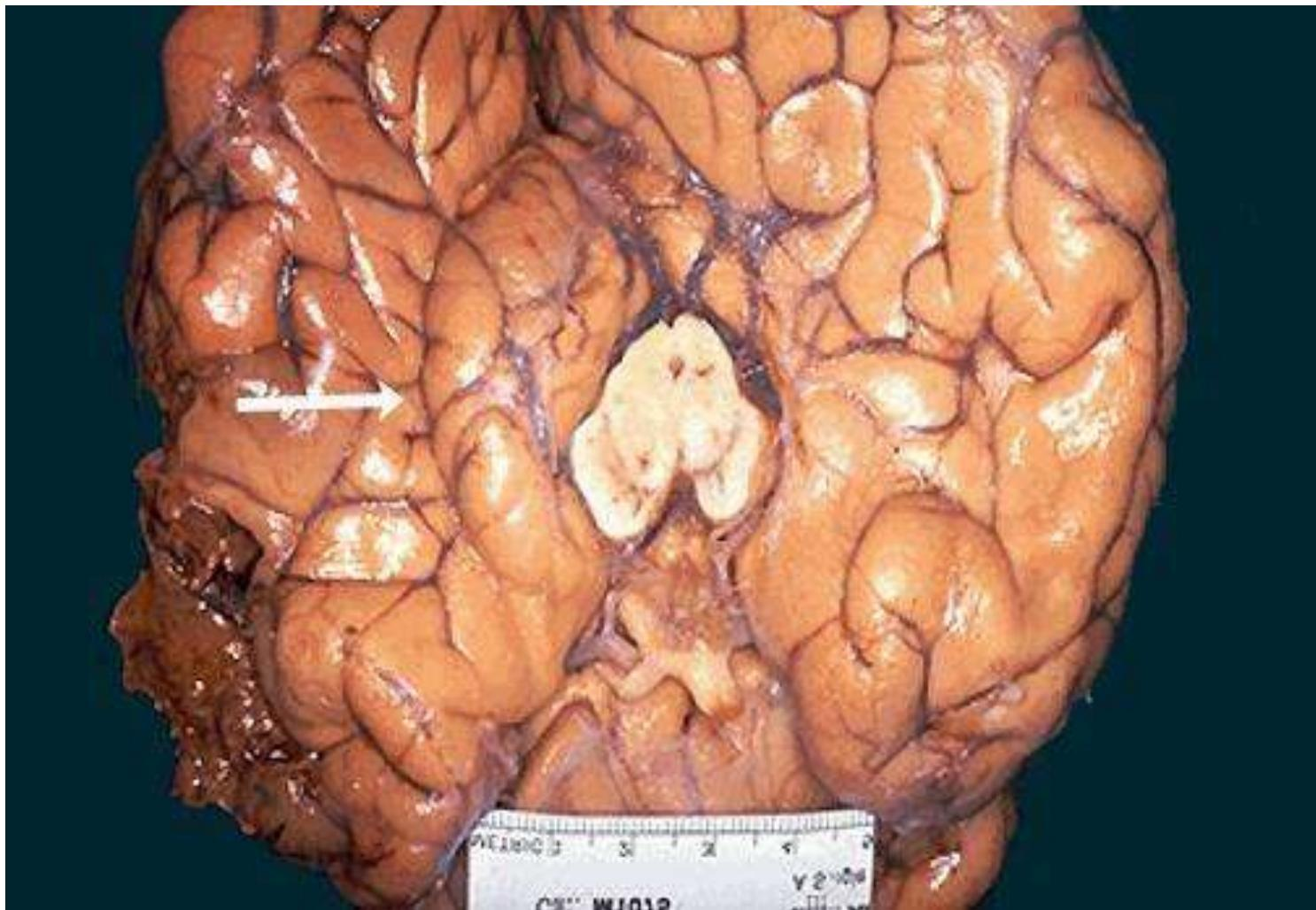

Durett hemorrhage



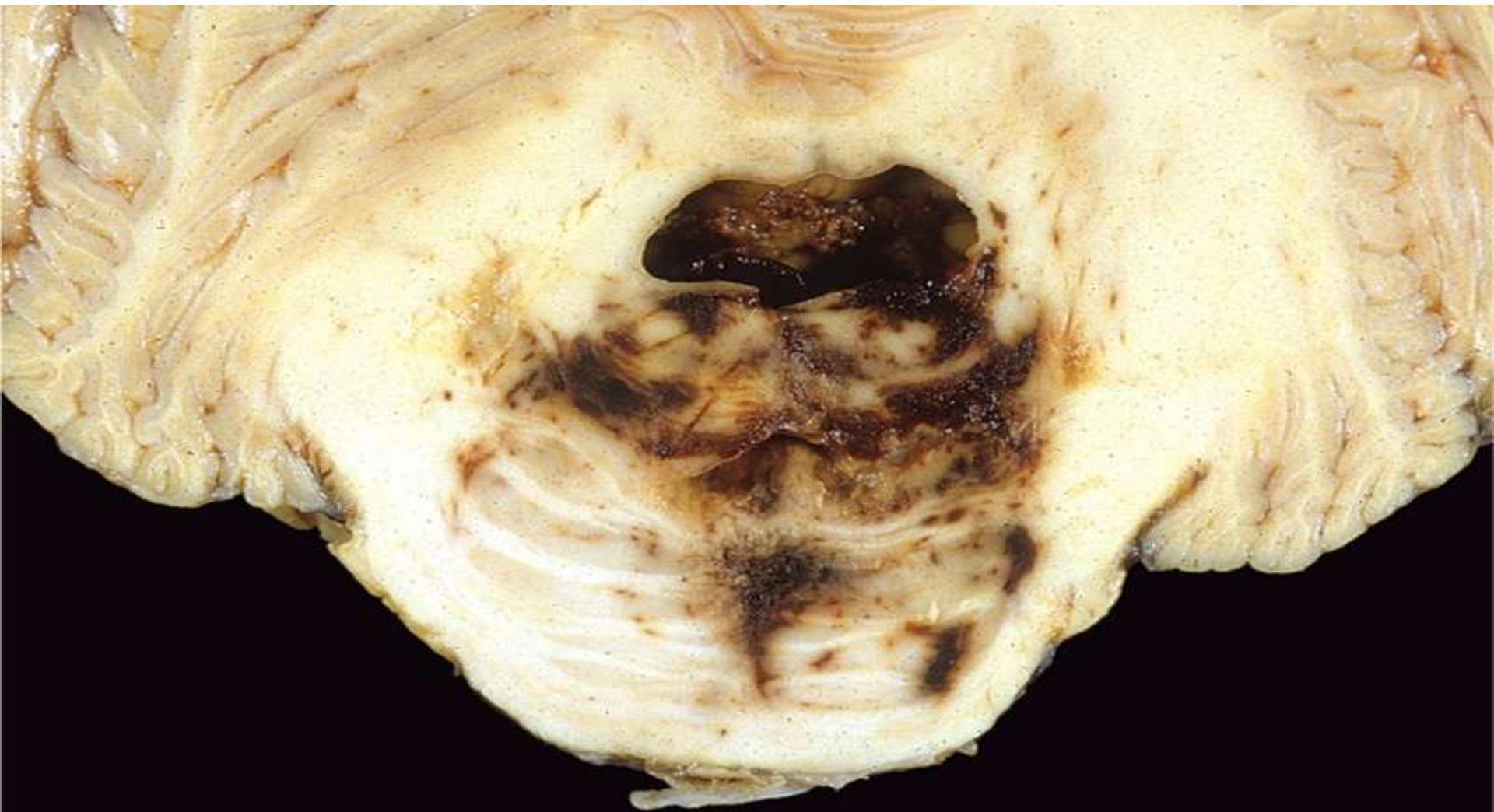

Tonsillar herniation



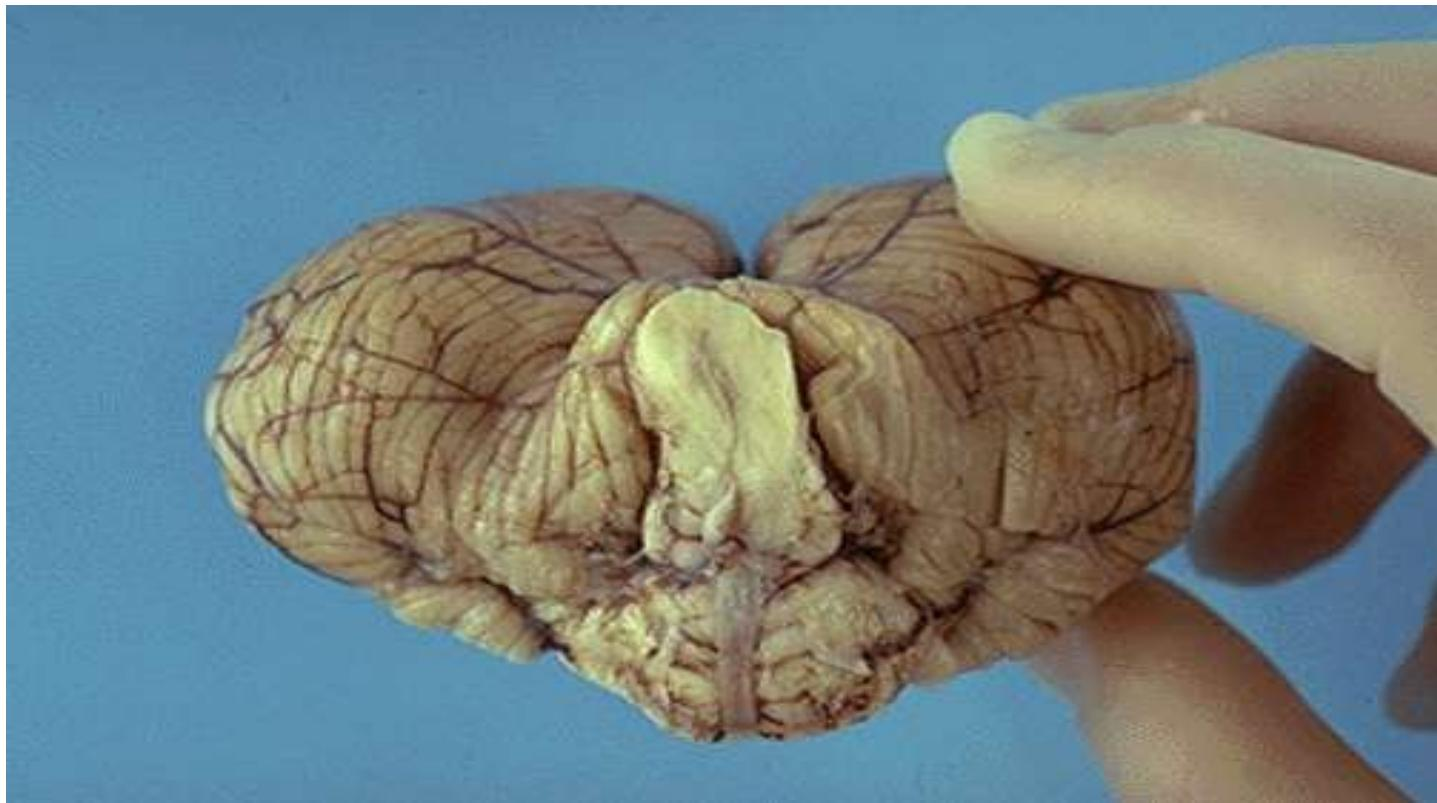

Lacunar infarct in the Pons



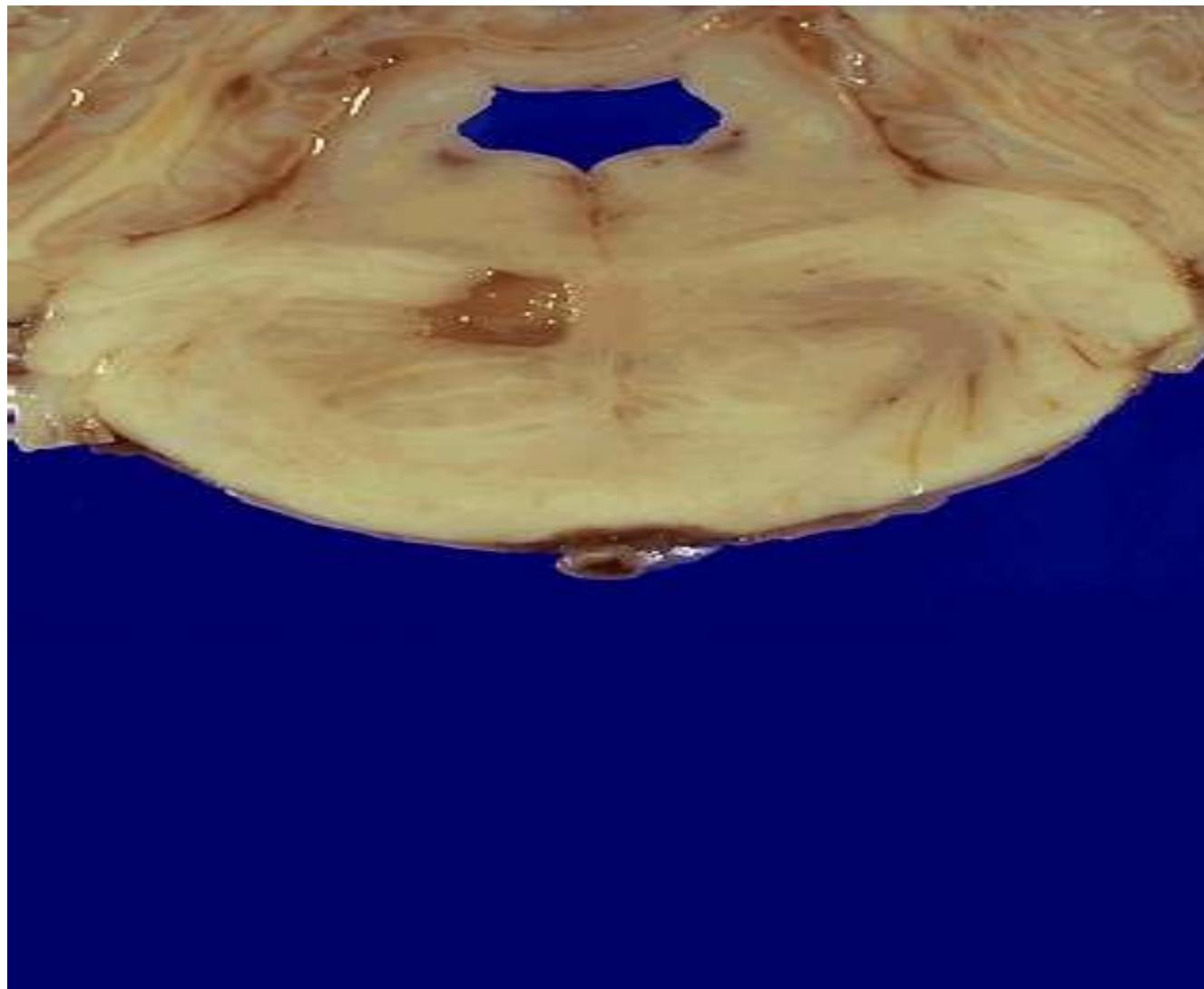

Lobar intraparenchymal hemorrhages



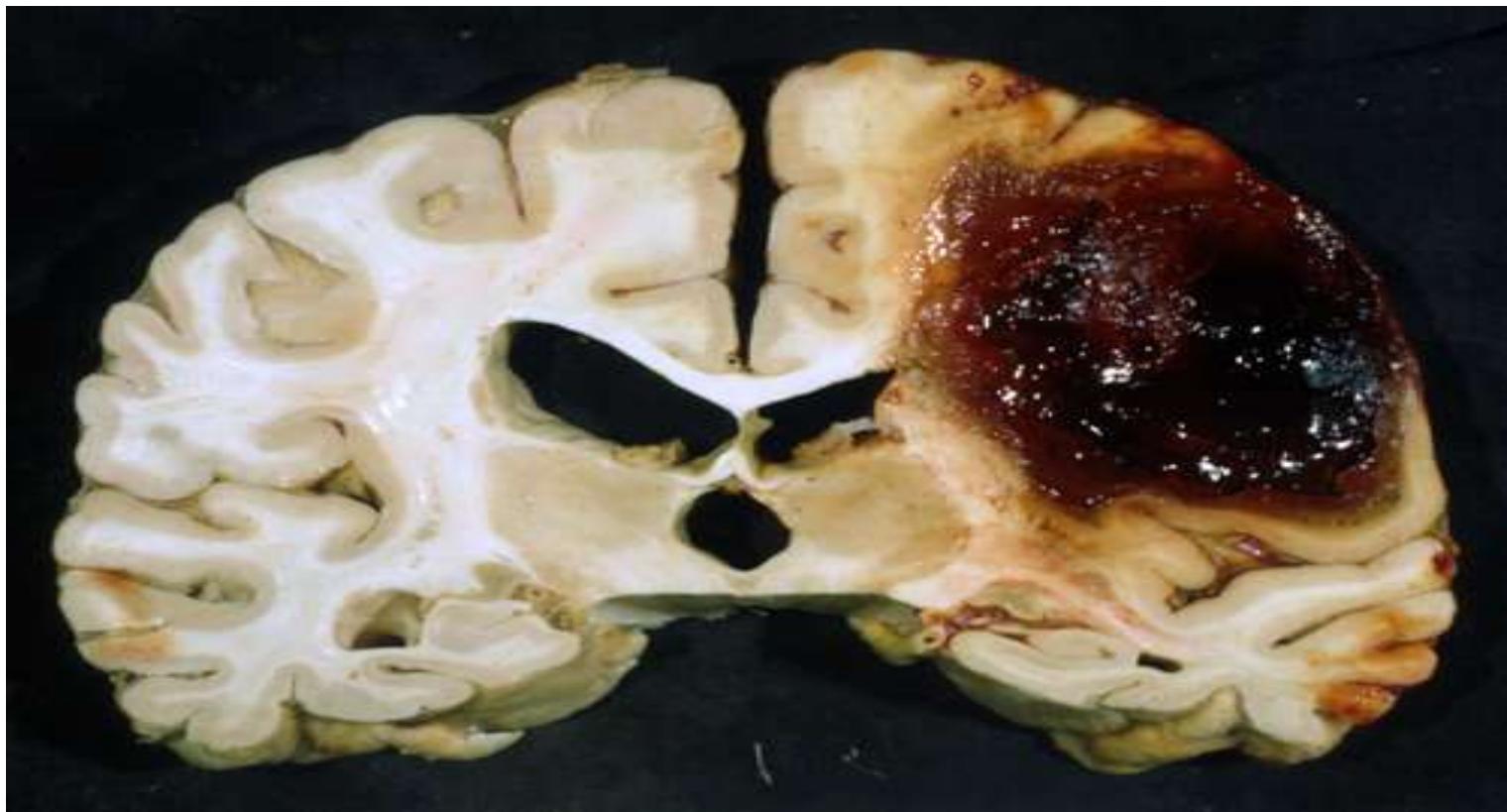

Basal ganglia hemorrhage



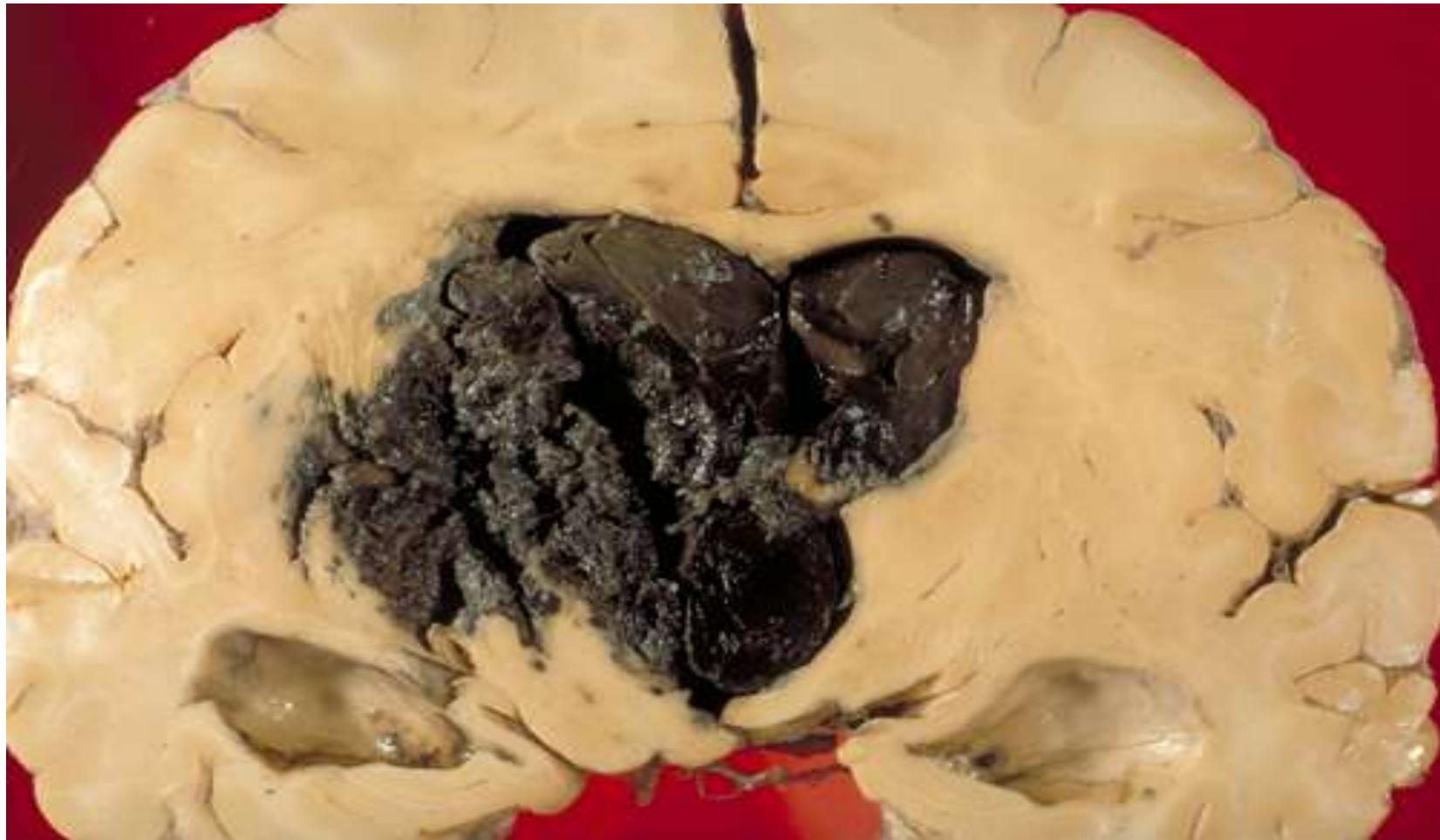

Anaplastic Astrocytoma (WHO grade III)



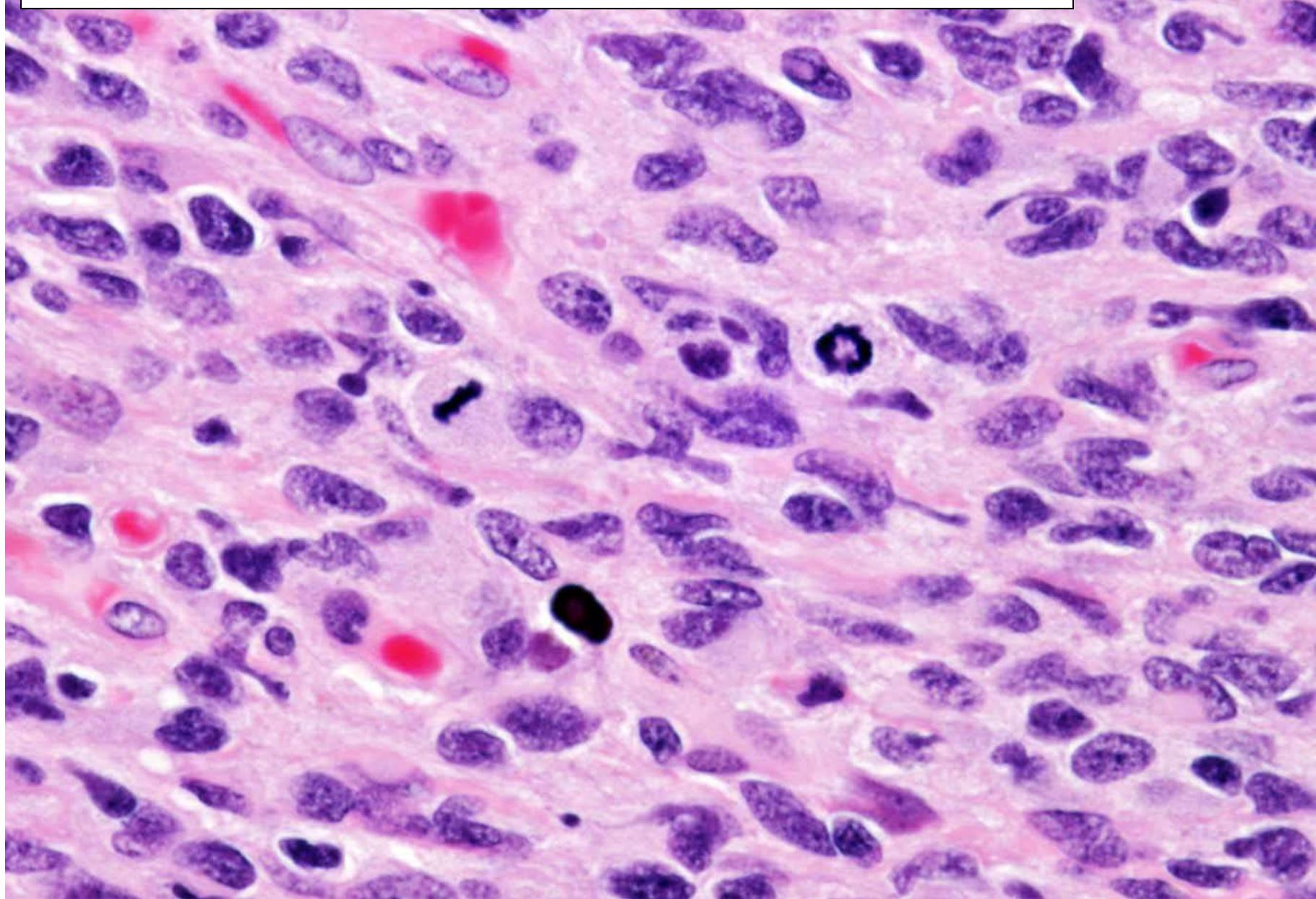

Glioblastoma (WHO grade IV)



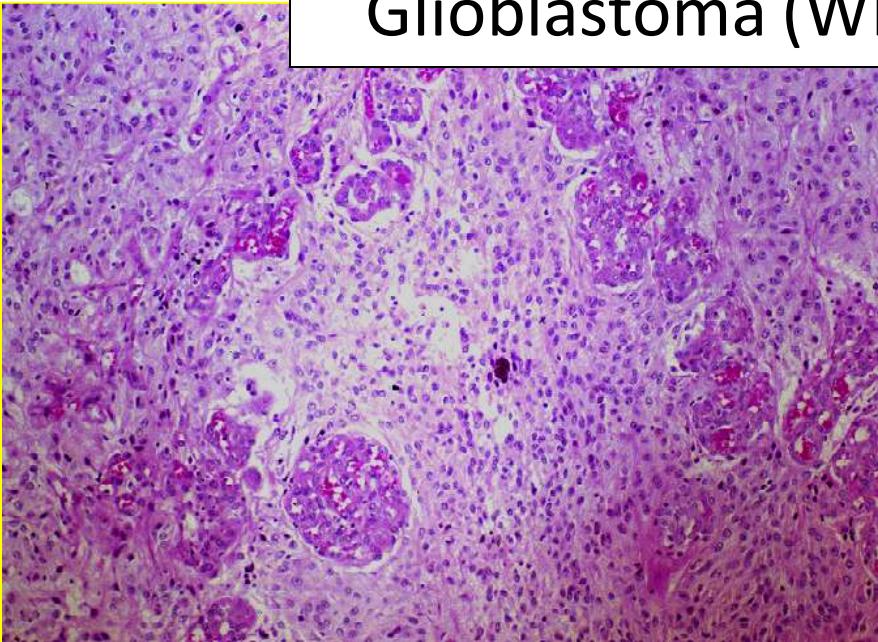

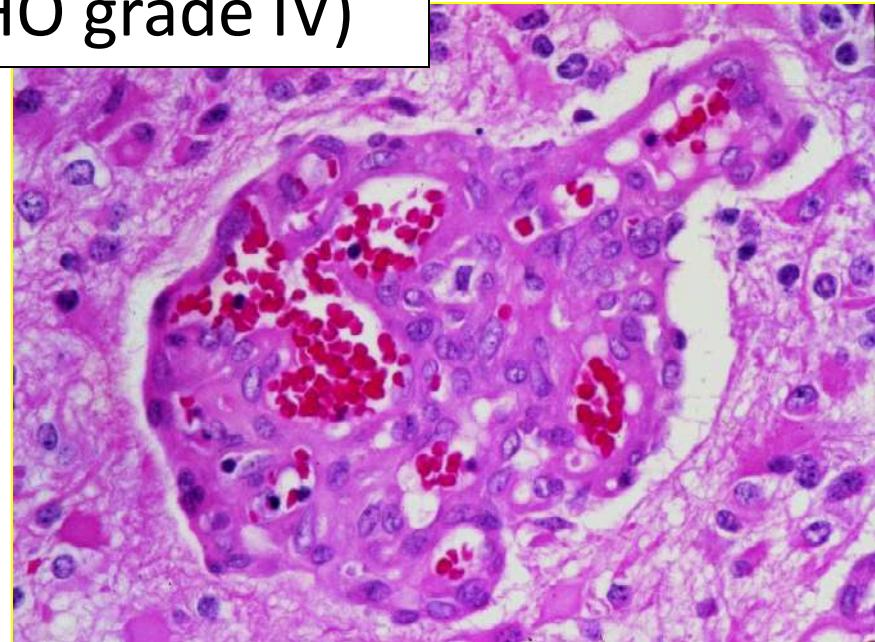

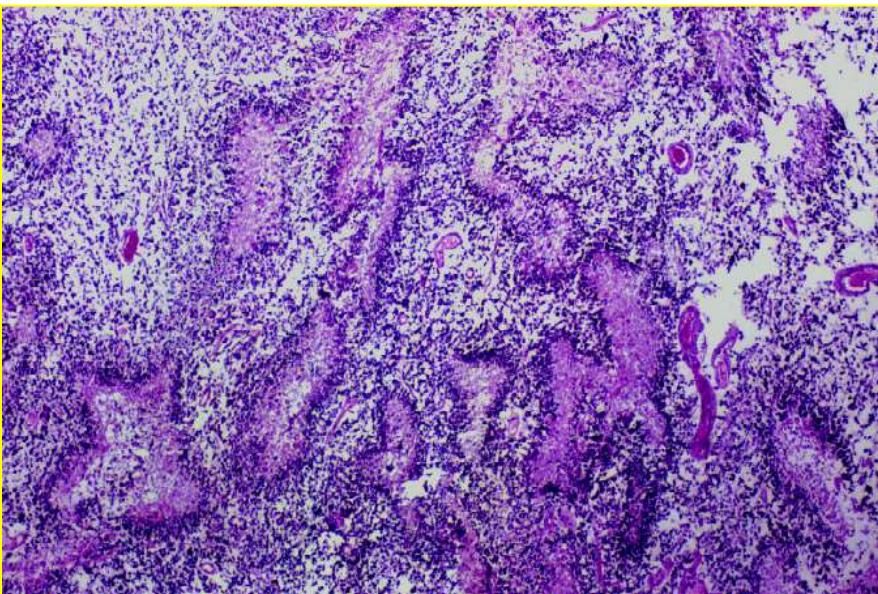

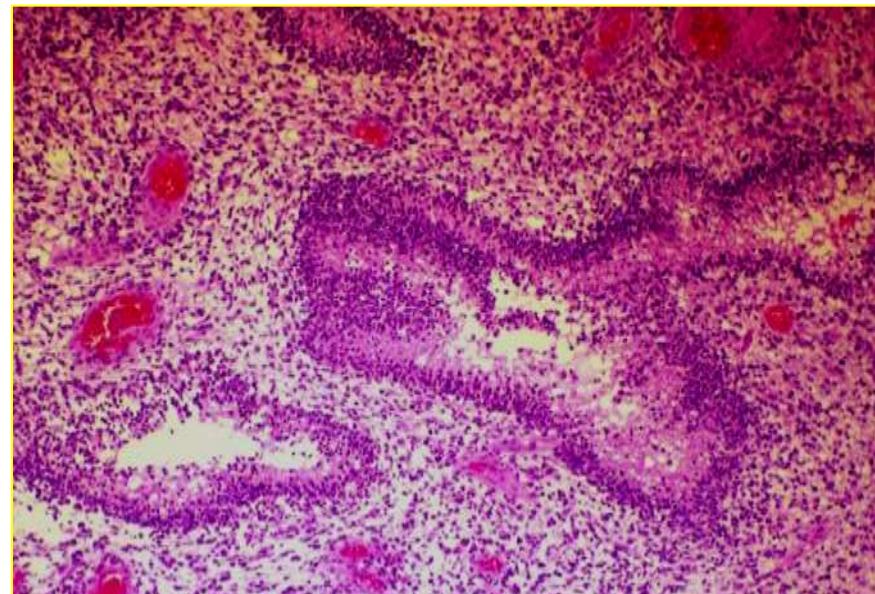

Pilocytic astrocytoma



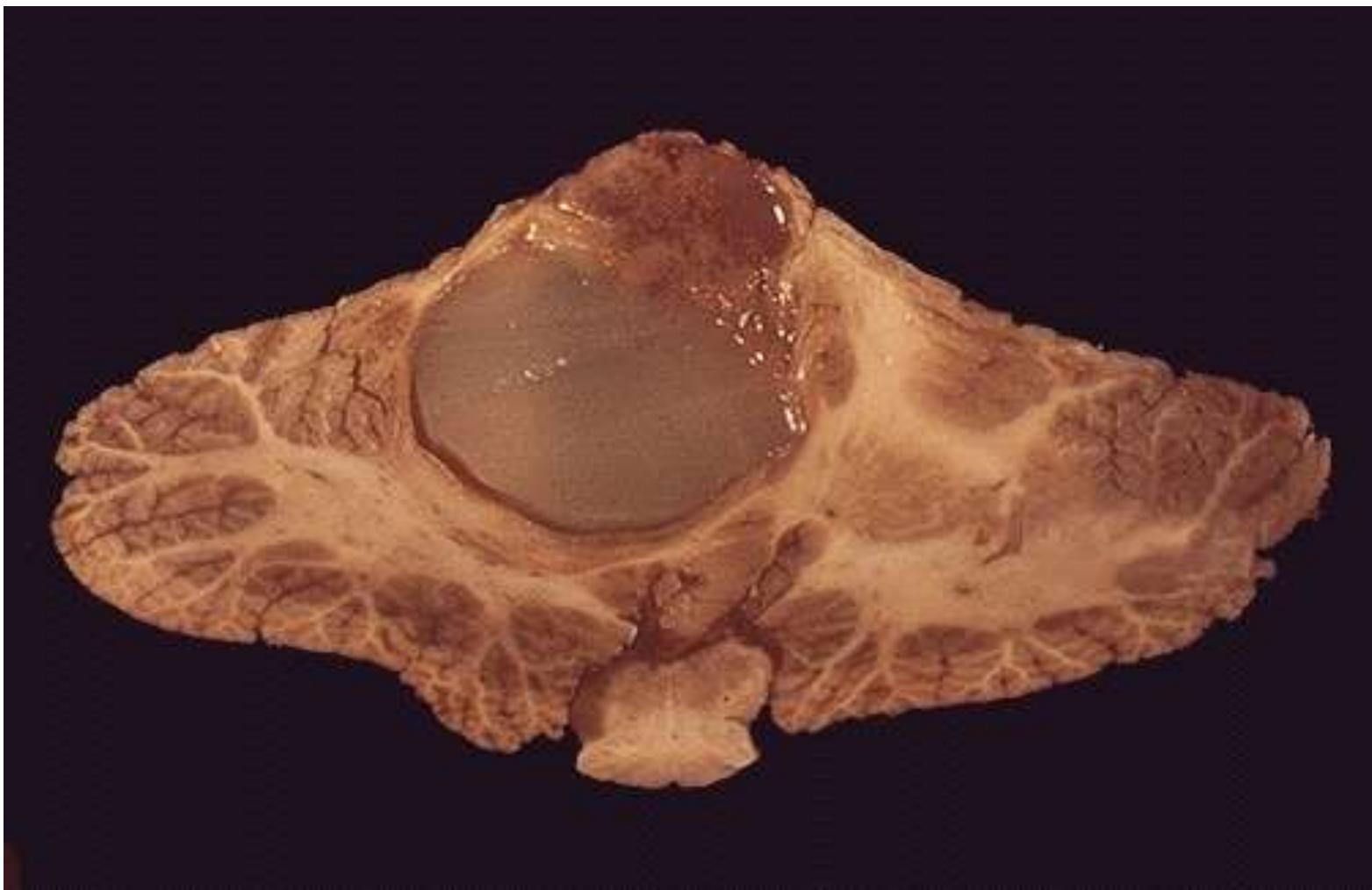

Ependymoma

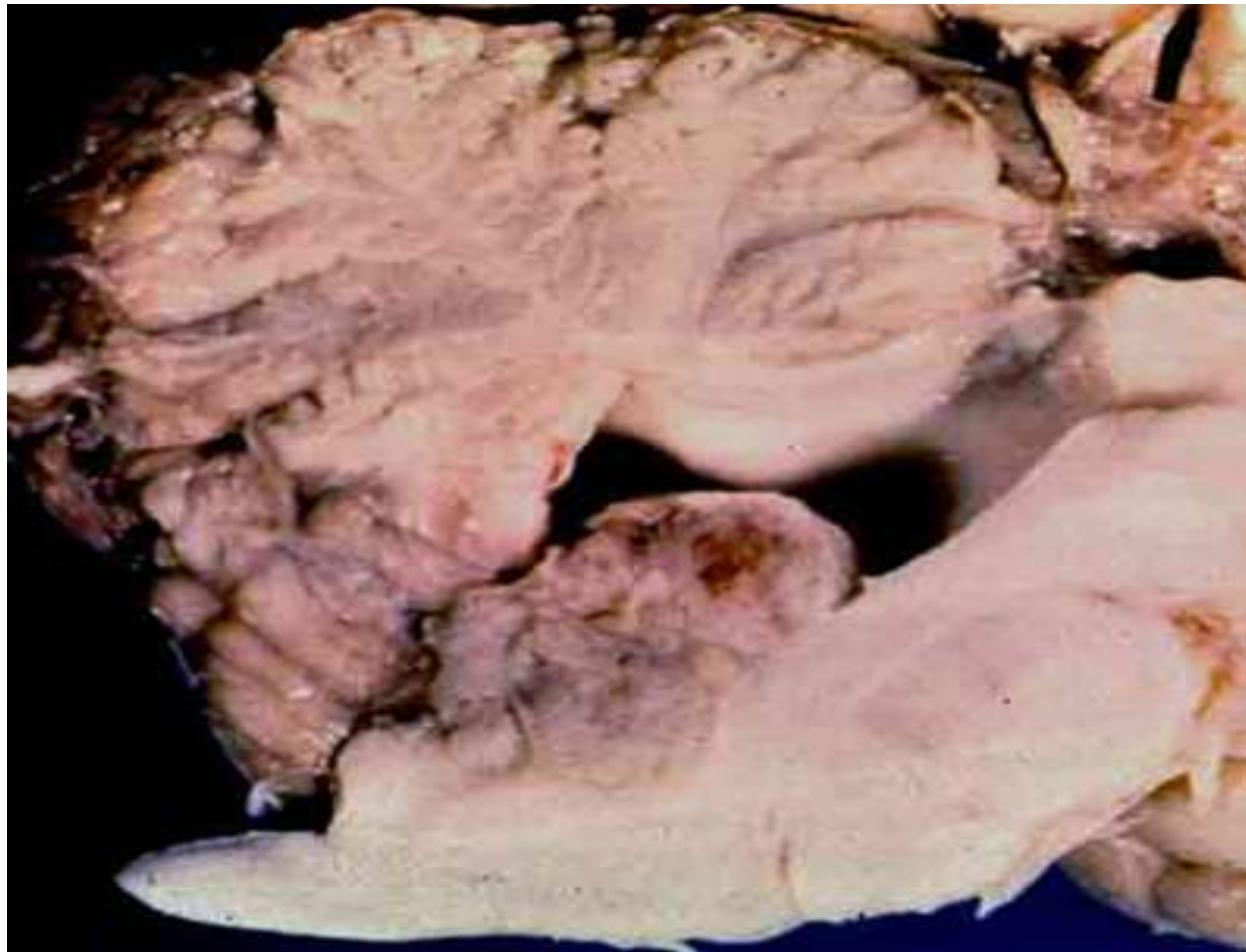

True Rosettes of ependymoma



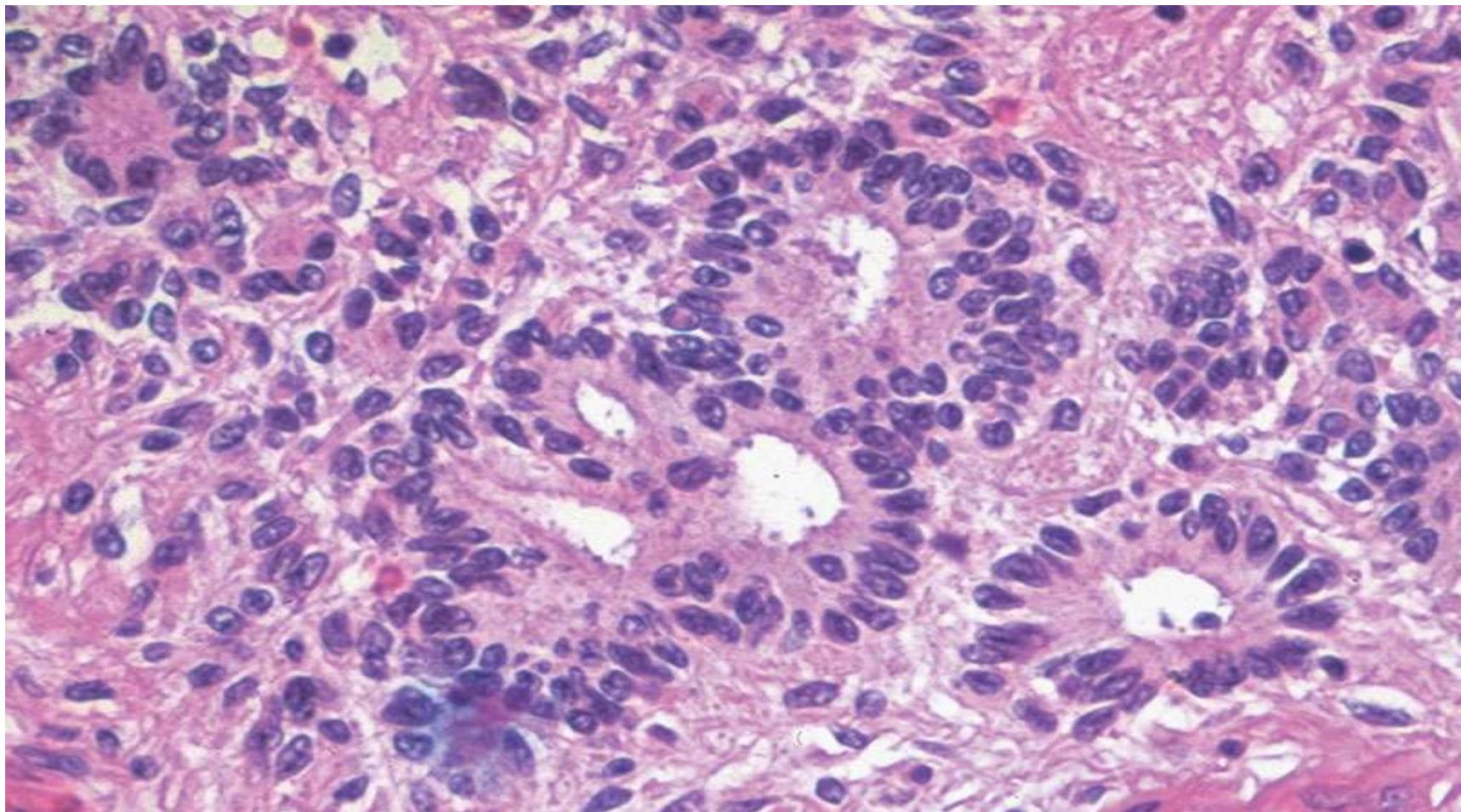

Old contusions





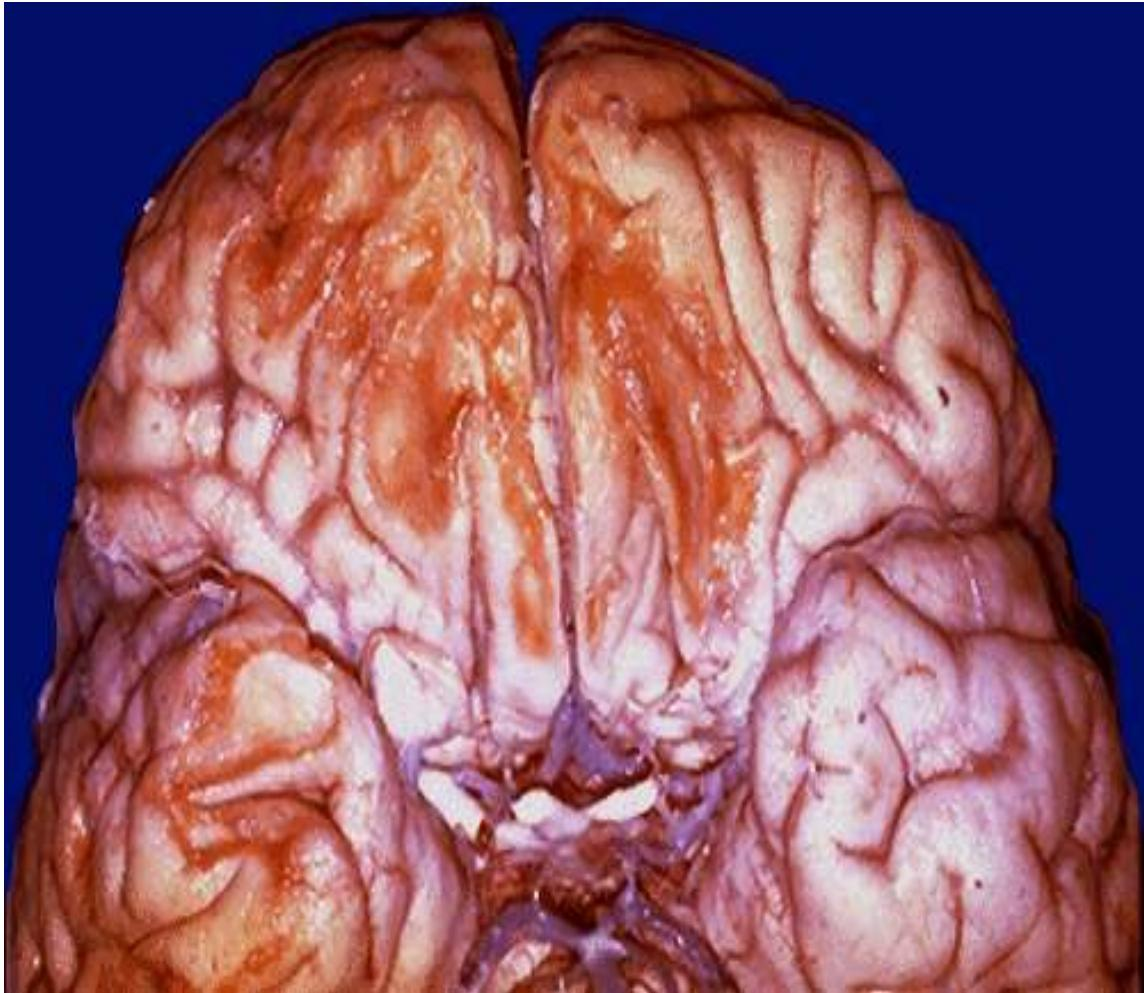

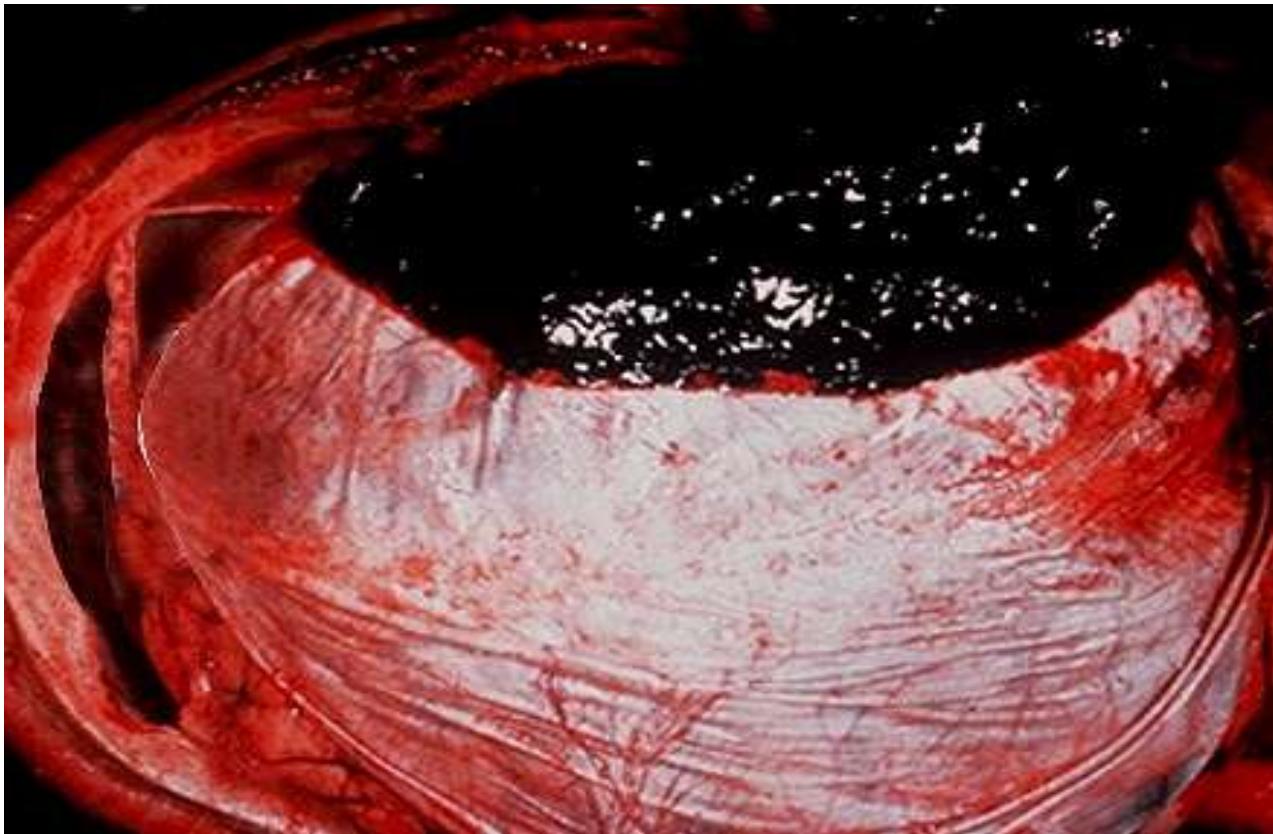

This lesion is caused by:

- A. Tear of middle meningeal artery
- B. Tear of bridging veins
- C. Tear of anterior cerebral artery
- D. Rupture of Berry aneurysm
- E. Hypertension