Cardiovascular system

Elastic Artery (**aorta**) (H&E stain)



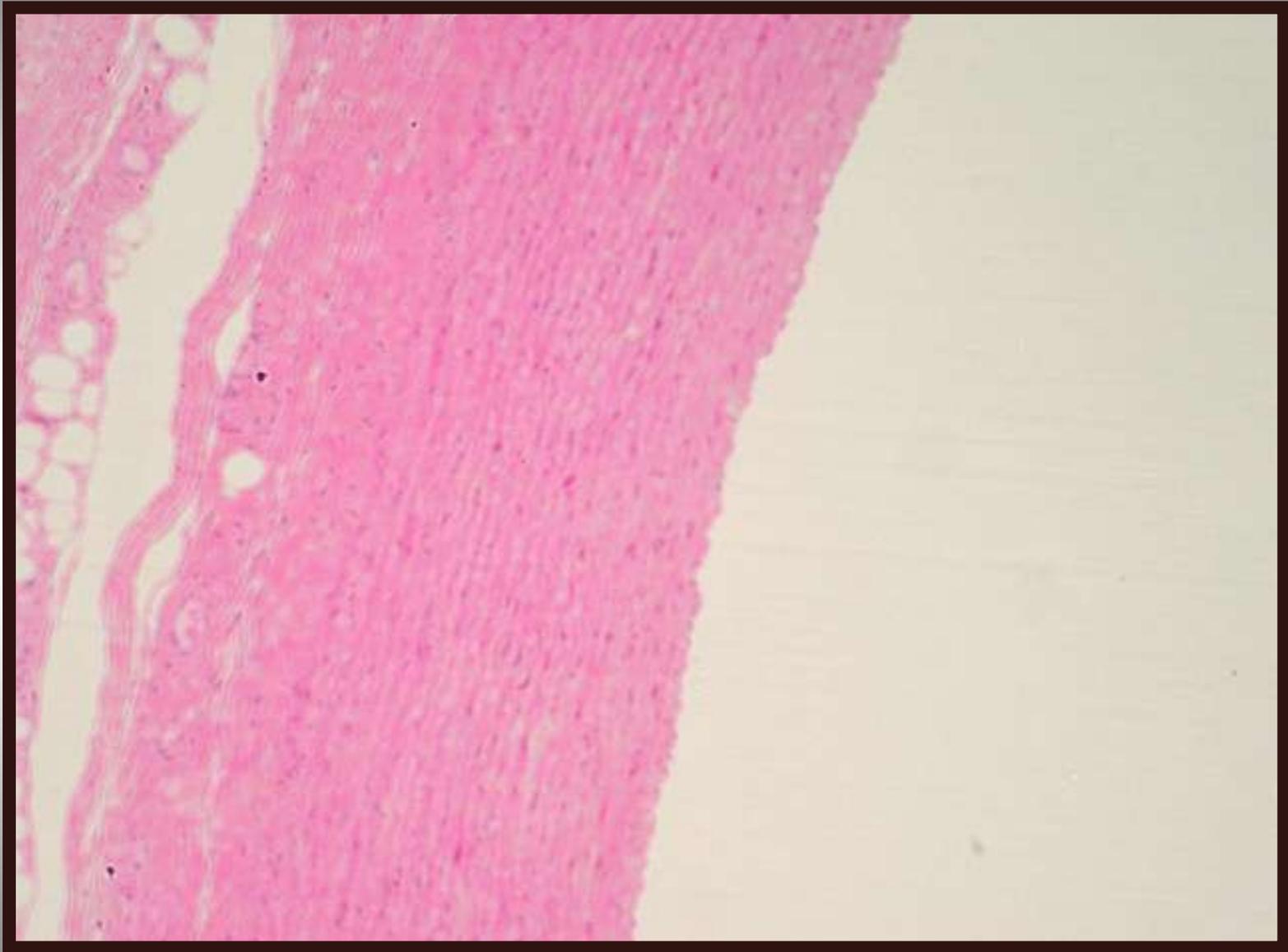

Tunica intima (aorta)



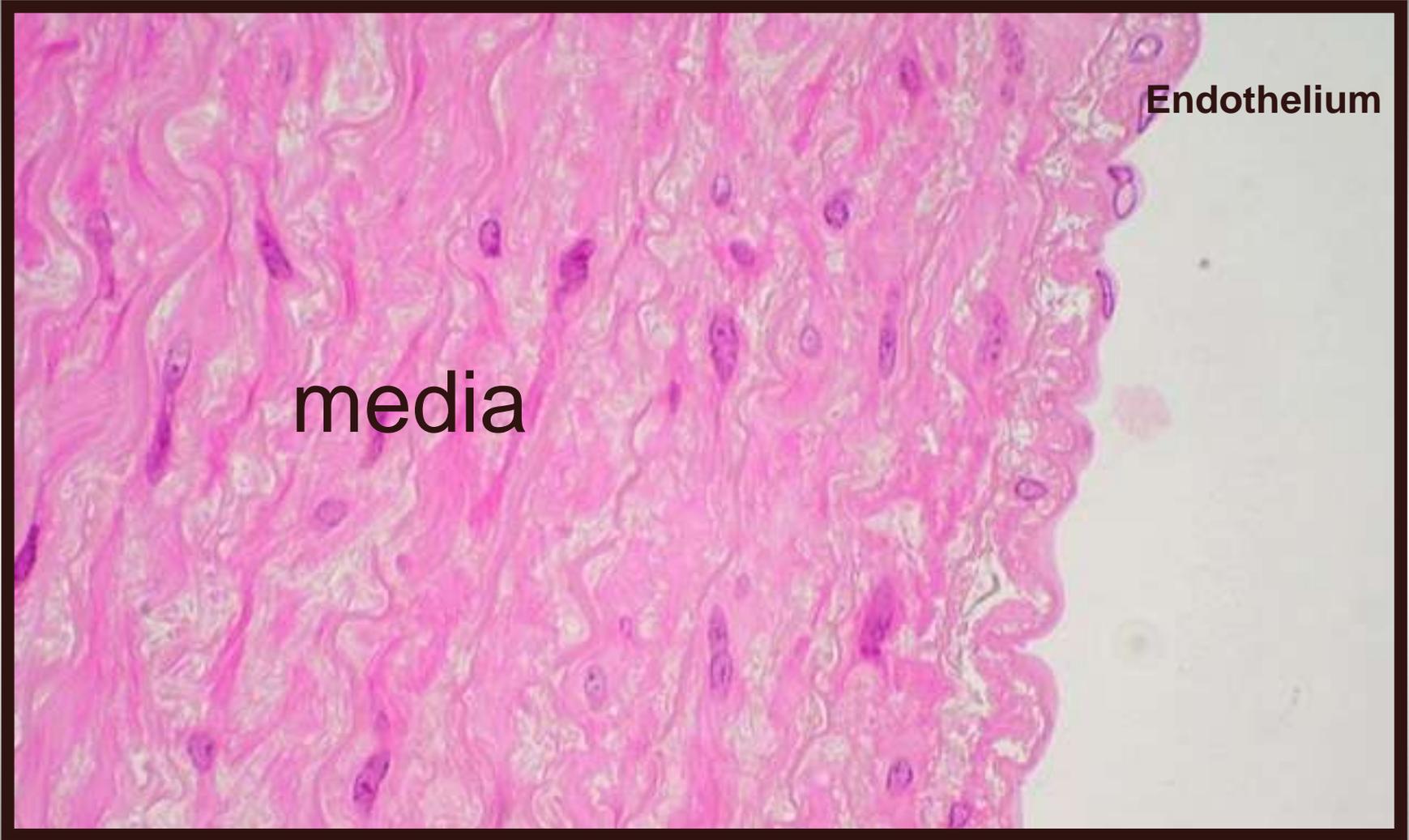

Elastic artery



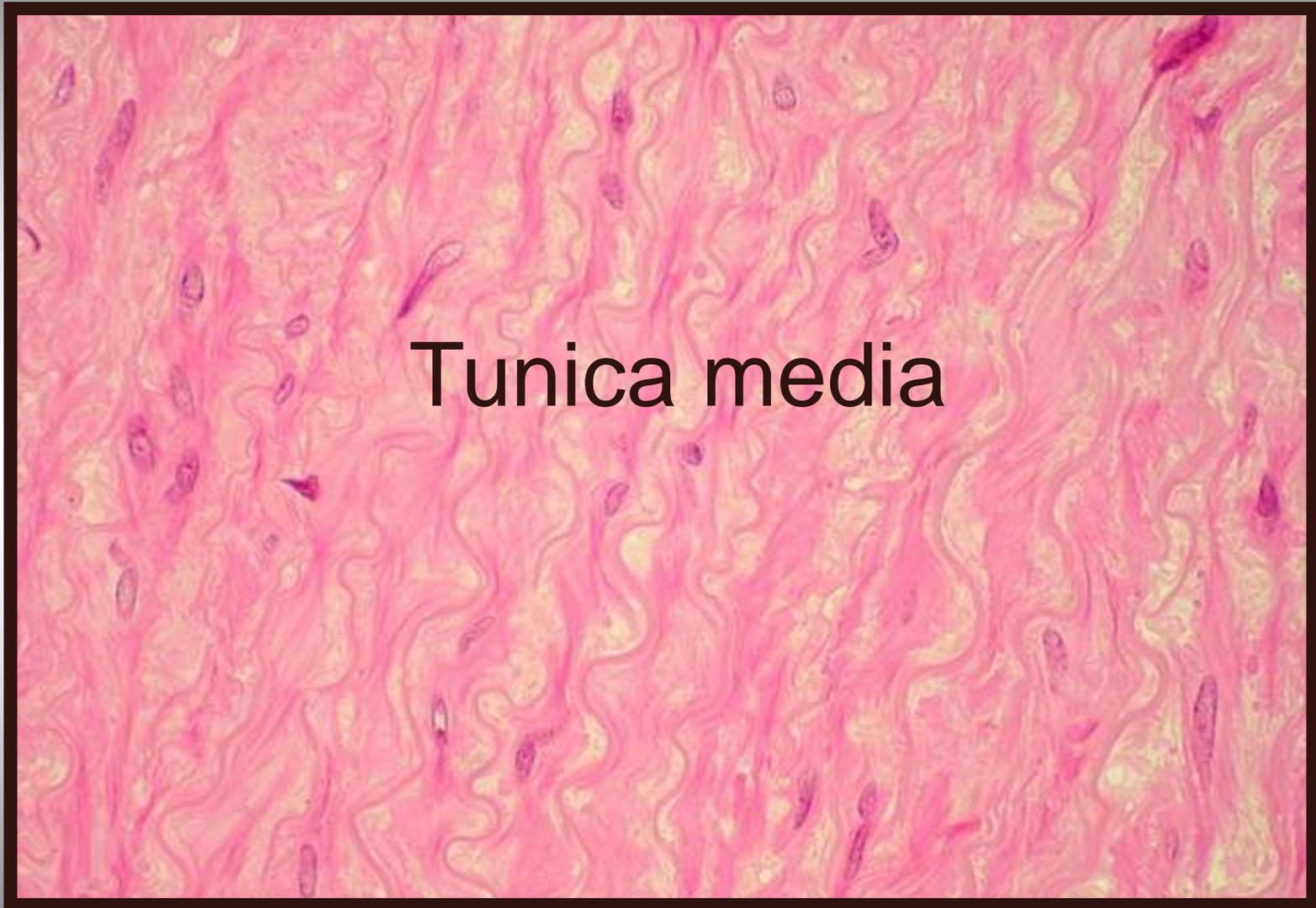

Tunica media



Vasa vasorum

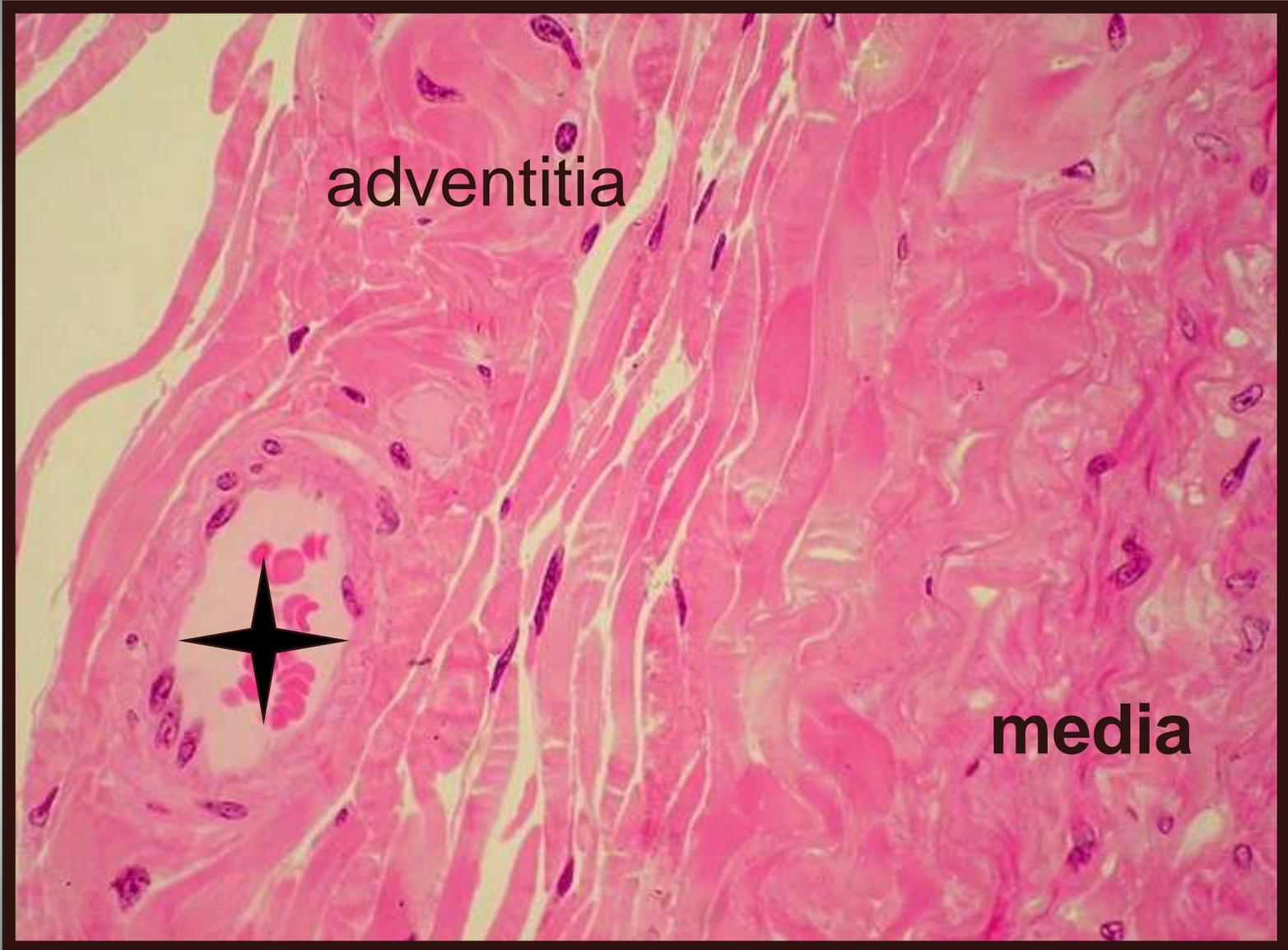

adventitia

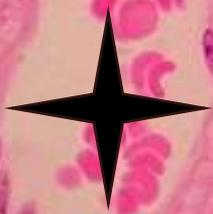

media

Masson's trichrome stain (aorta)



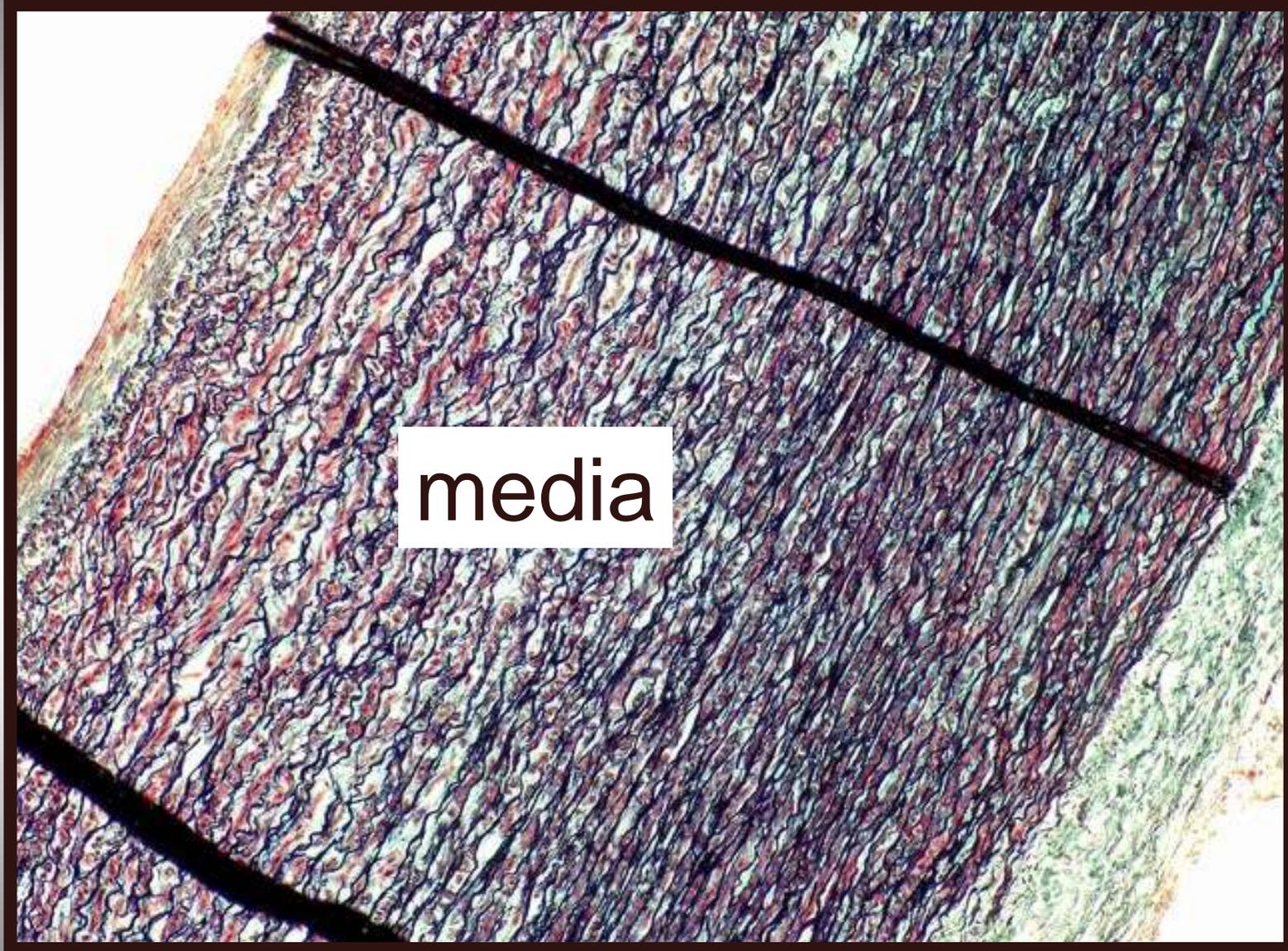

Black=elastic lamina, Red=smooth muscle
Green=collagen



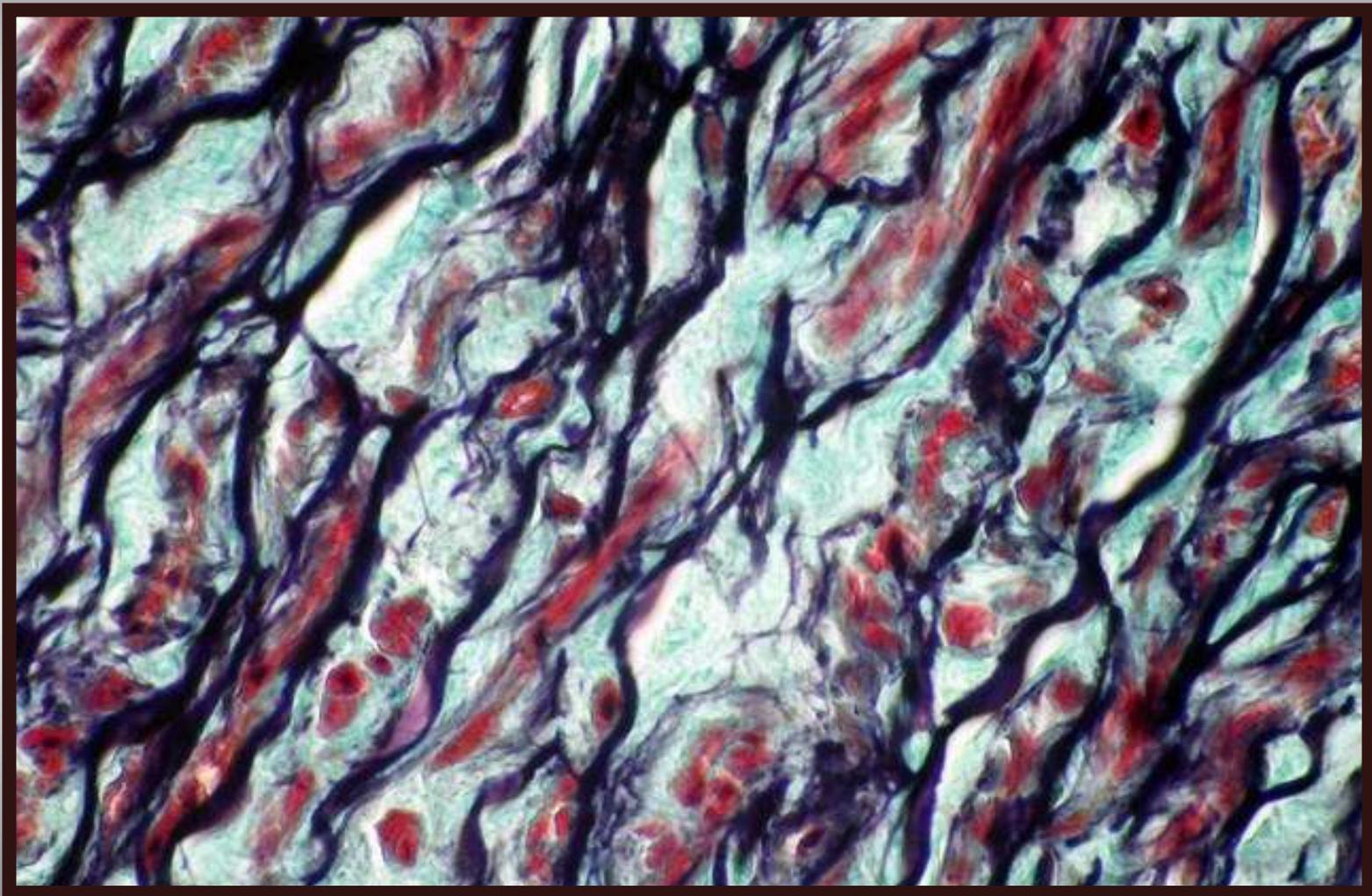

Elastic artery

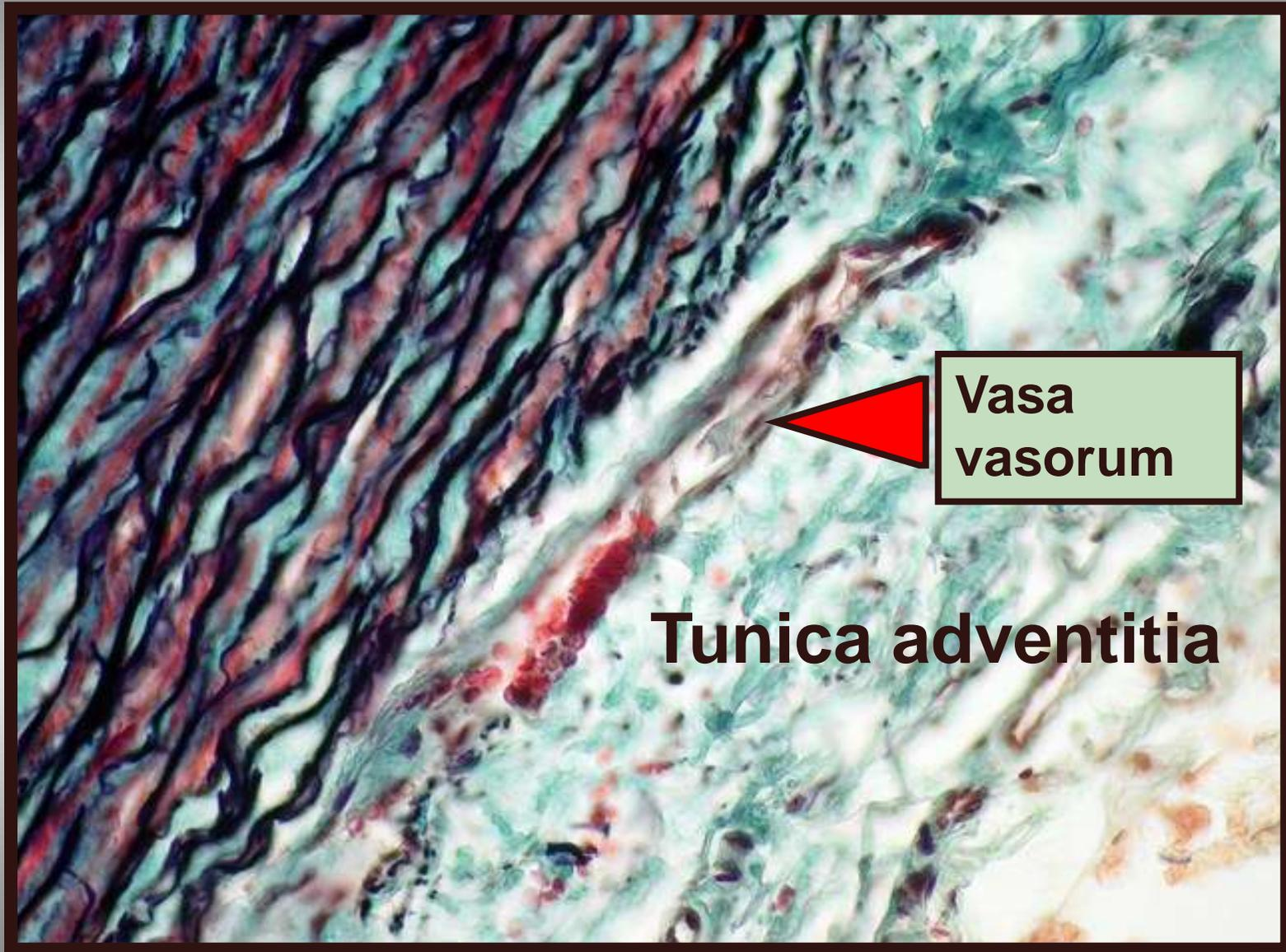

Vasa
vasorum

Tunica adventitia

Elastic artery (van Gieson stain)

TUNICA MEDIA



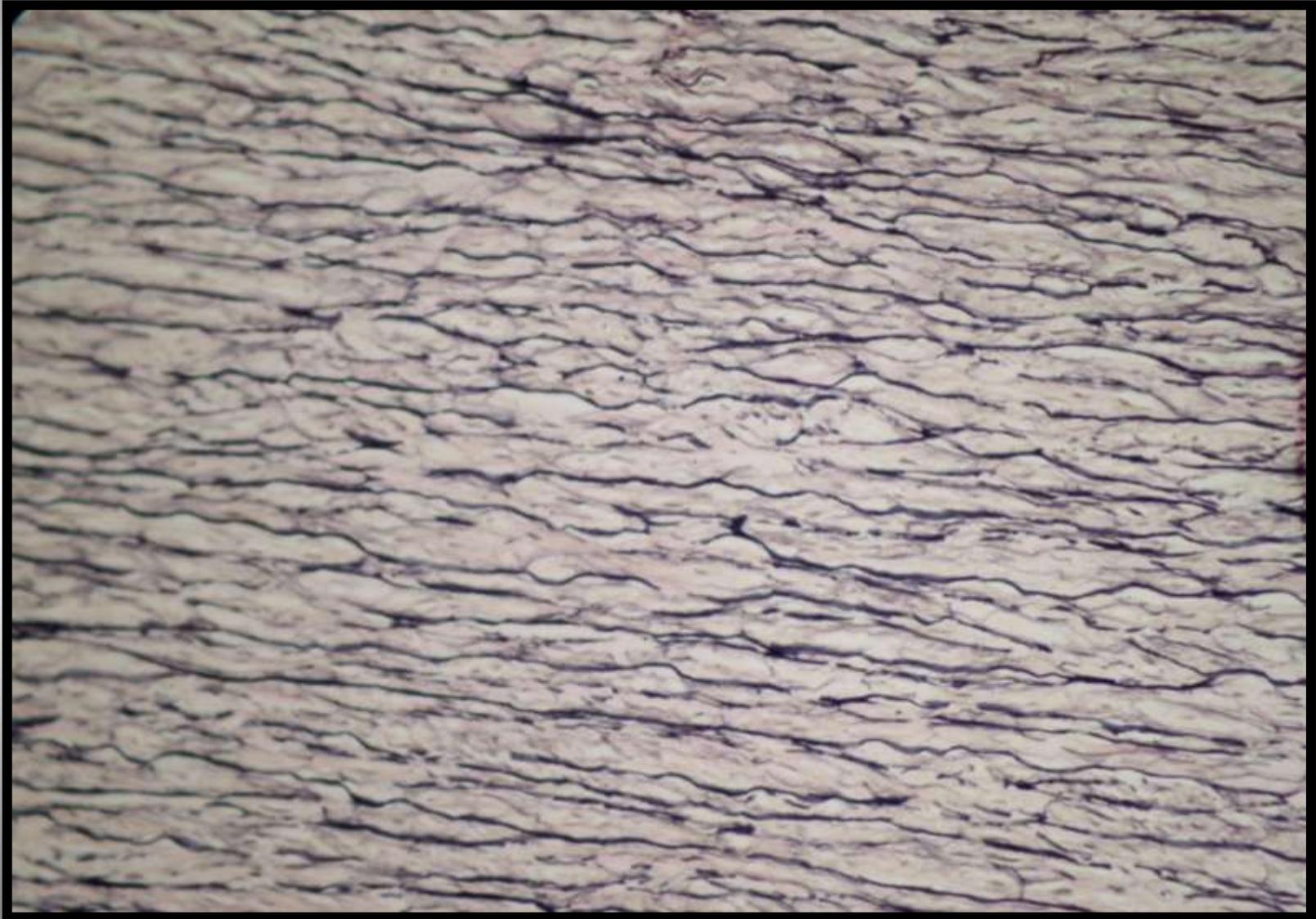

Tunica Media

Elastic lamina=black

Connective tissue=pink



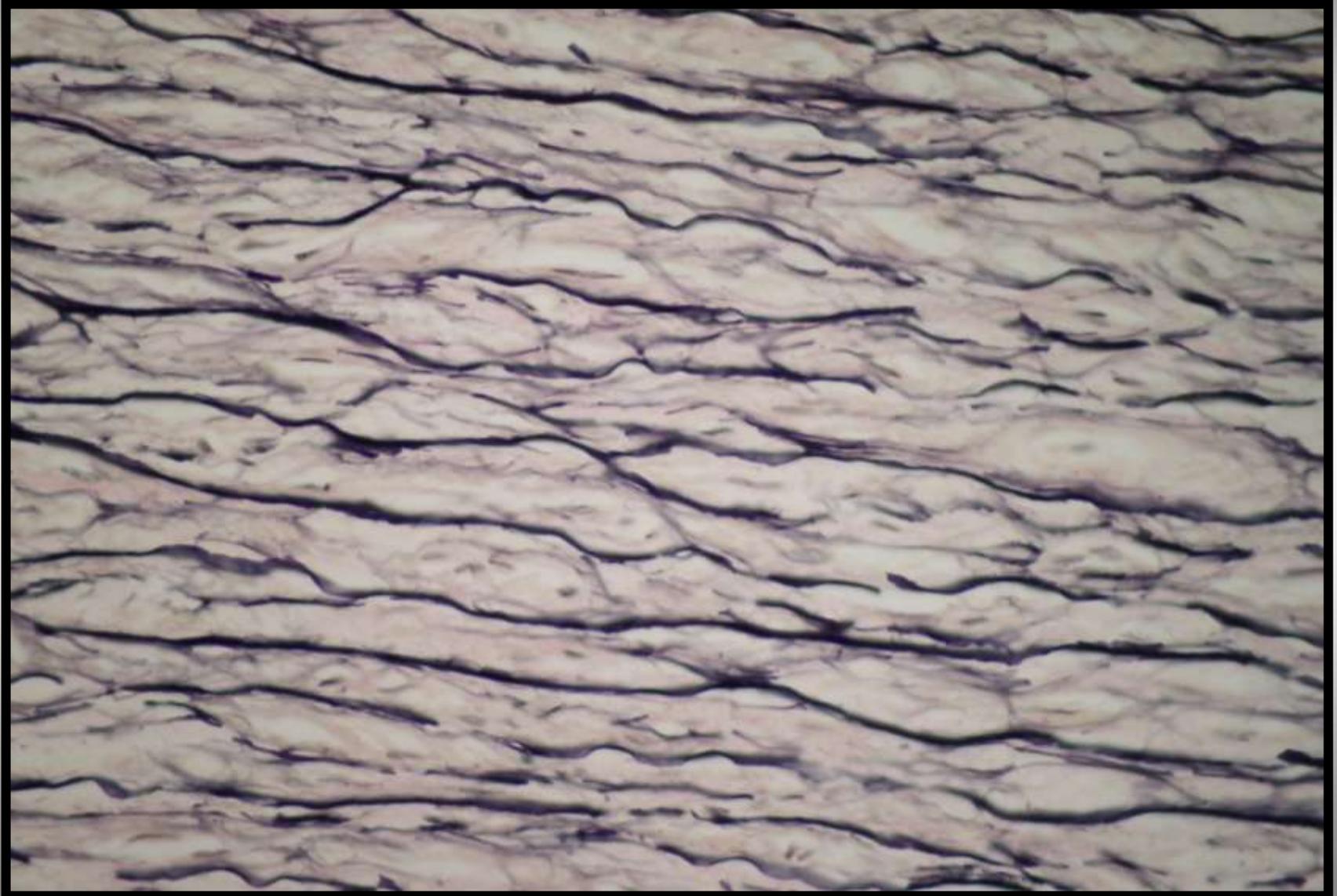

Medium sized (Vein and Artery)



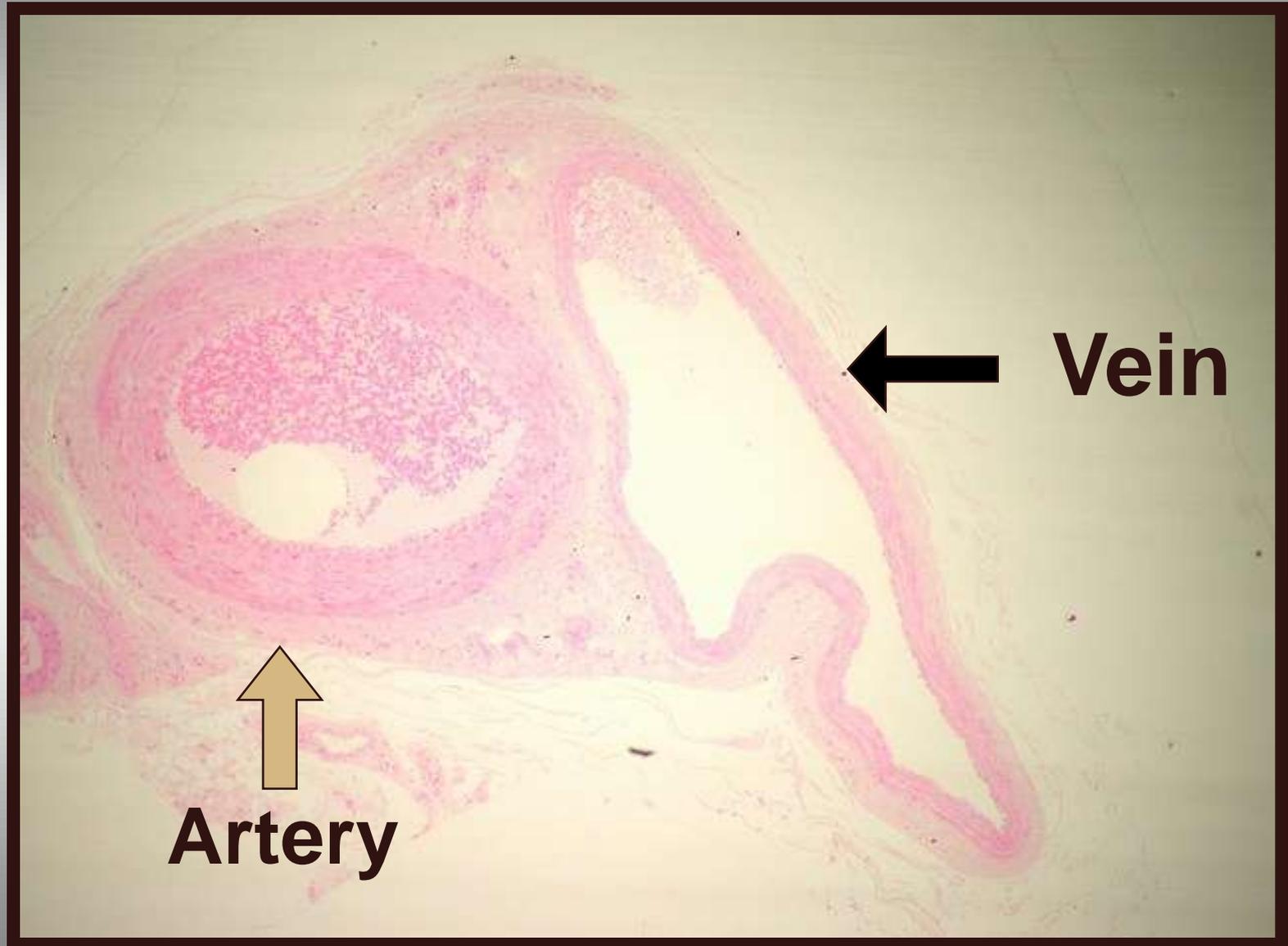

Medium sized



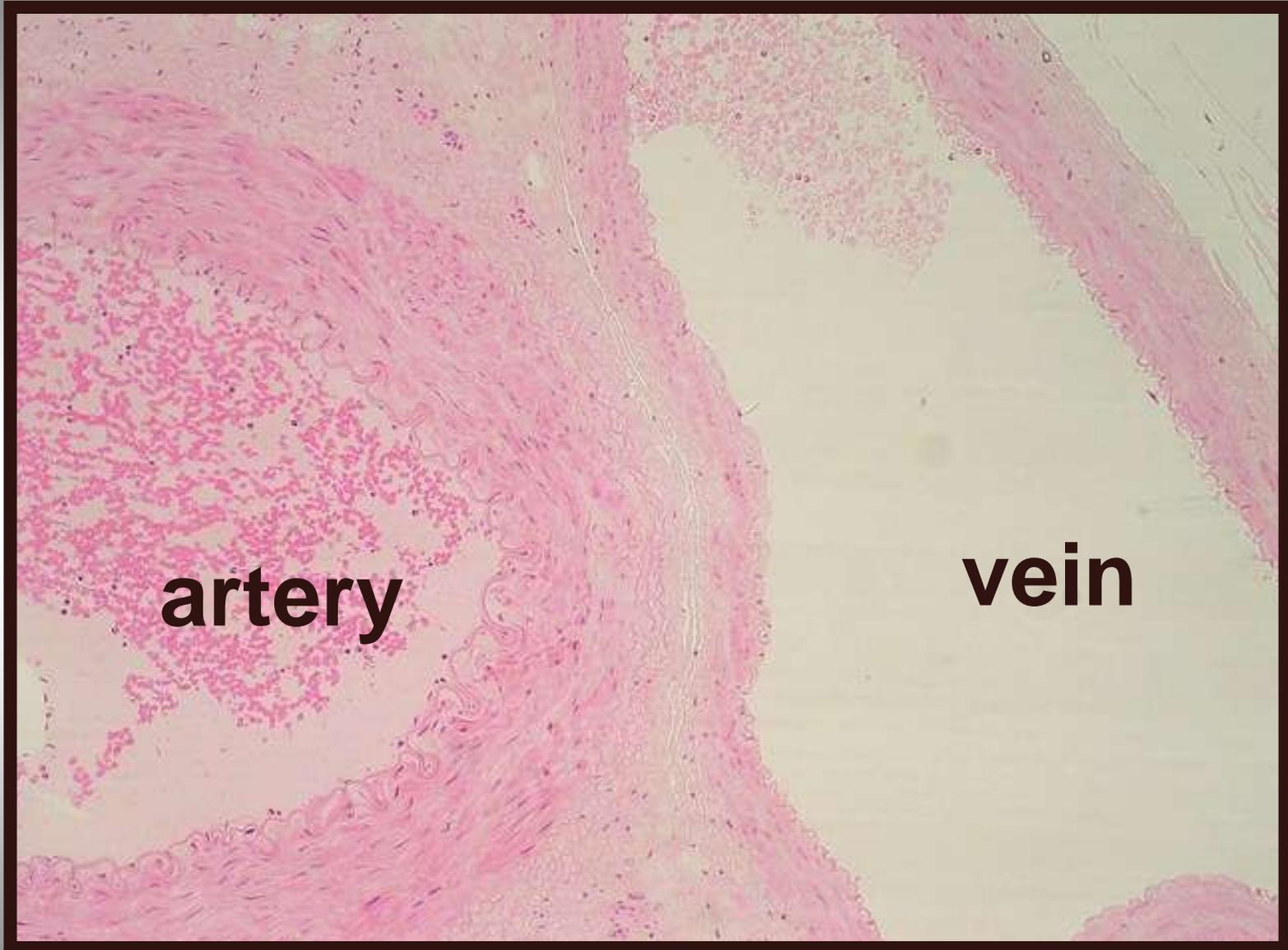

artery

vein

Muscular artery (medium sized)

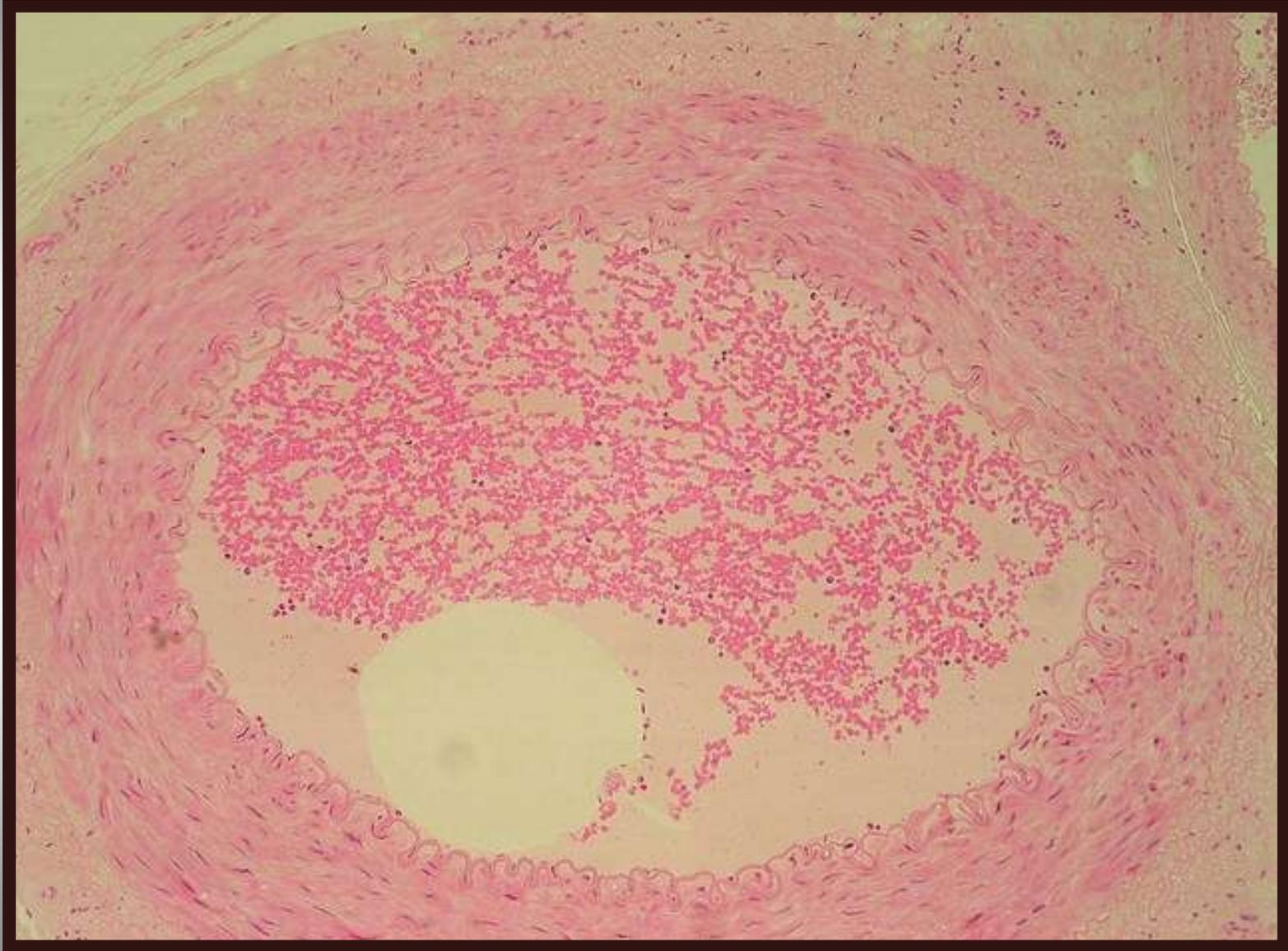

Muscular artery

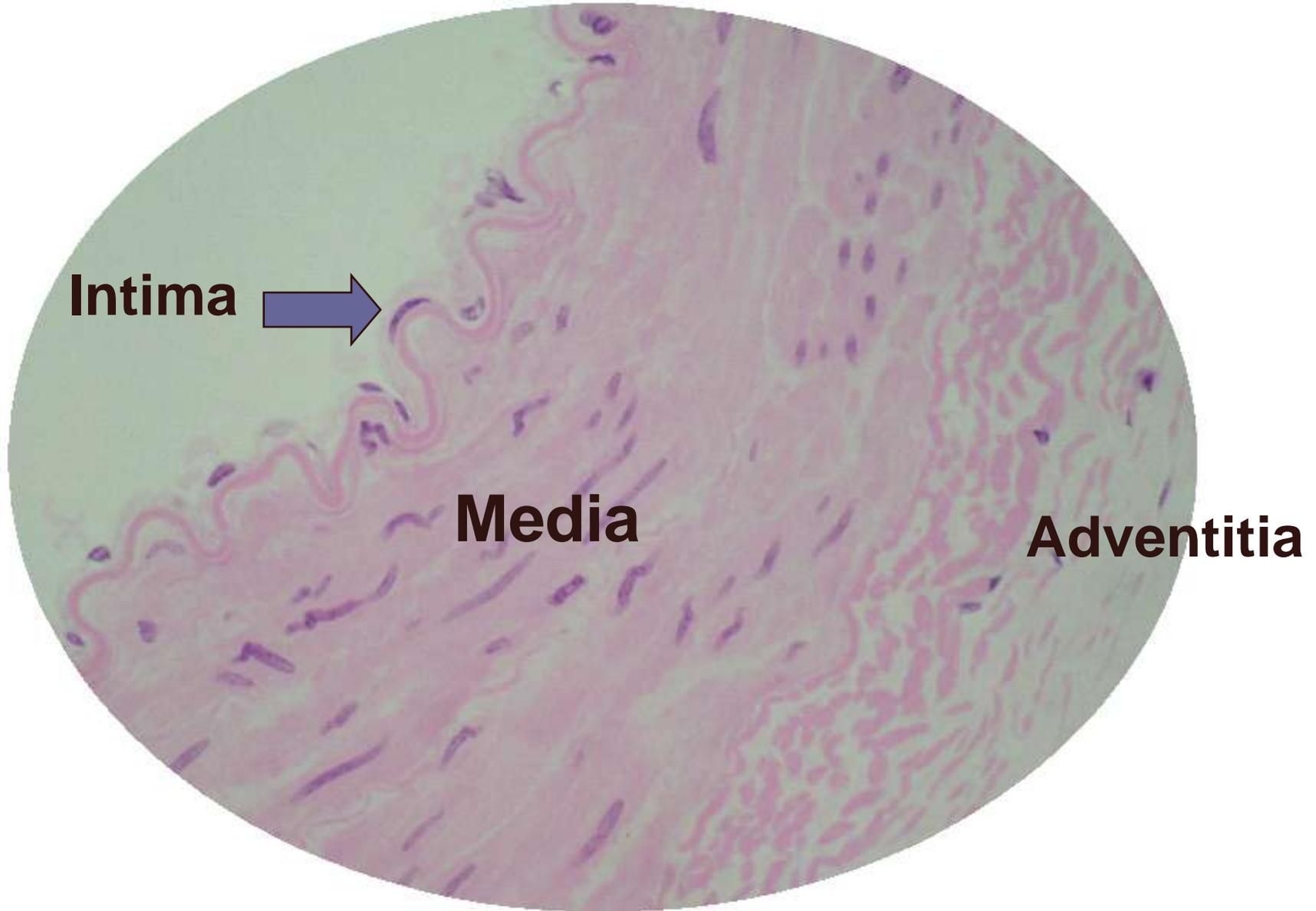

Muscular artery





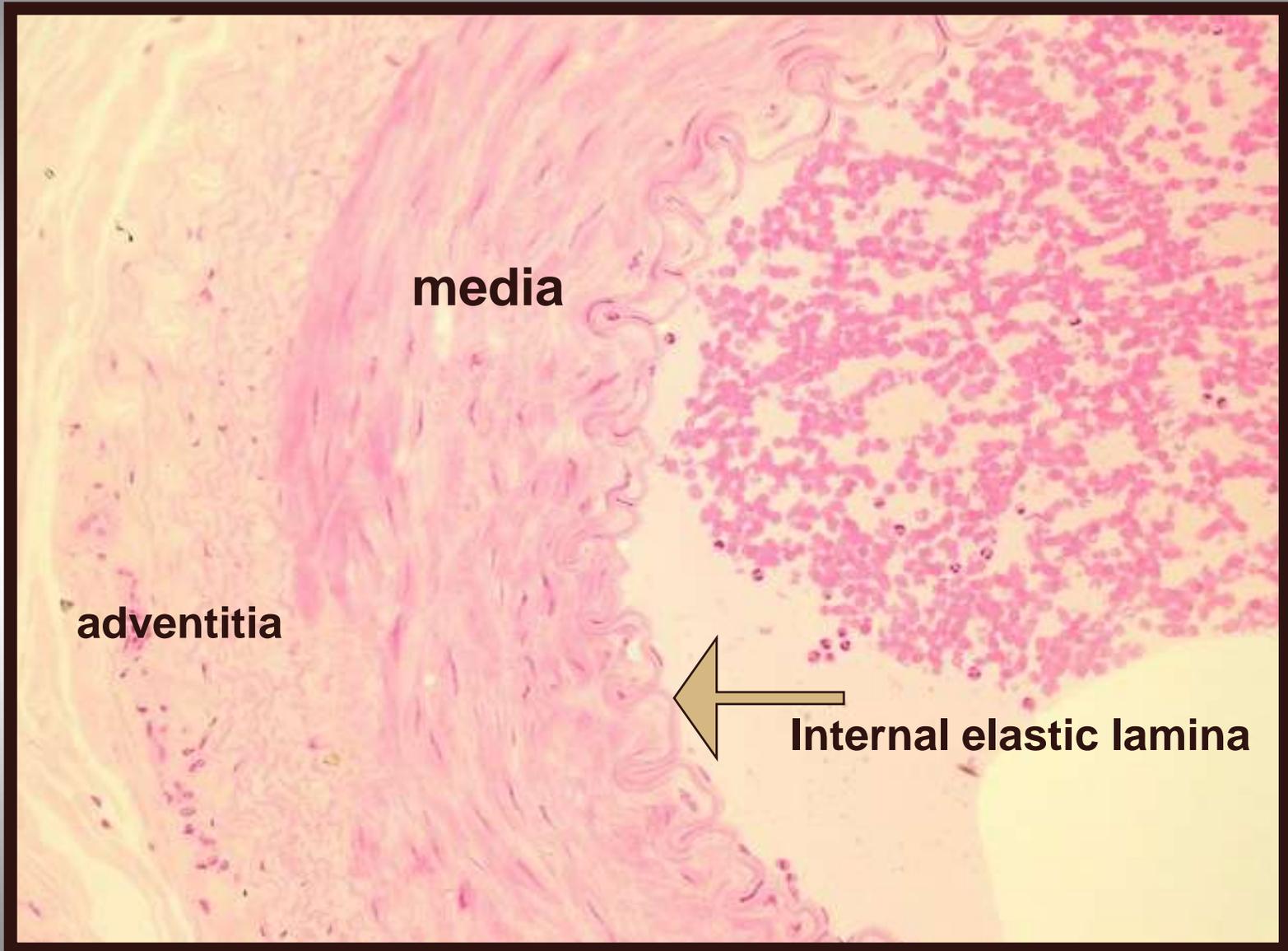

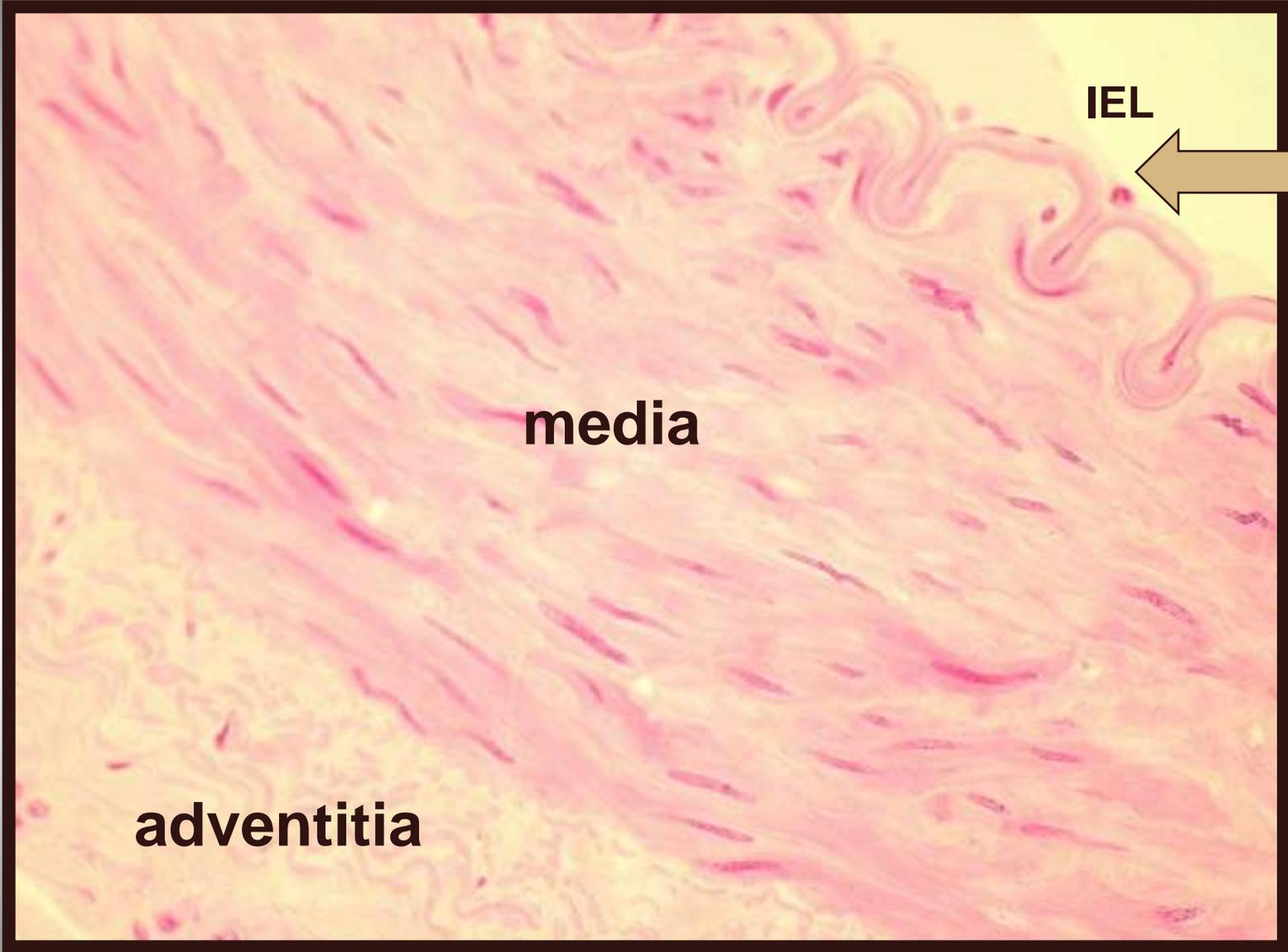

IEL



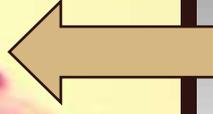

media

adventitia

Muscular artery



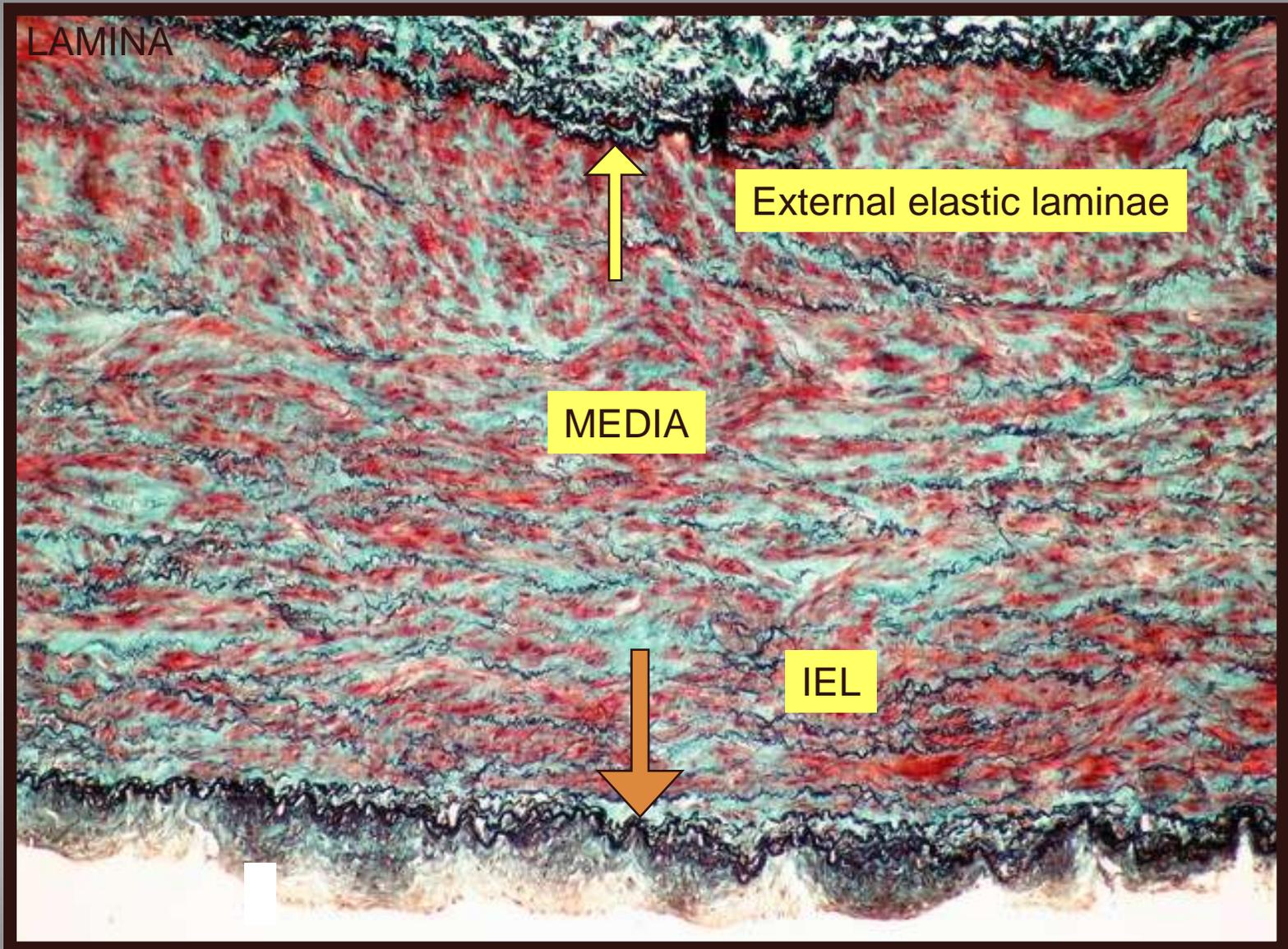

Medium sized



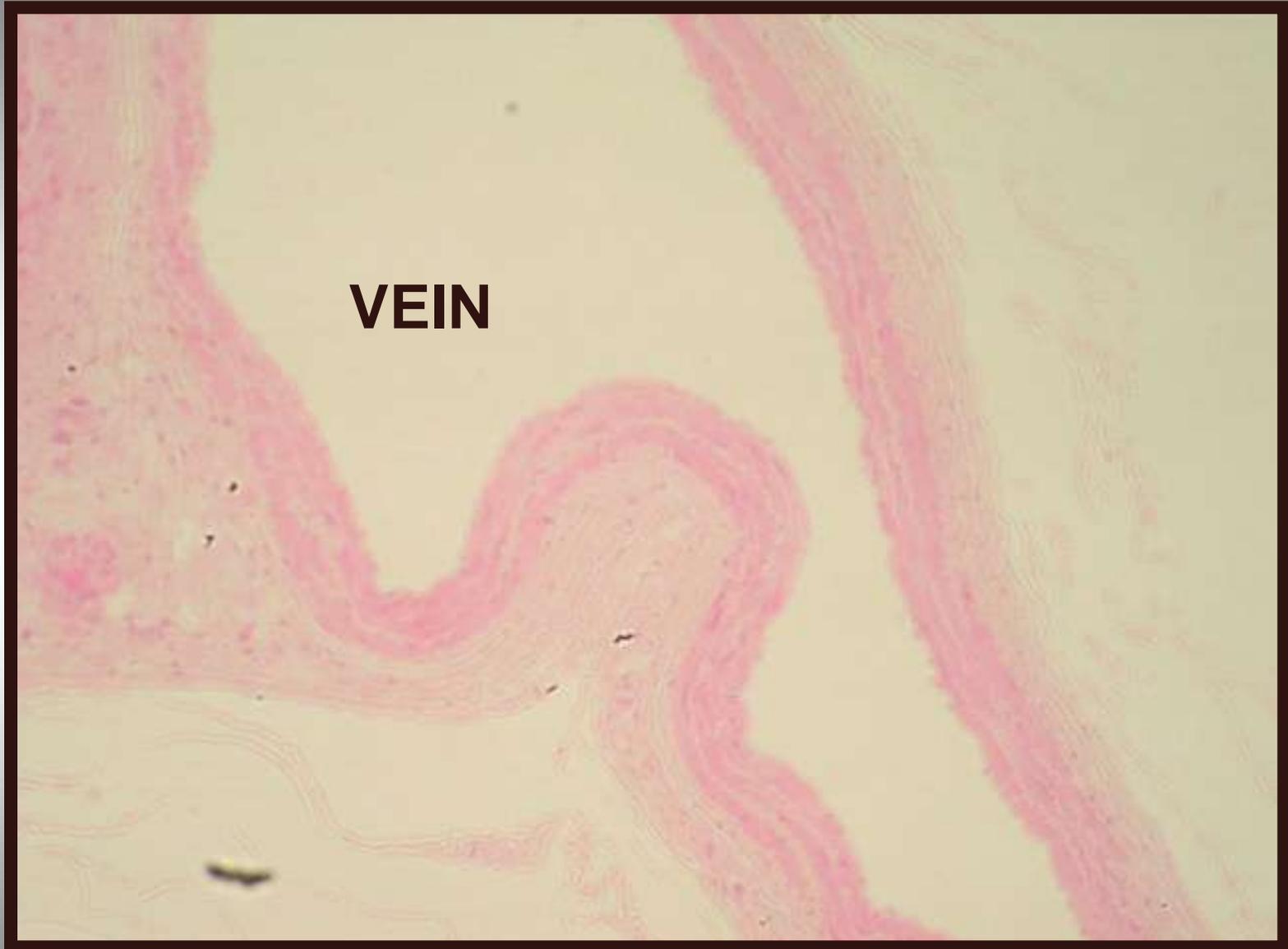

Medium sized vein



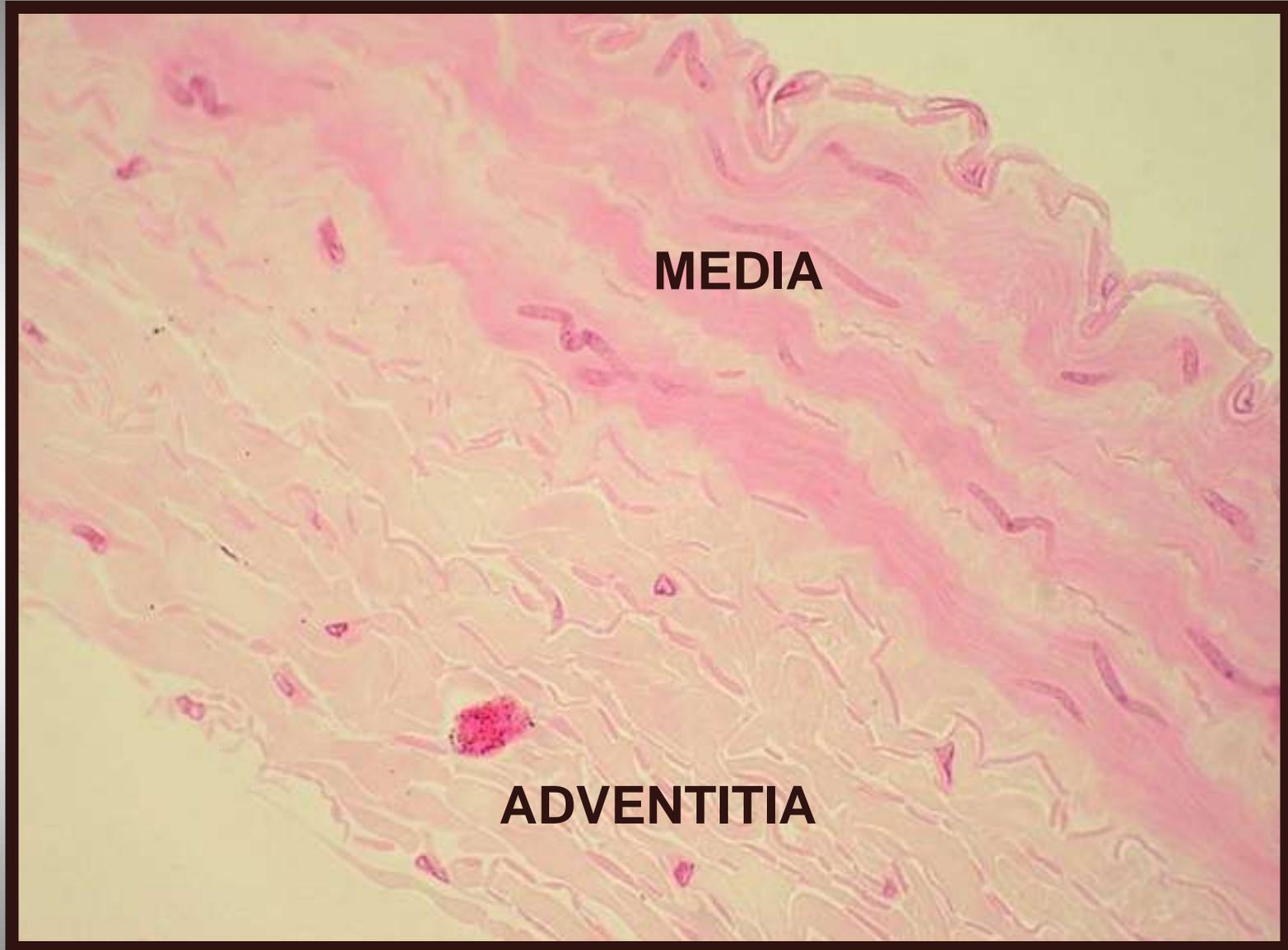

Large sized (arteriole & venule)

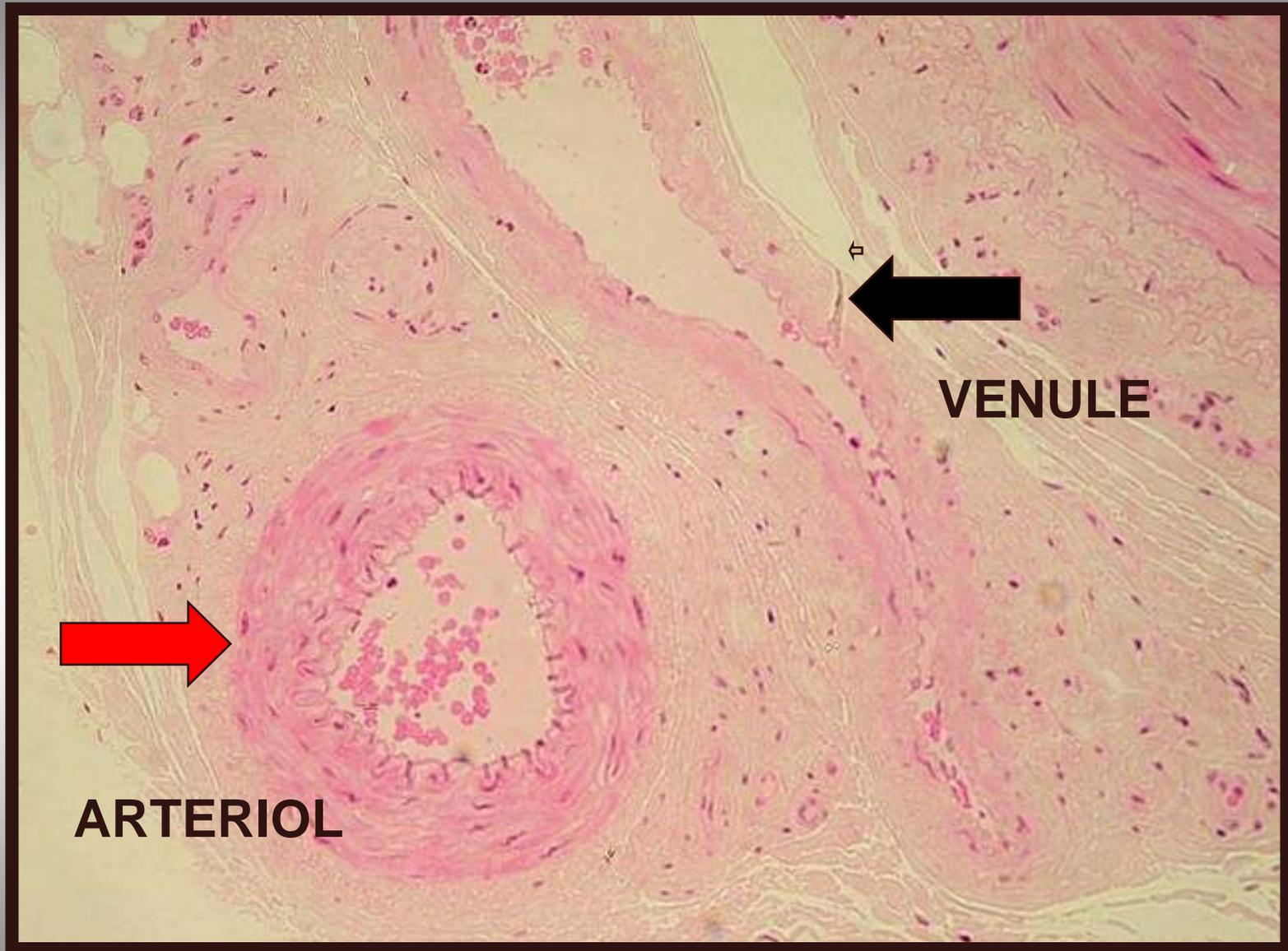

Large Arteriole

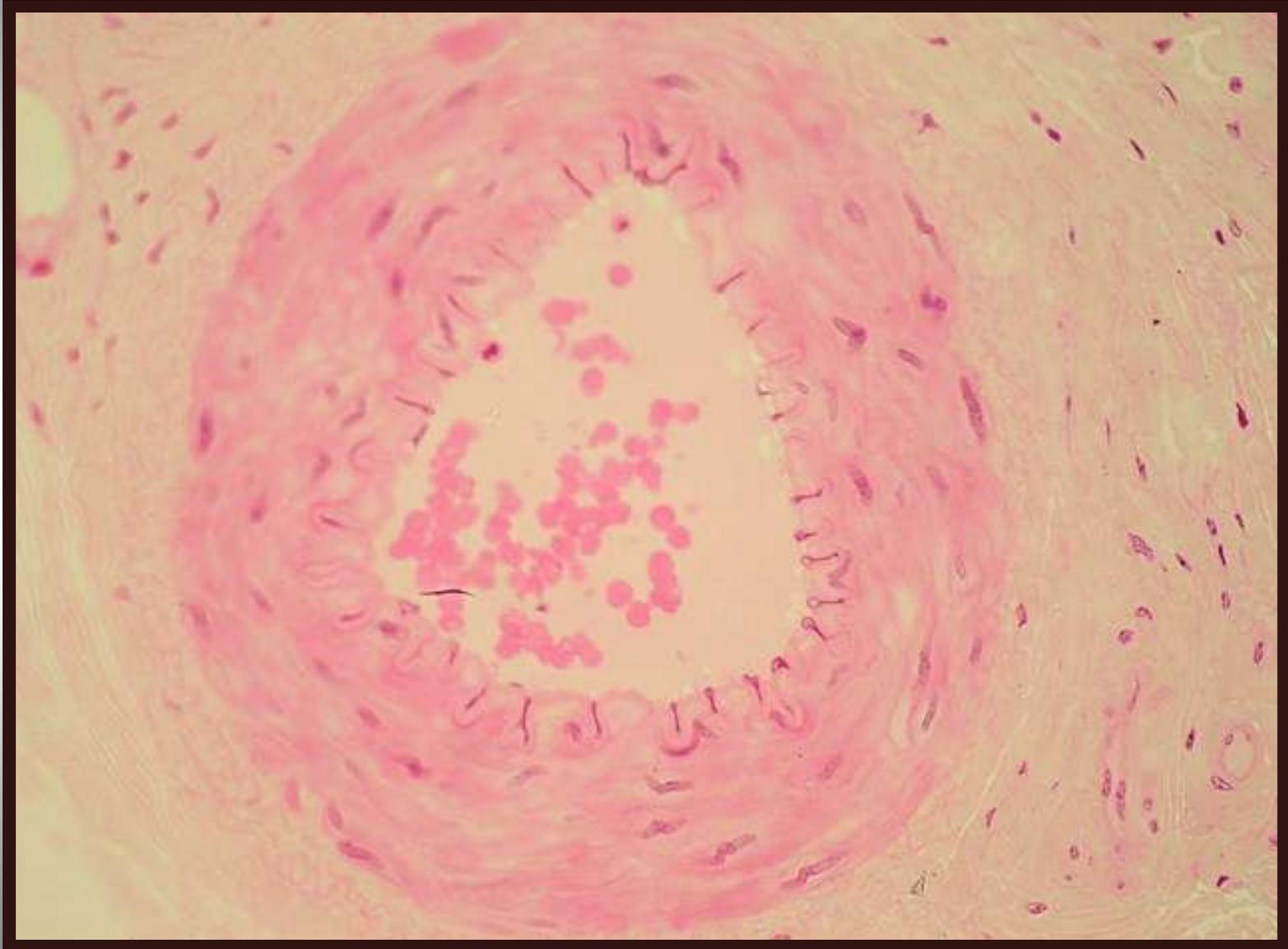

Superficial Vein (Saphenous)

(Masson's trichrome stain)



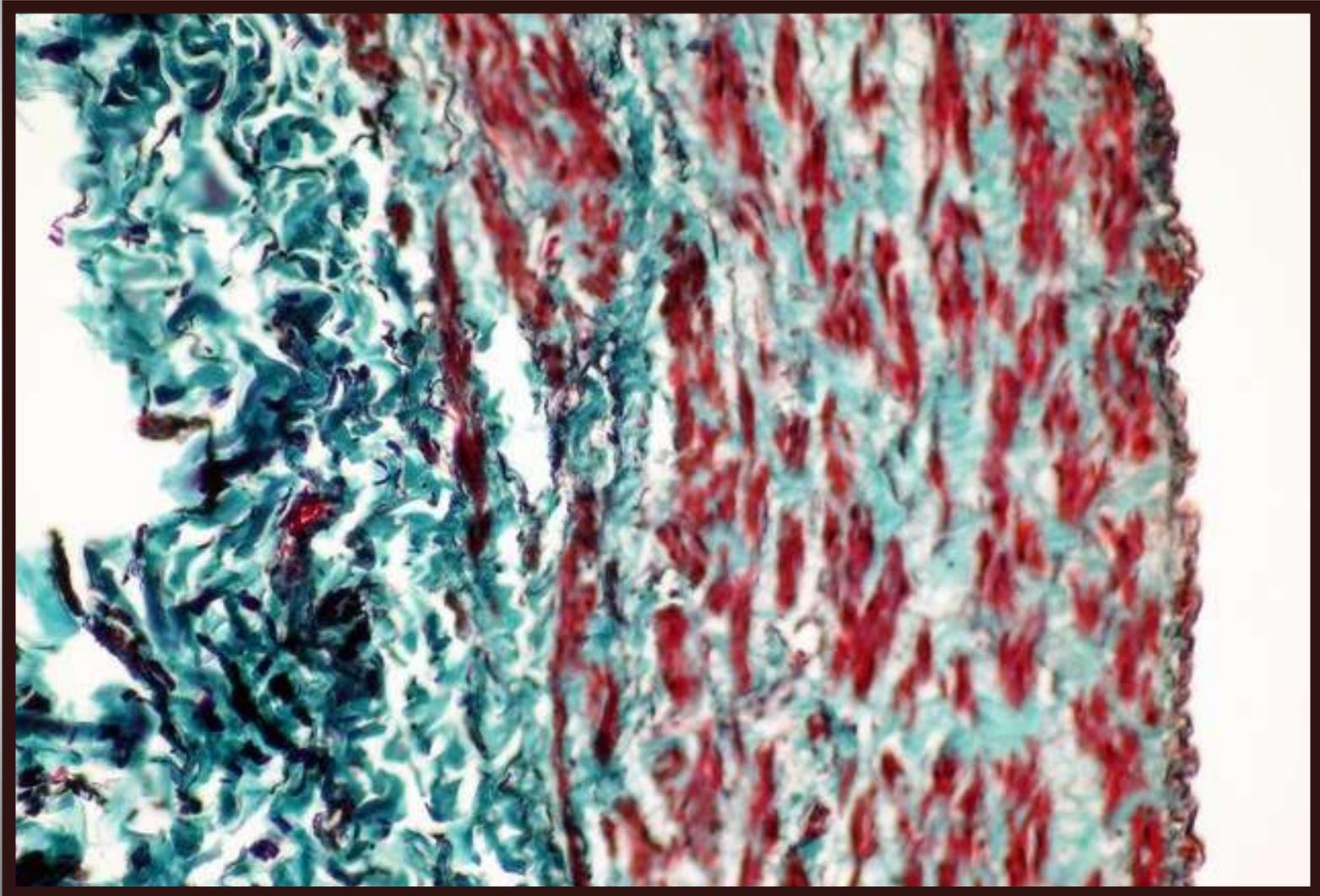

Superficial Vein (Saphenous)

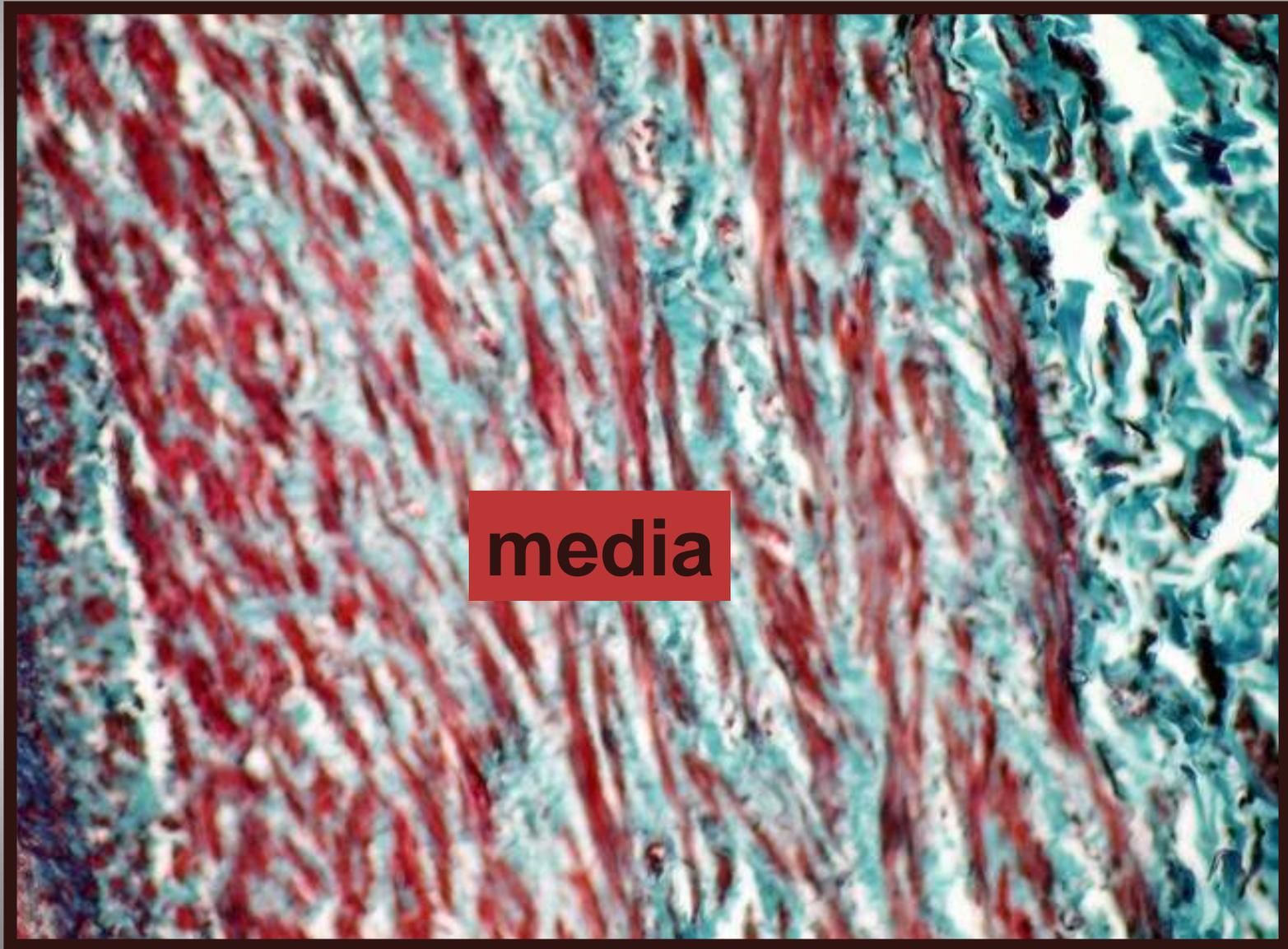

Superficial Vein (Saphenous)

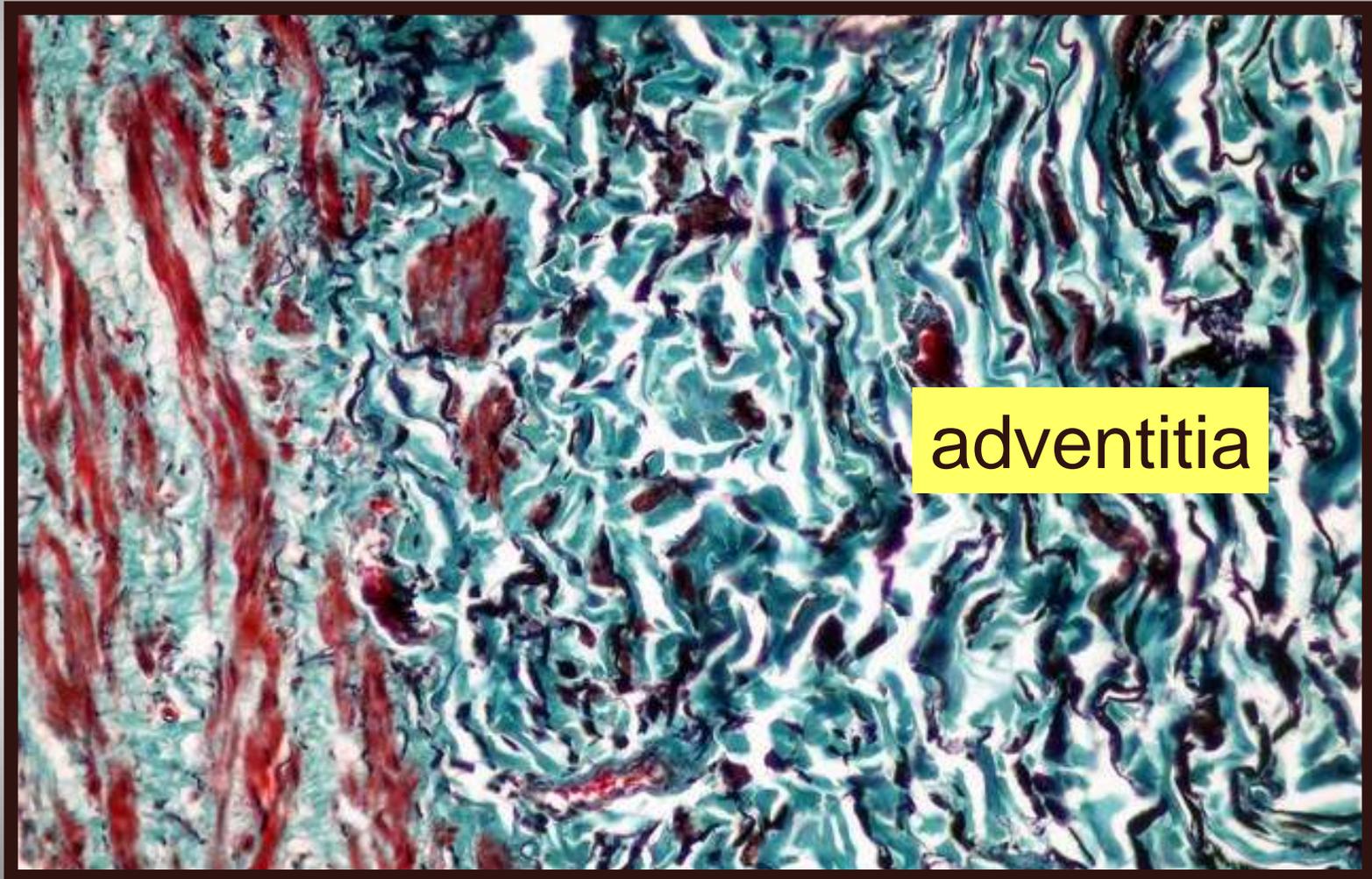

Microvasculature Vessels

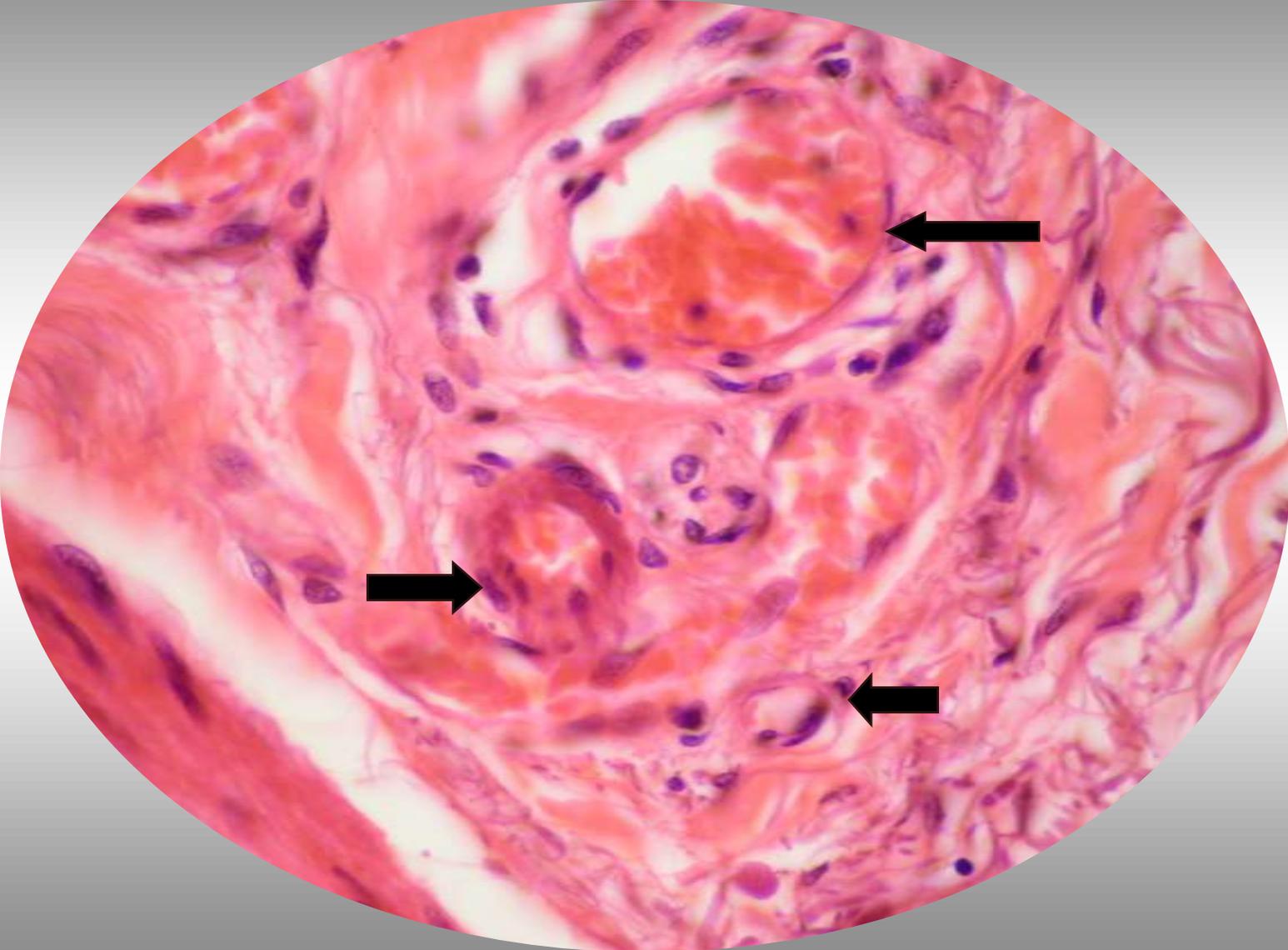

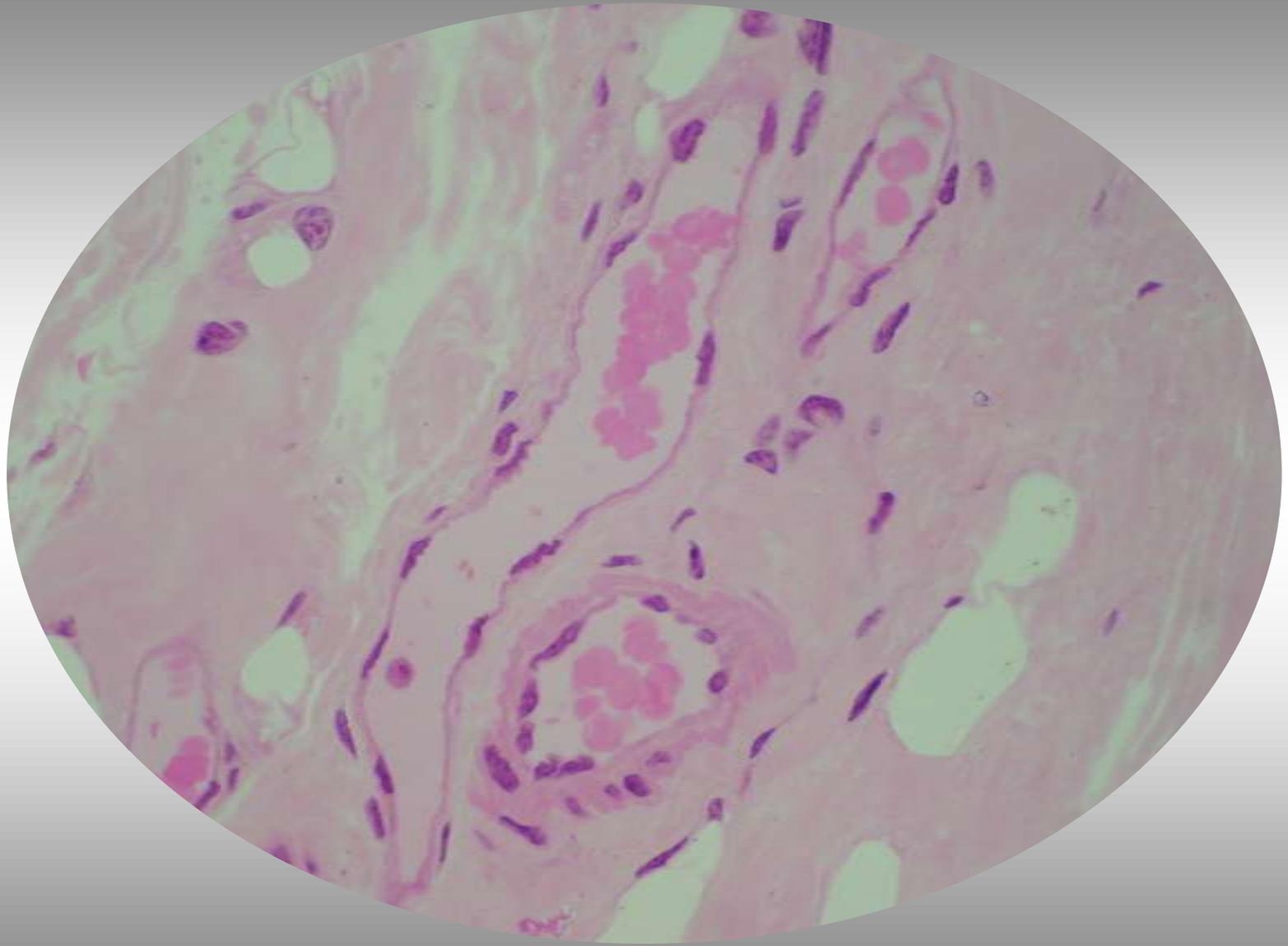

HEART







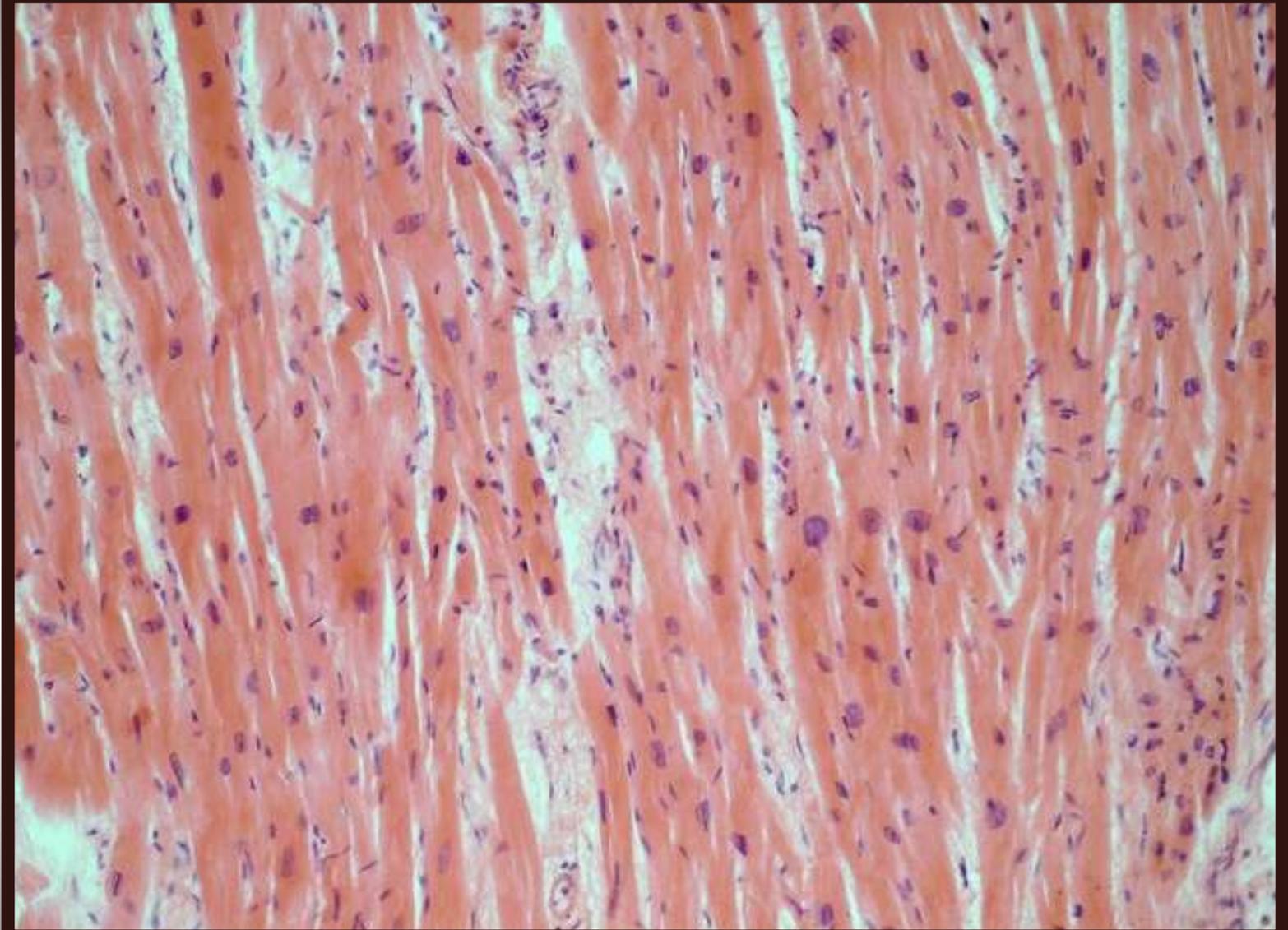

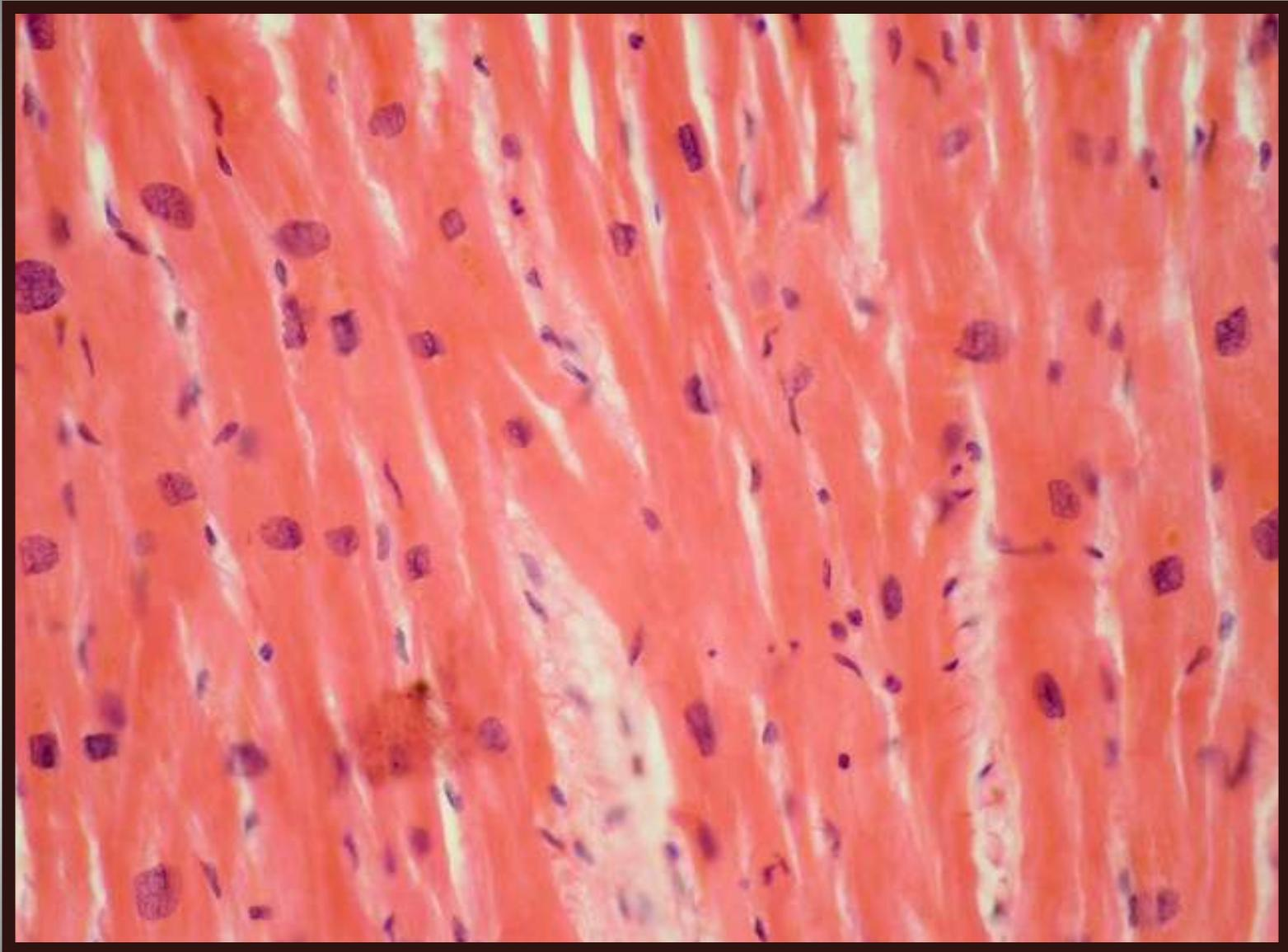

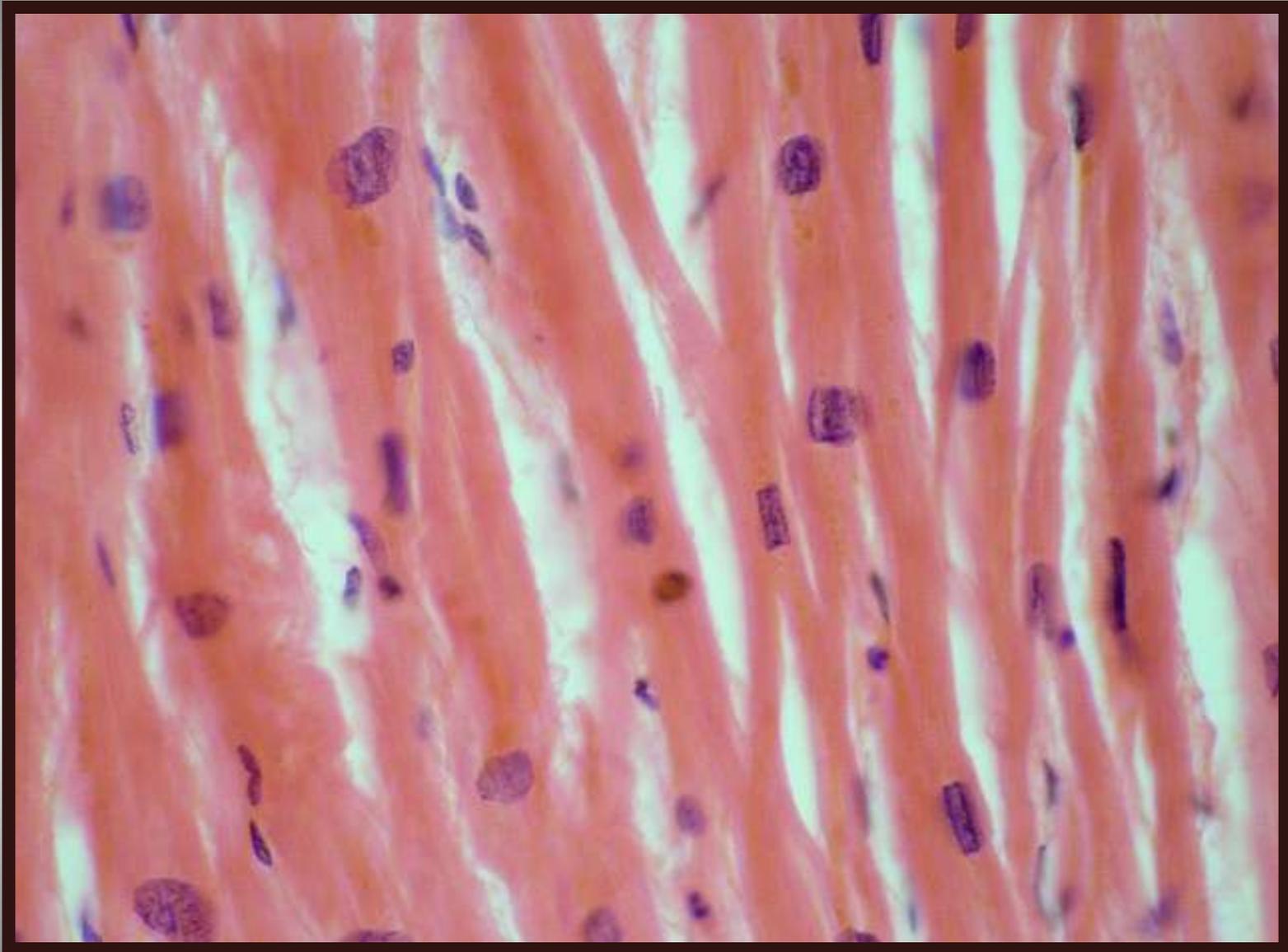

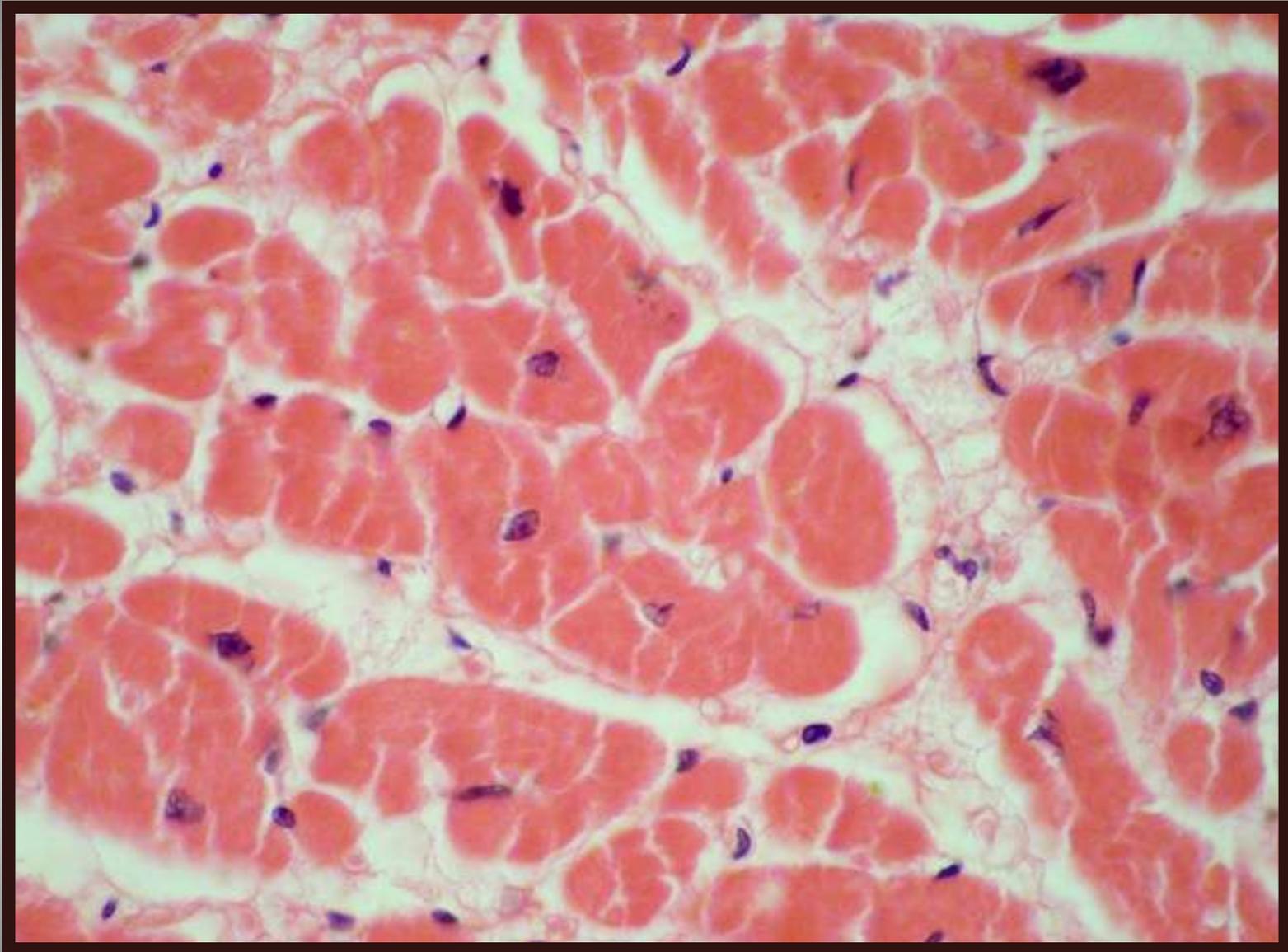

Intercalated disk

(special stain)

Intercalated disk



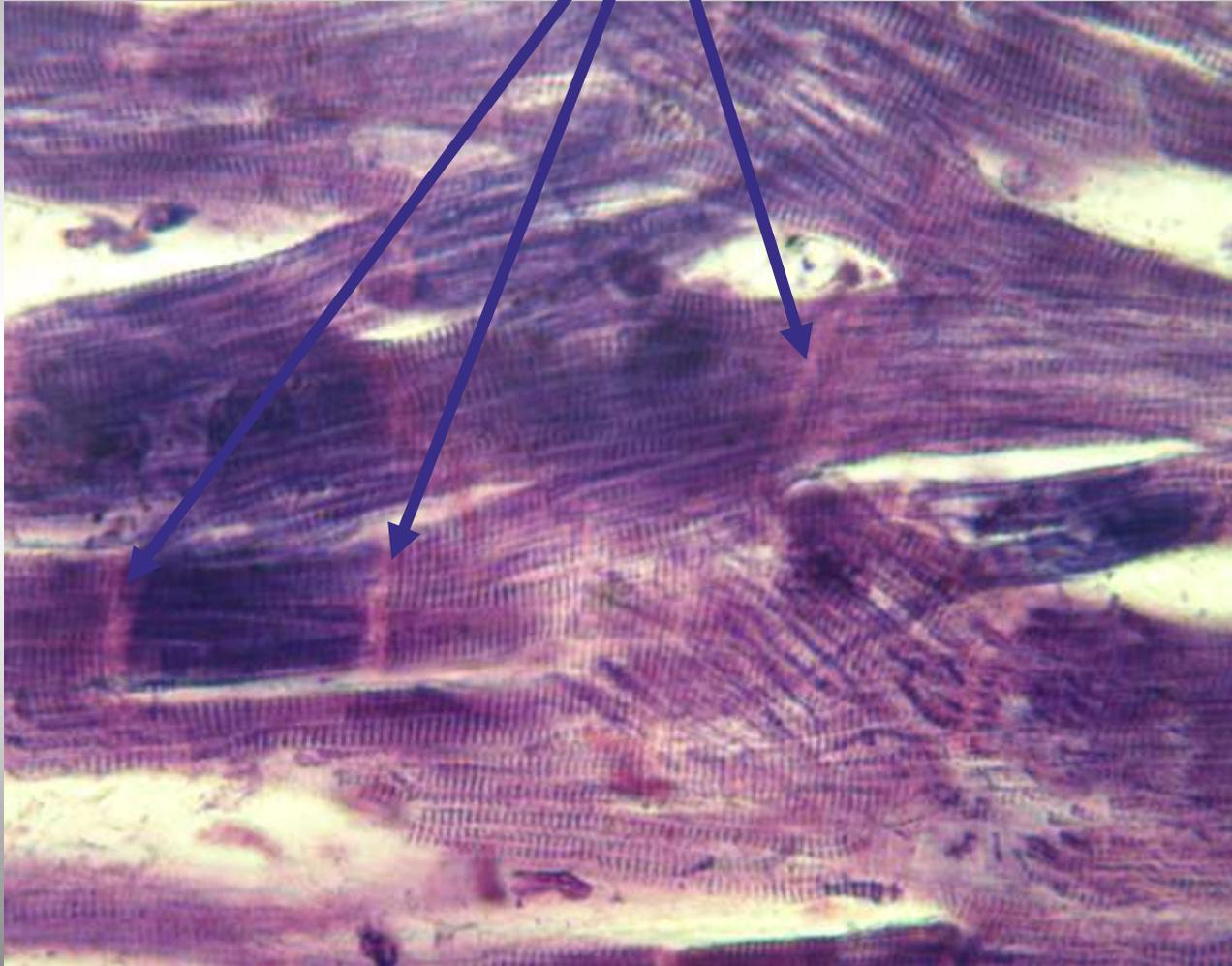

Intercalated disc

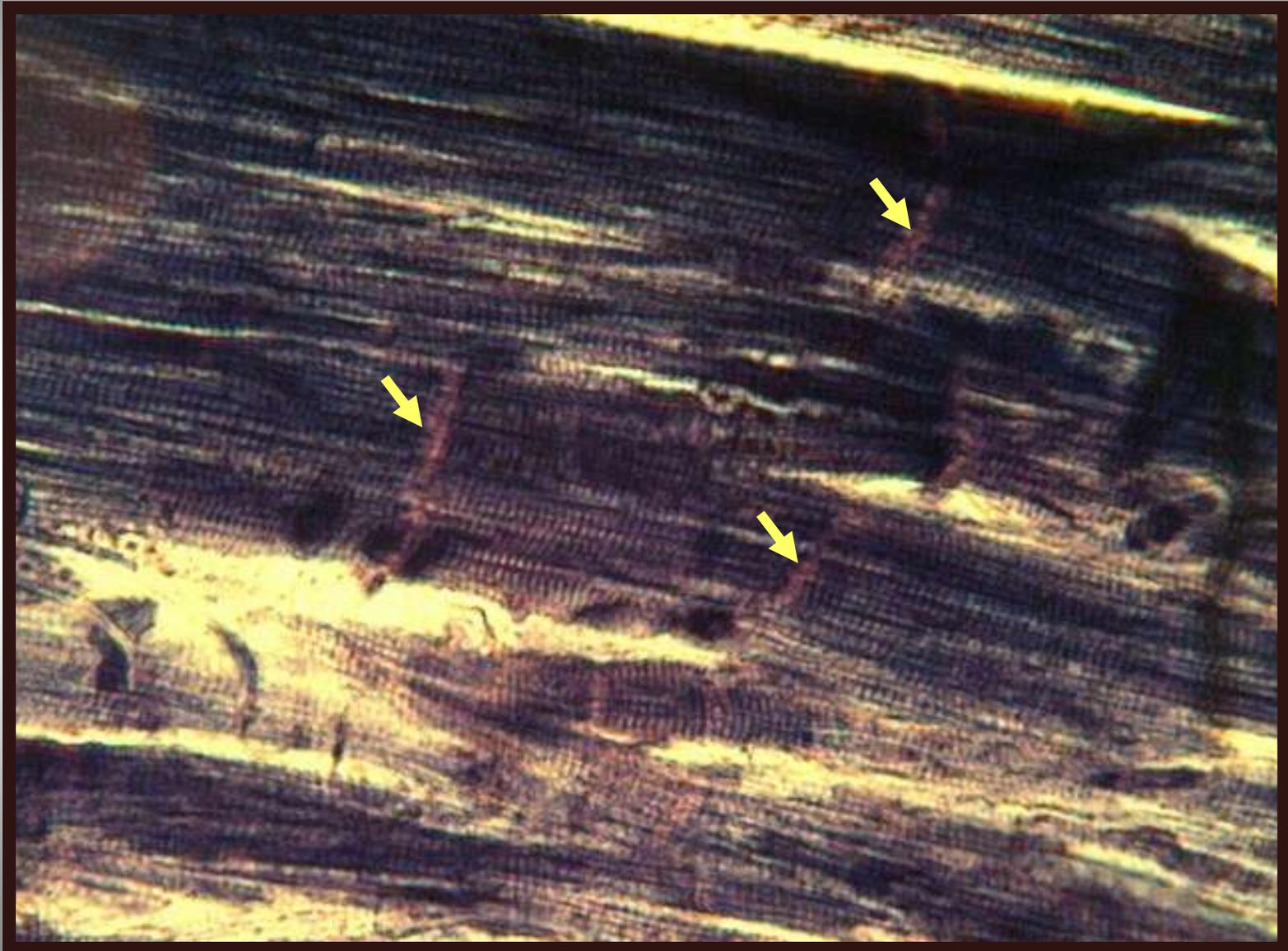

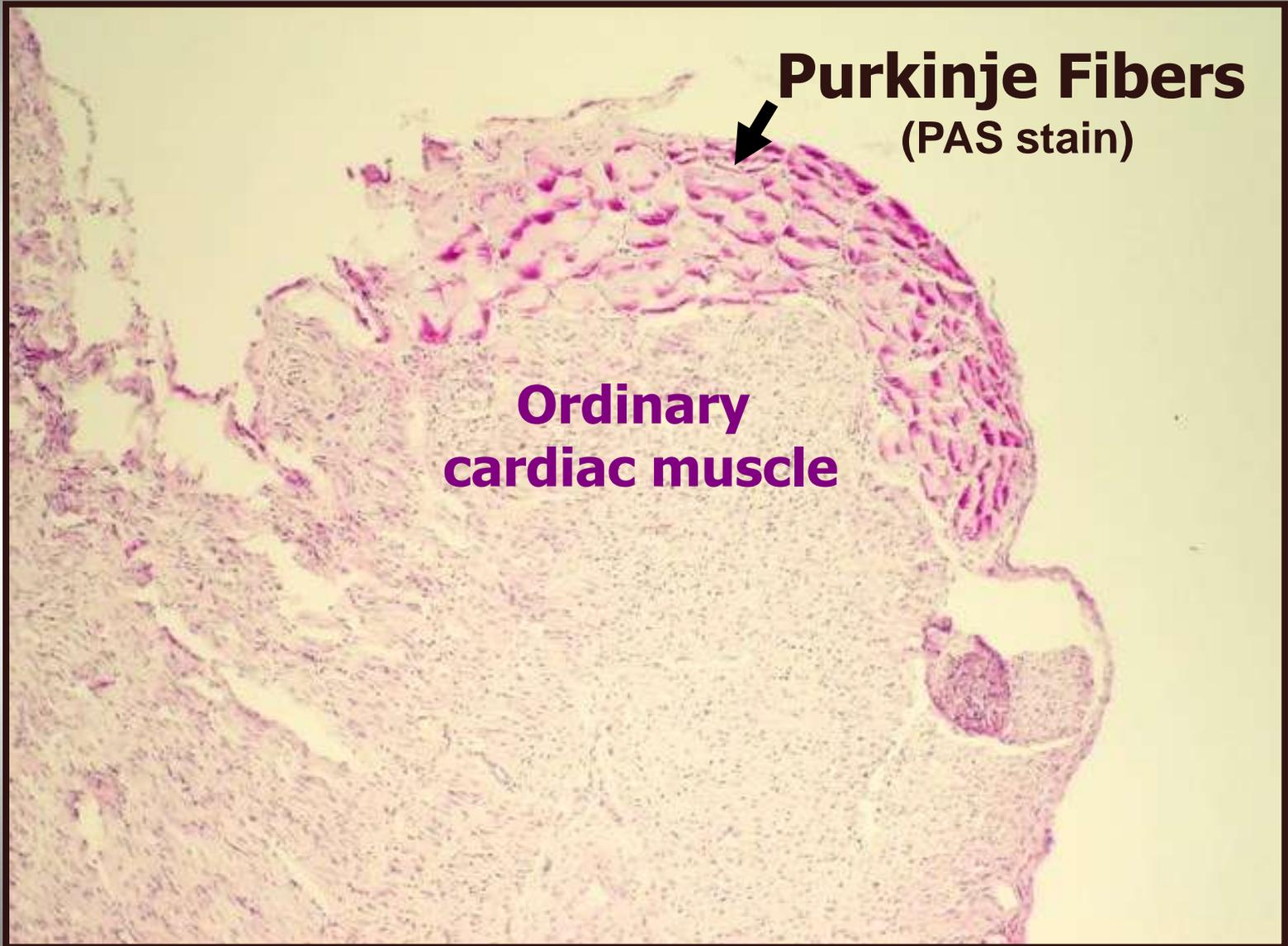

Purkinje Fibers
(PAS stain)

**Ordinary
cardiac muscle**

Purkinje Fibers



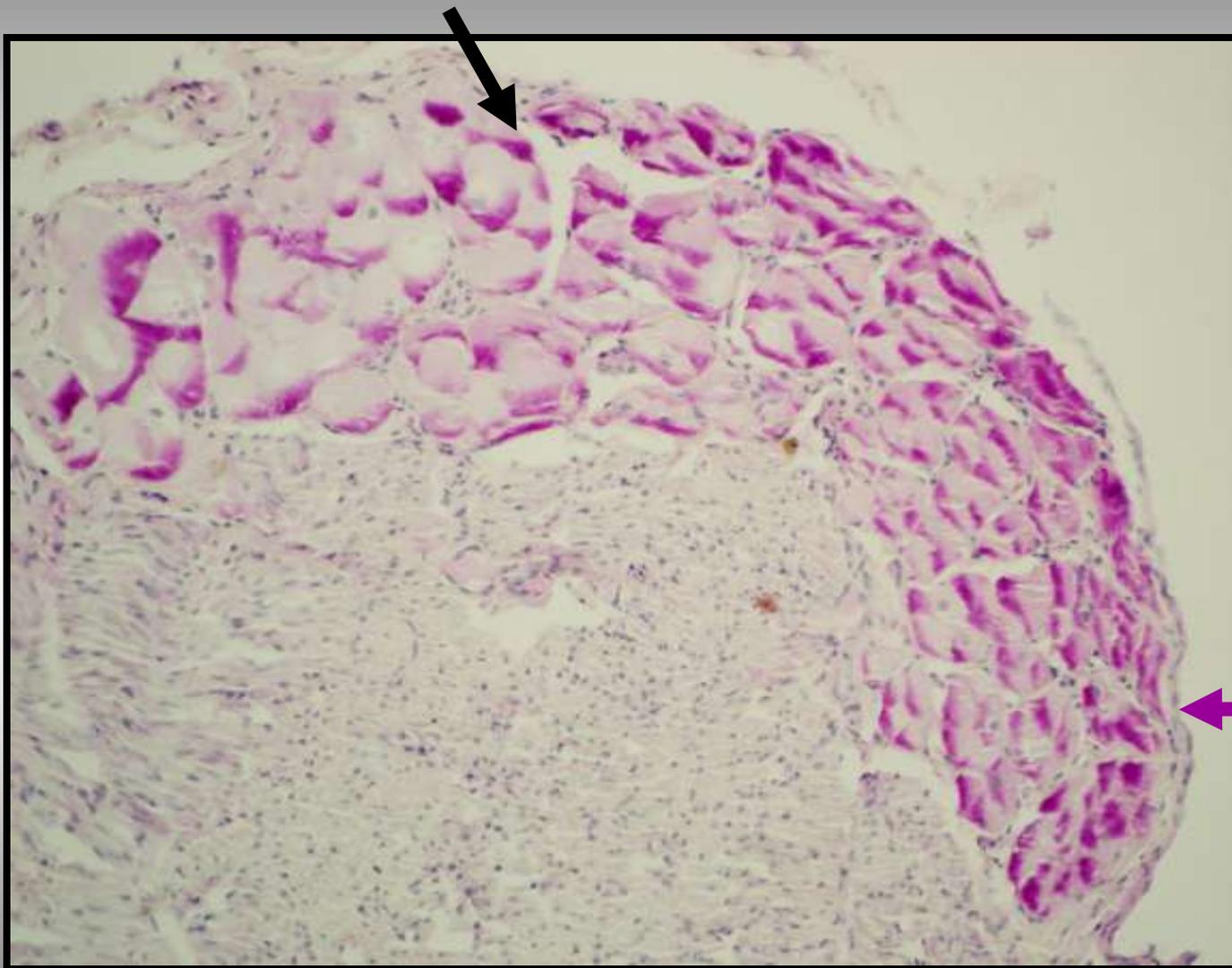

← Endocardium

Purkinje Fibers (PAS stain)



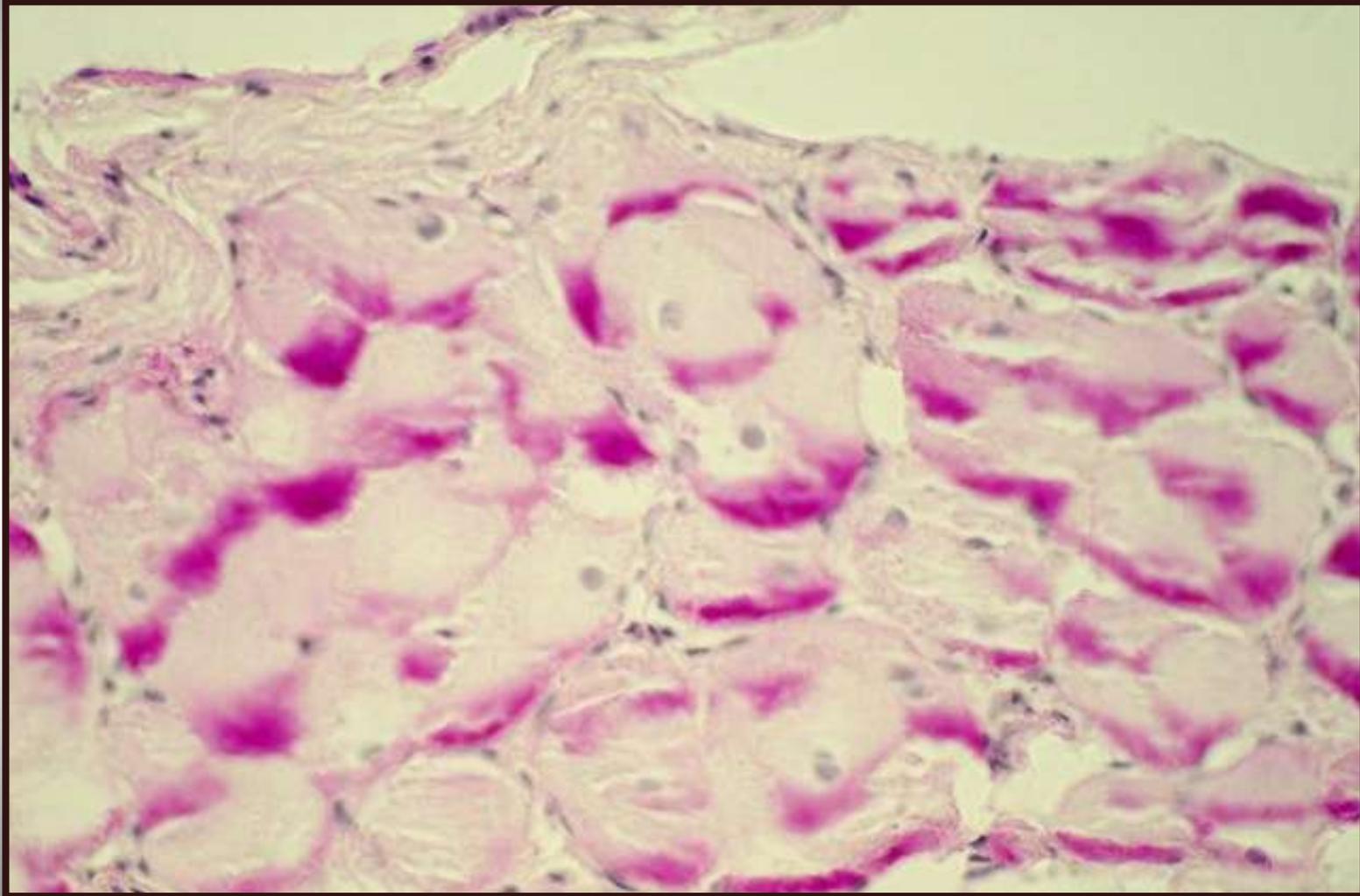

Purkinje Fibers

(PAS stain)

