Hashimoto thyroiditis



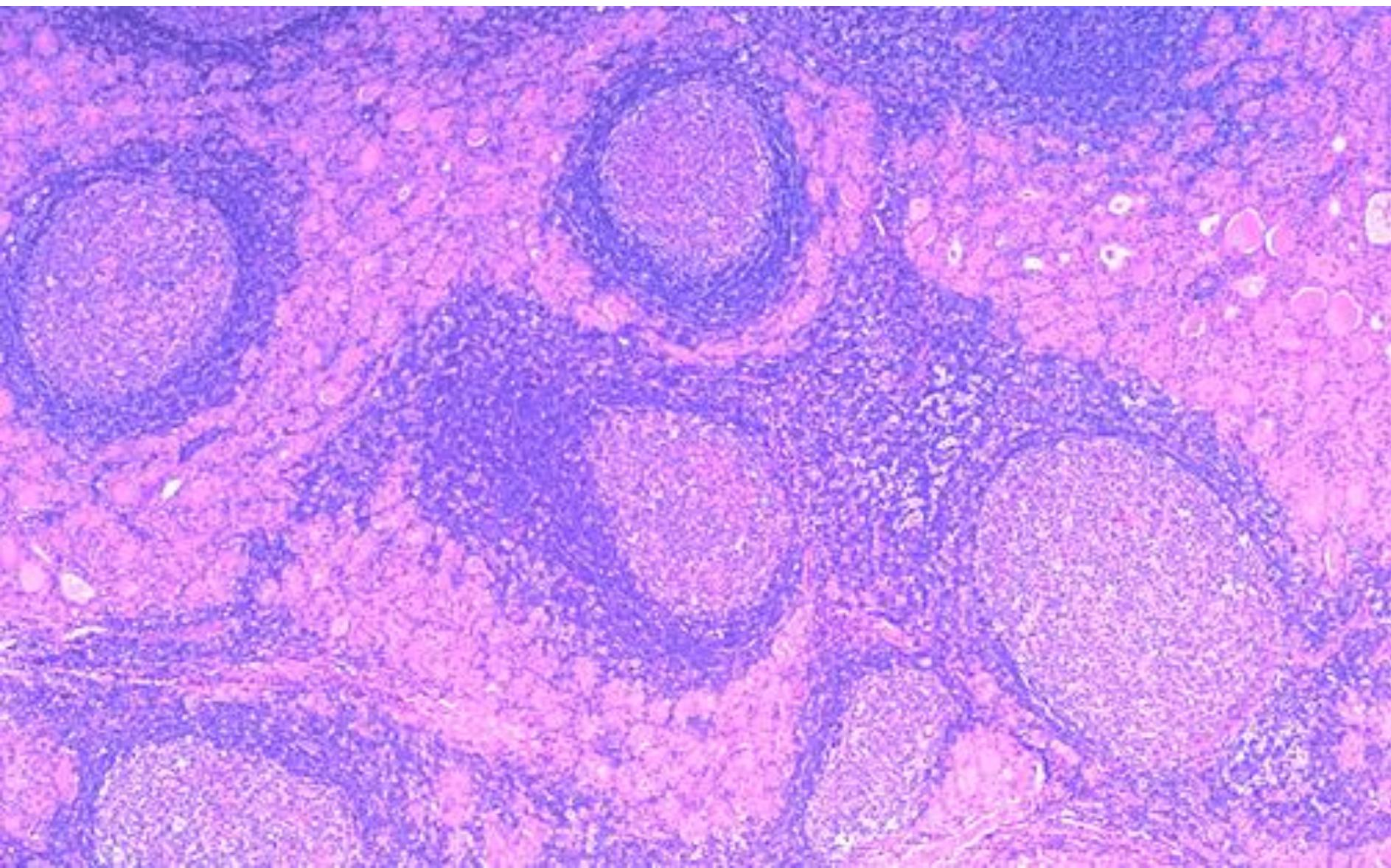

Hashimoto thyroiditis



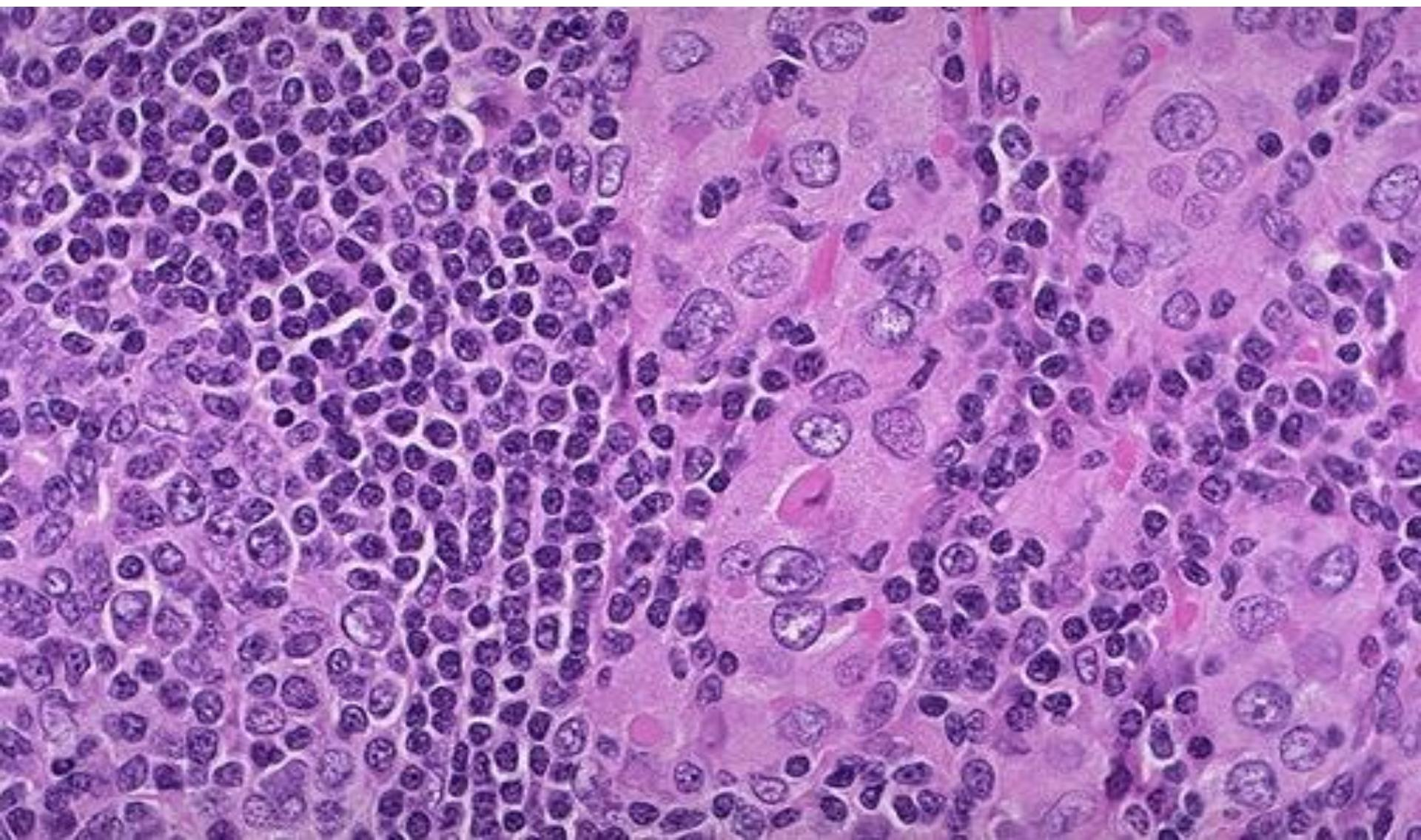

DeQuervain Thyroiditis



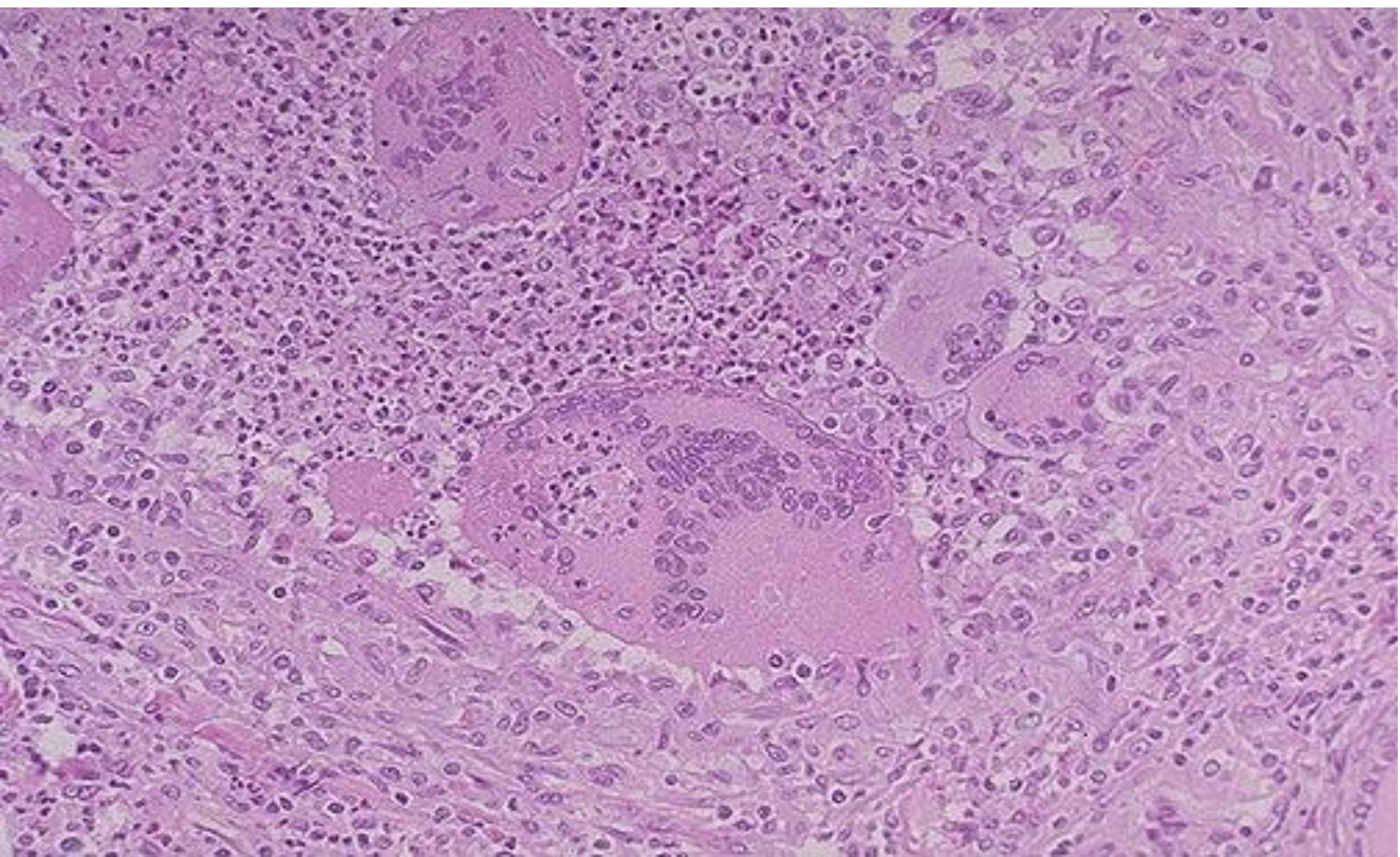

Multinodular goiter



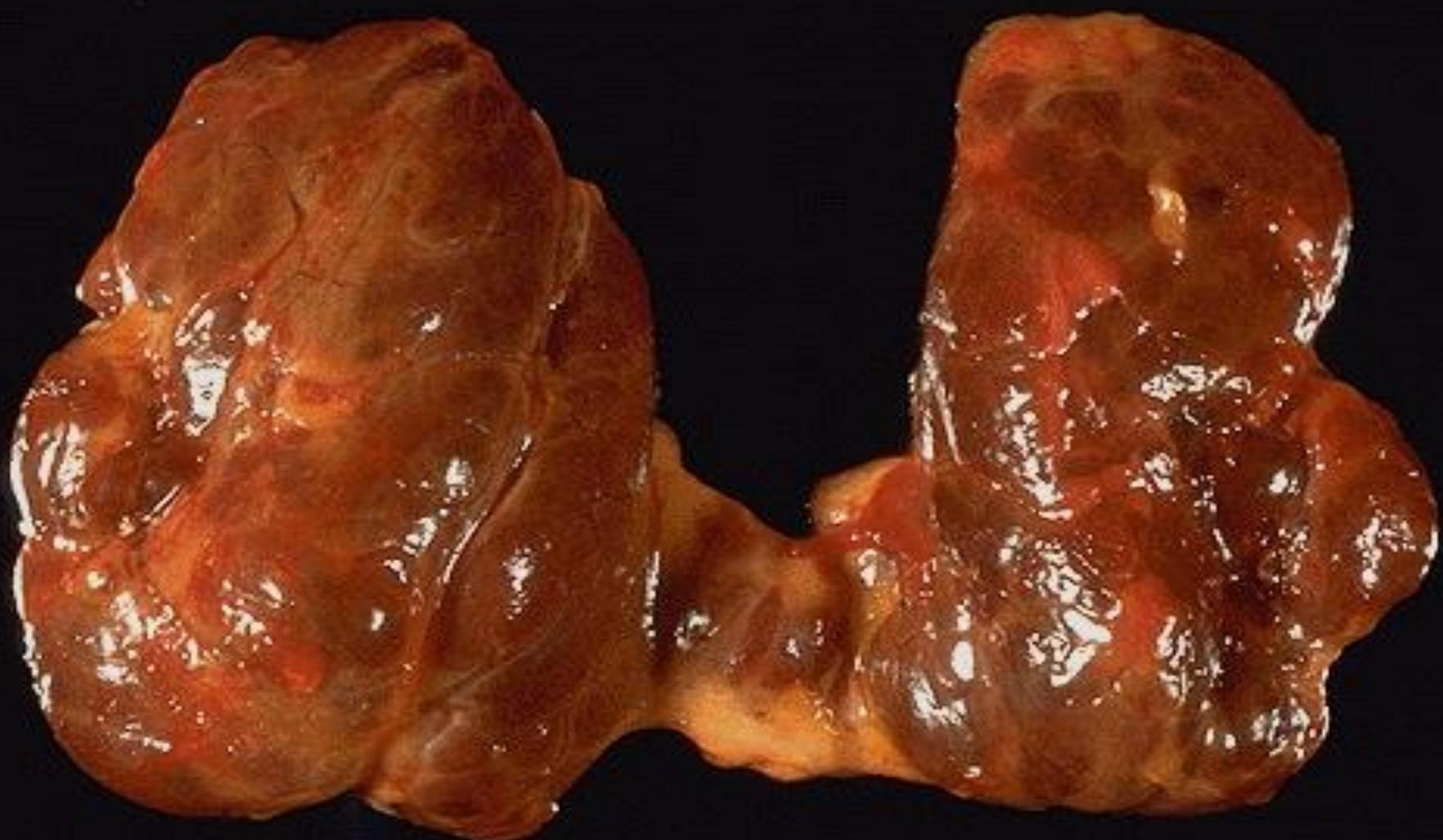

Graves disease



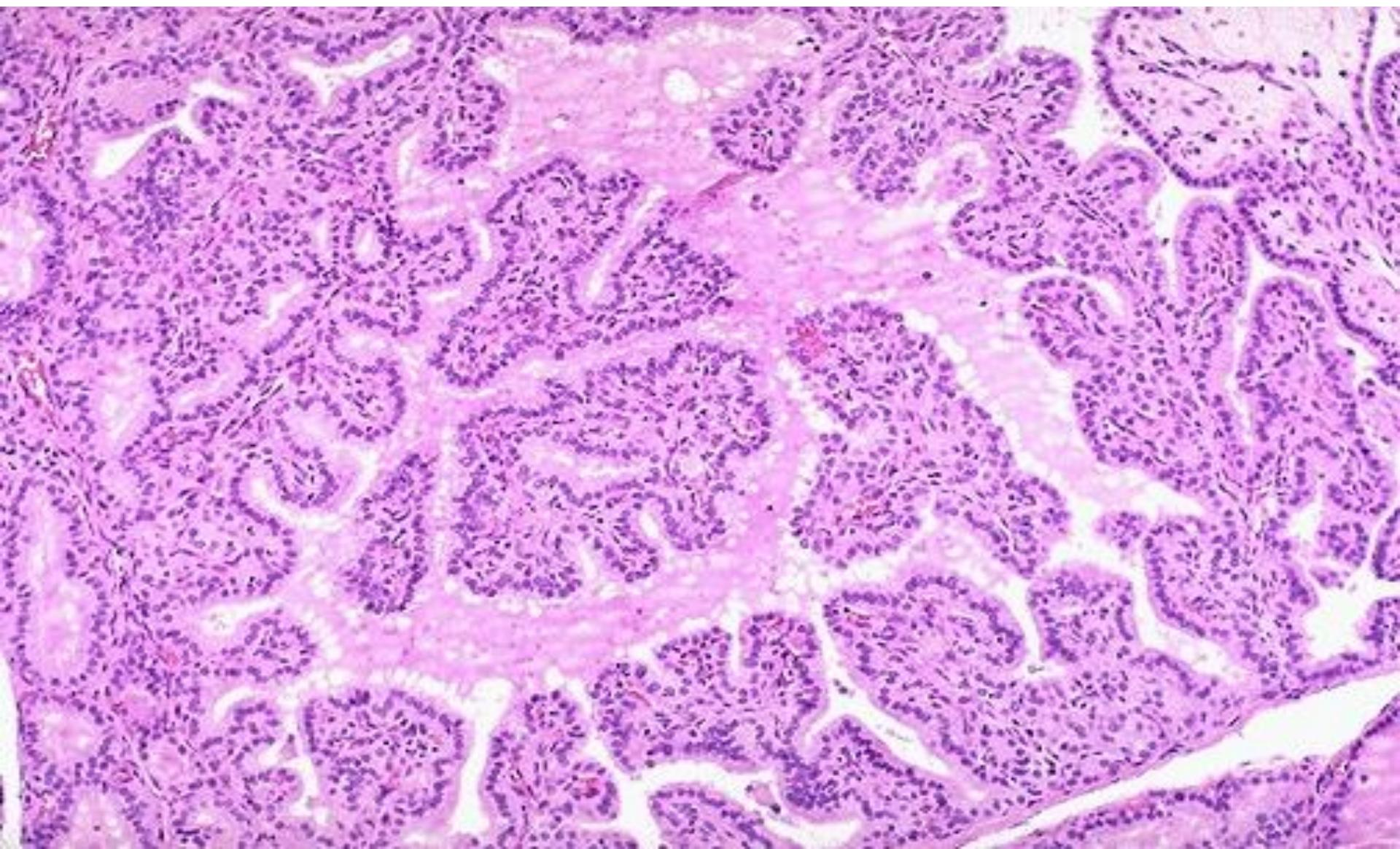

Follicular adenoma



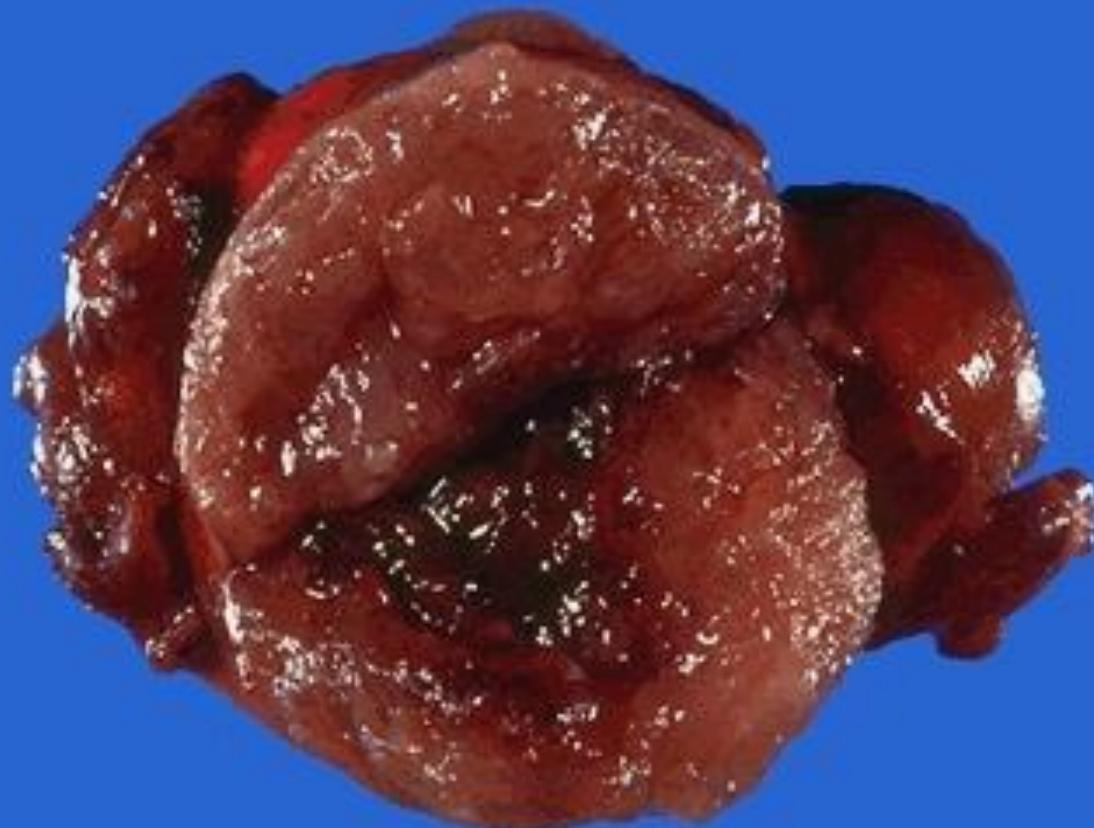

cm

SPECIMEN 1¹-5²-7³-8³ DATE 12-20-83

Follicular adenoma



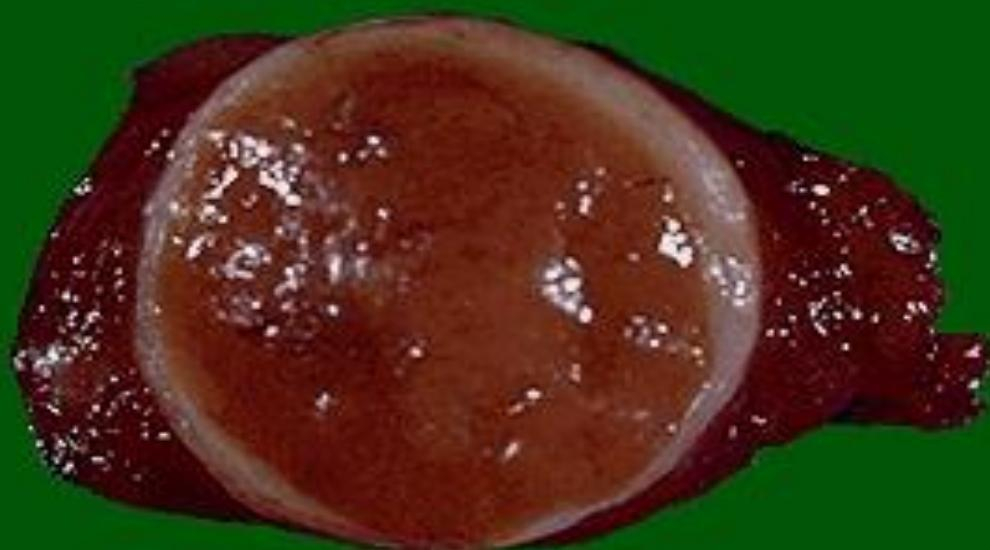

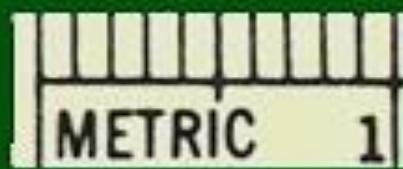

Papillary carcinoma



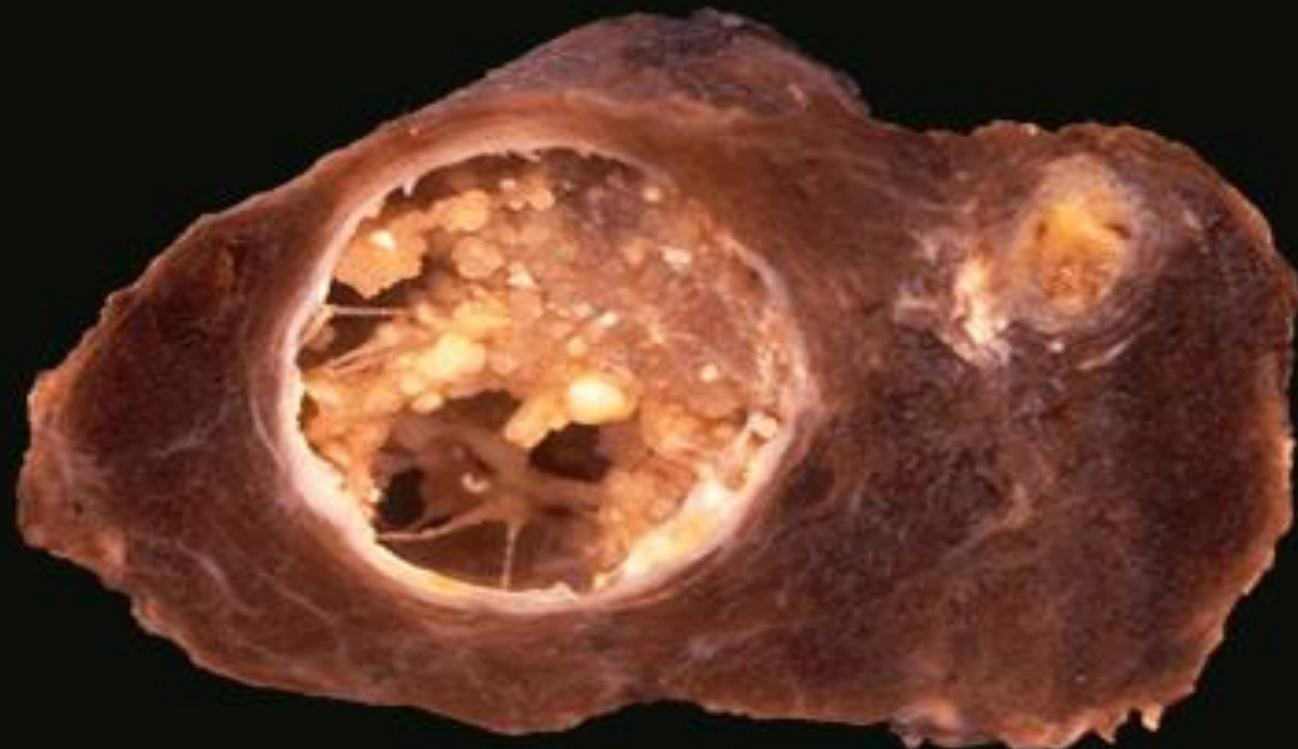

0 1 2 3 4 5

Pathology H.K.U.

Papillary carcinoma

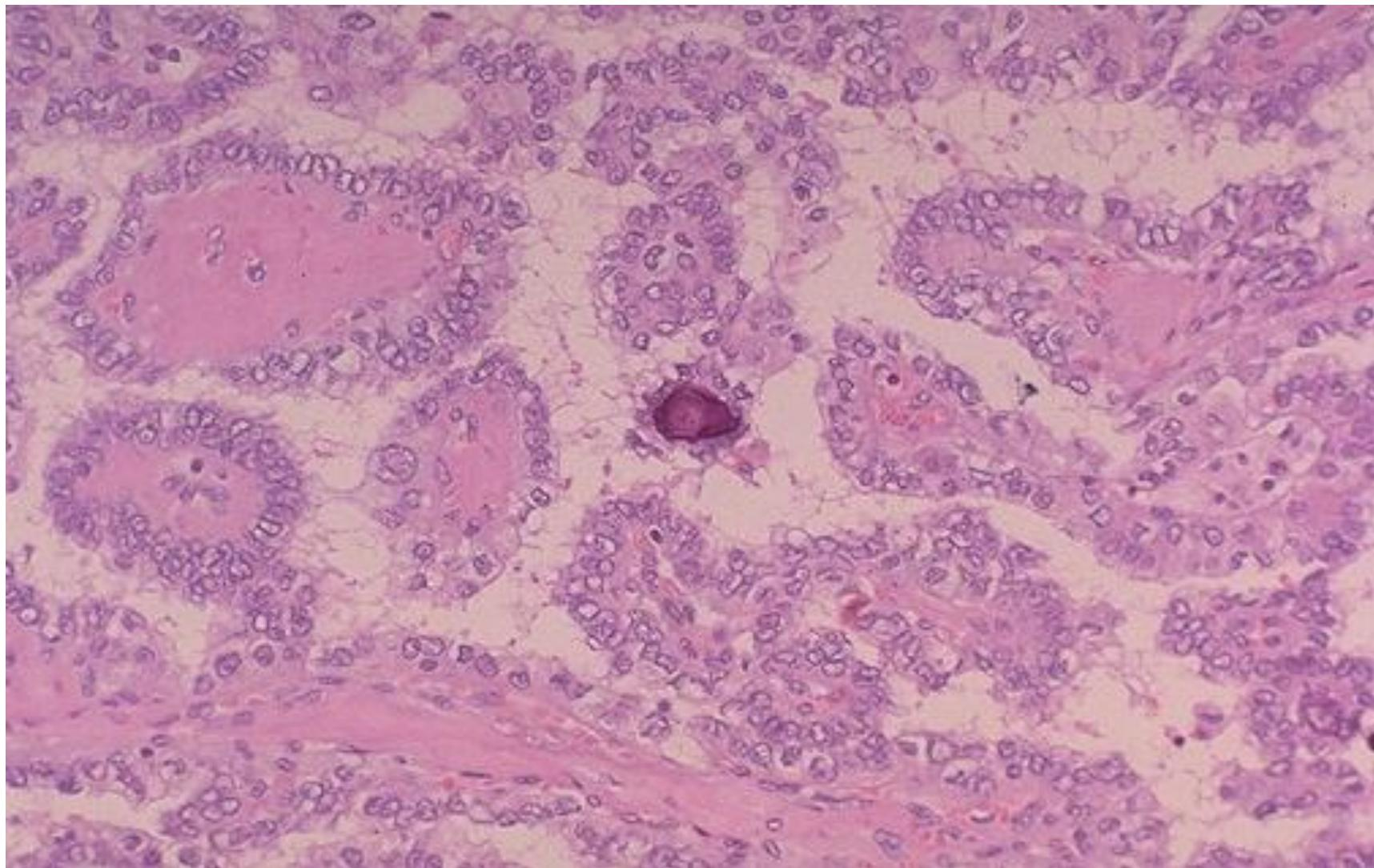

Medullary carcinoma



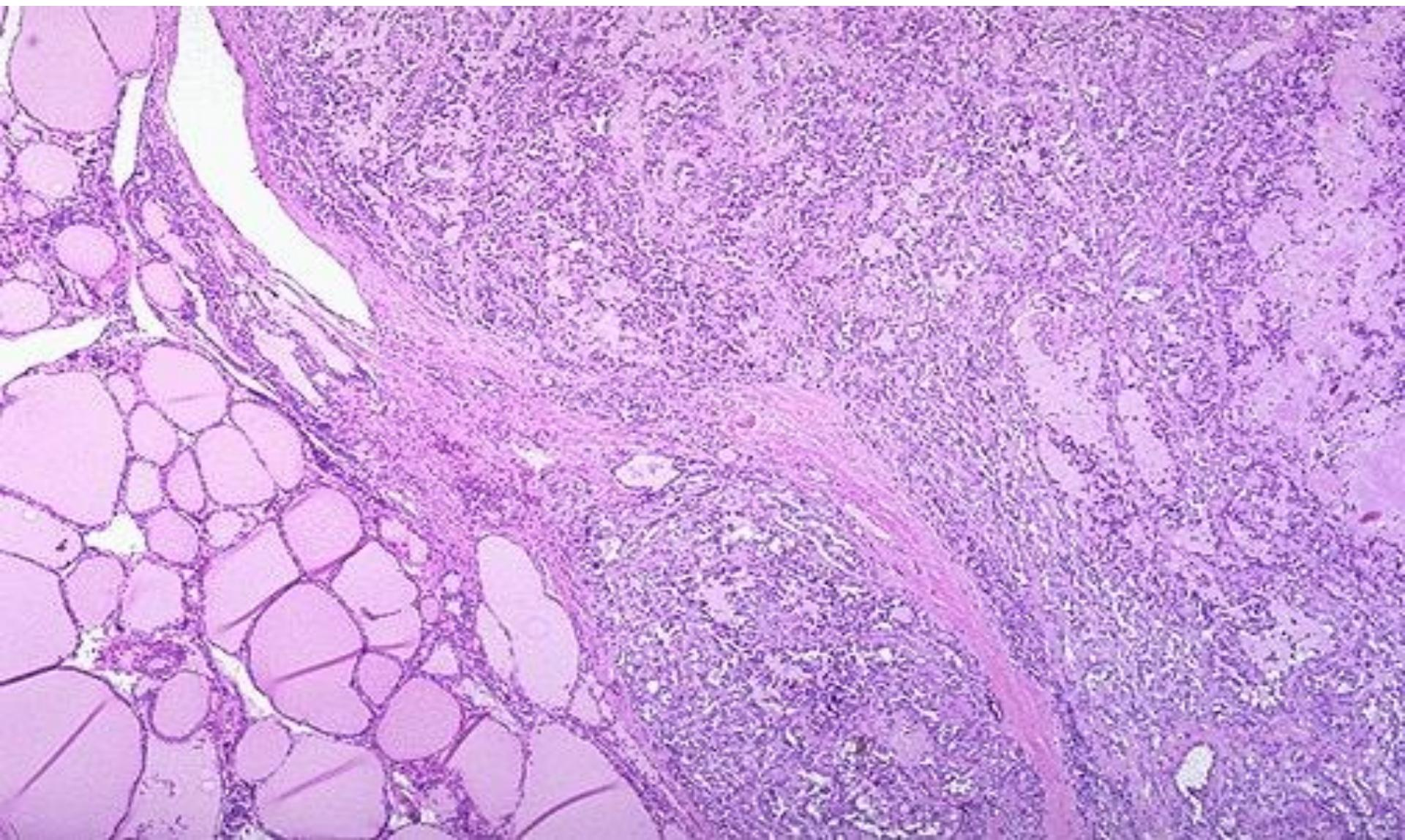

parathyroid adenoma



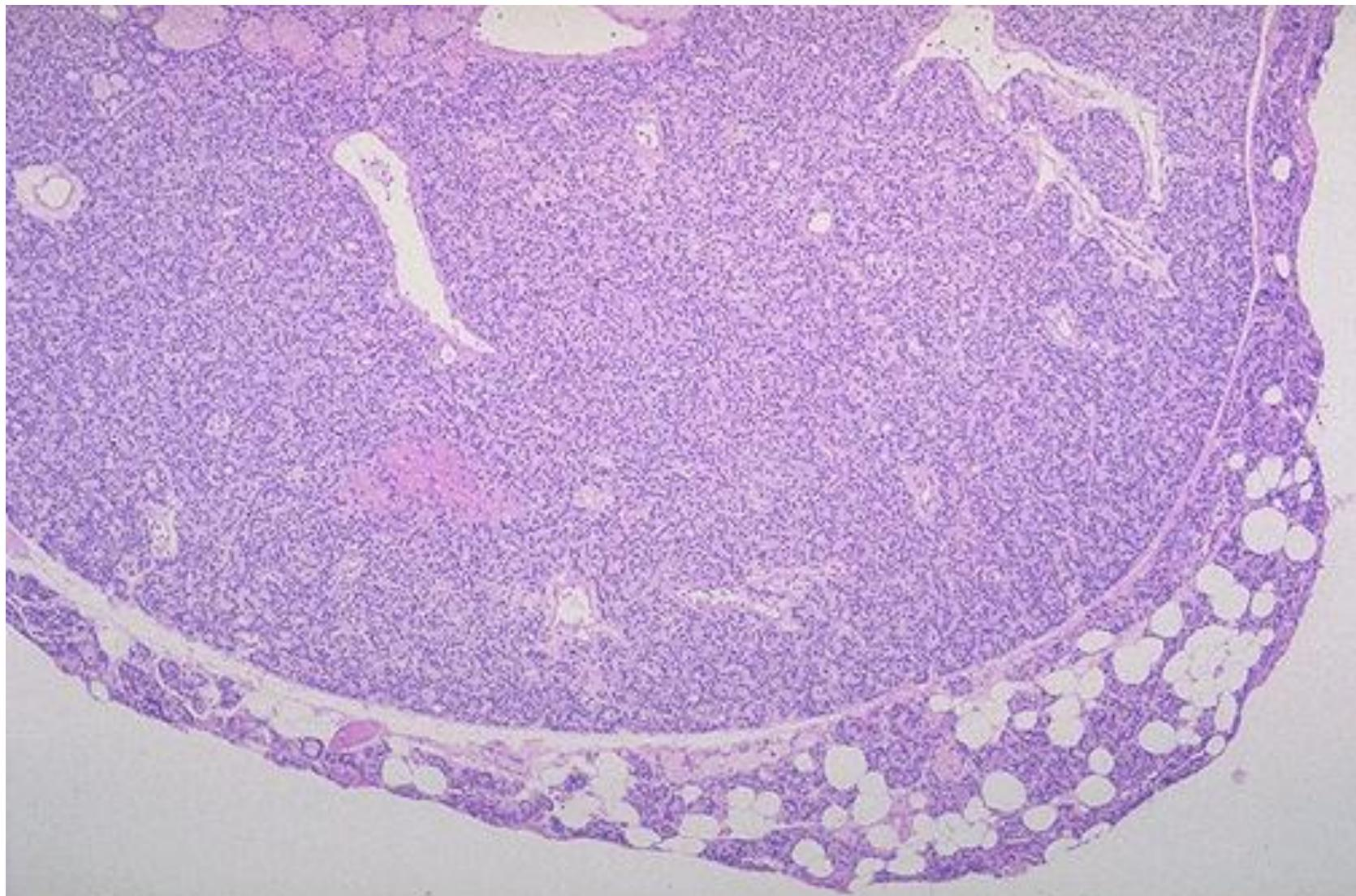

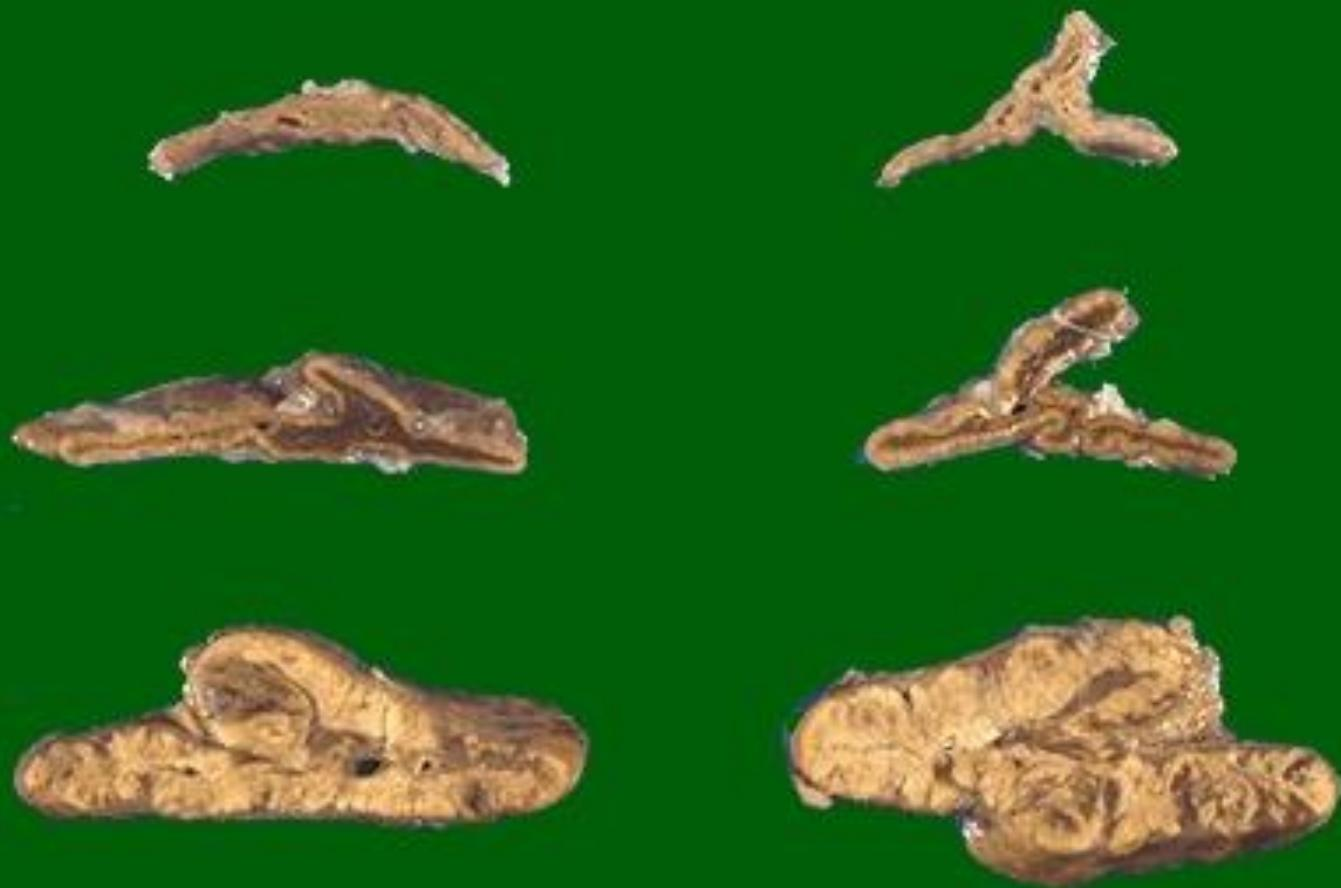

CM 1 2 3 4

Waterhouse-Friderichsen syndrome.



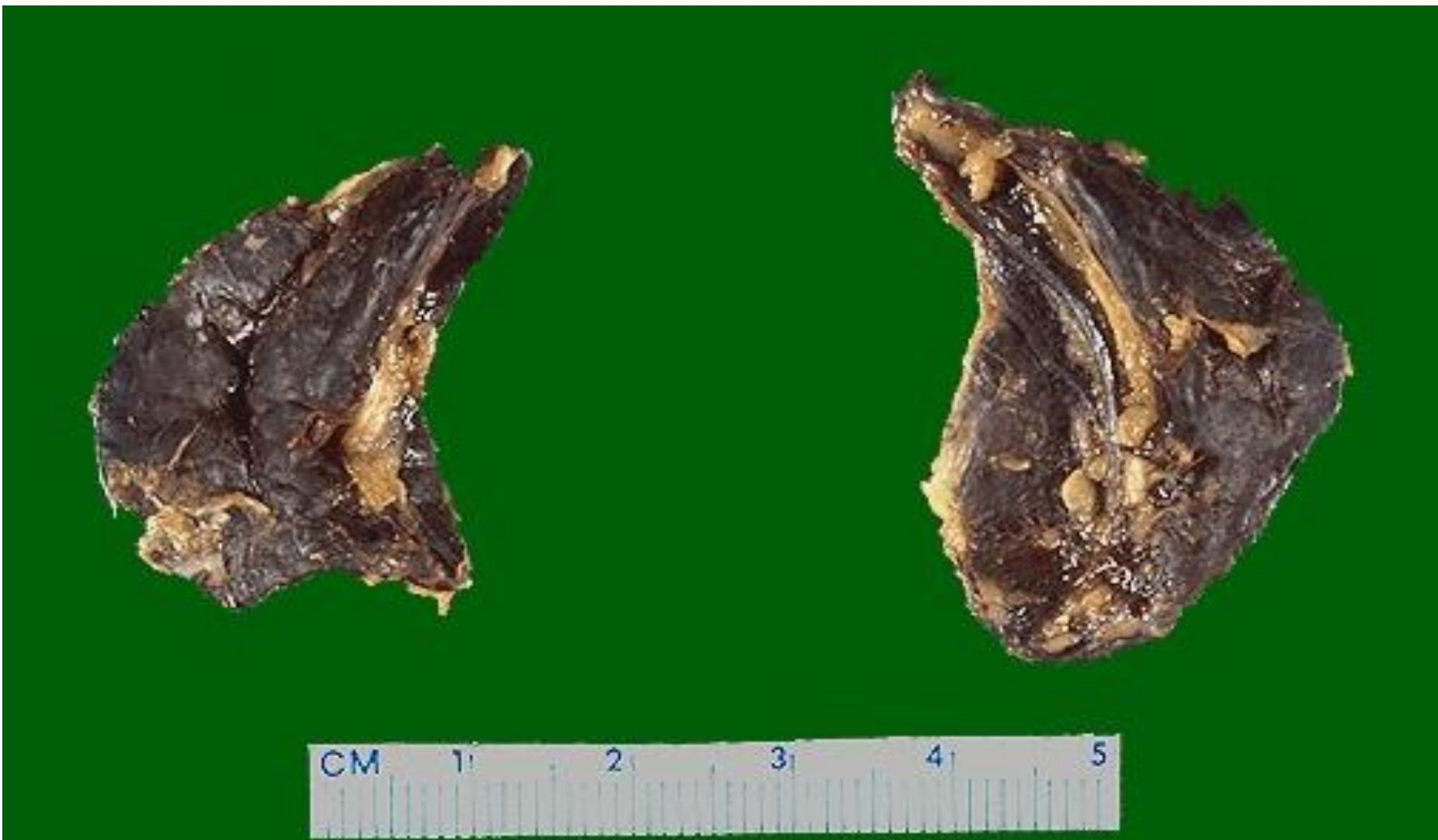

Adrenal hemorrhage



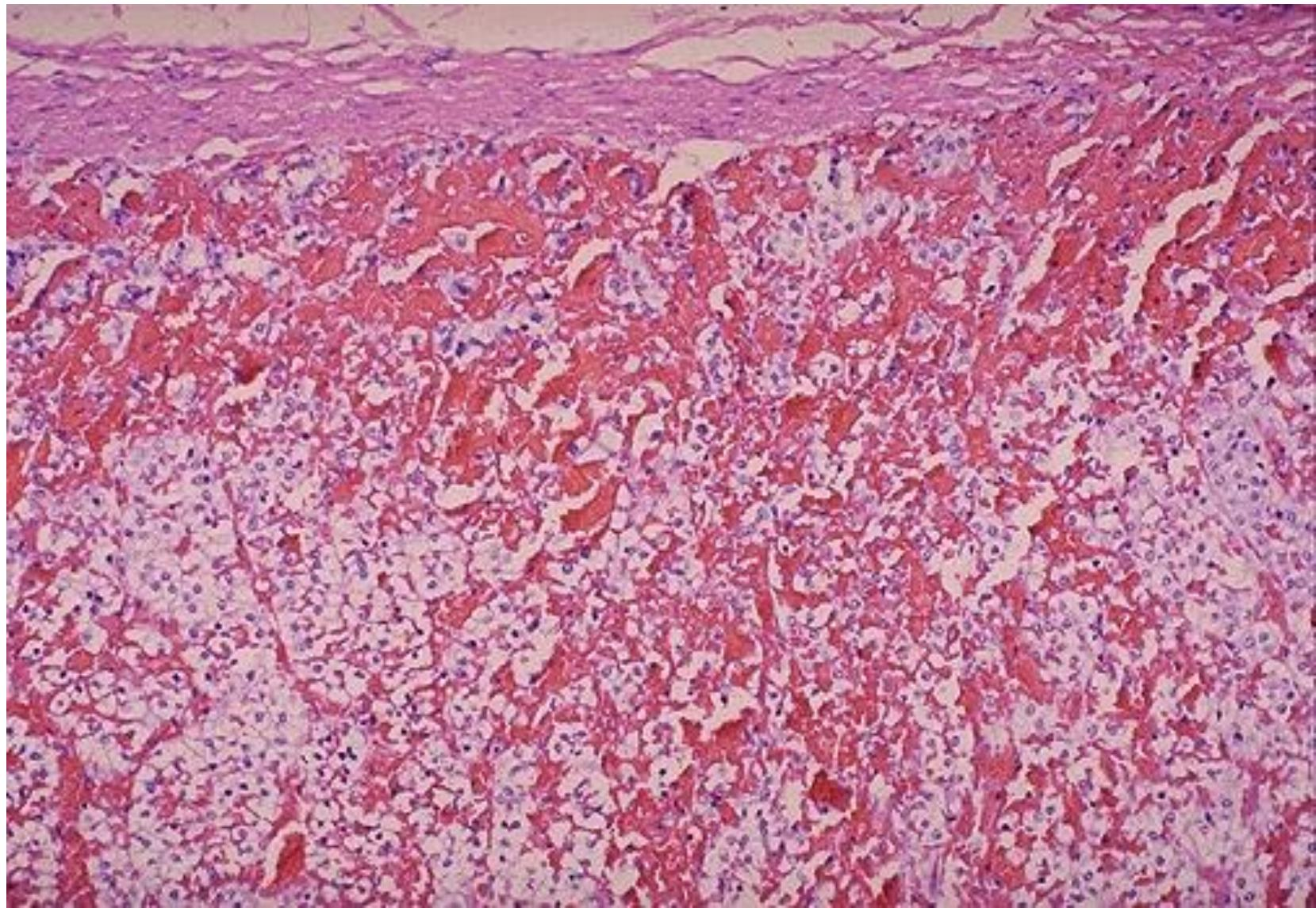

pheochromocytoma demonstrates the chromaffin reaction



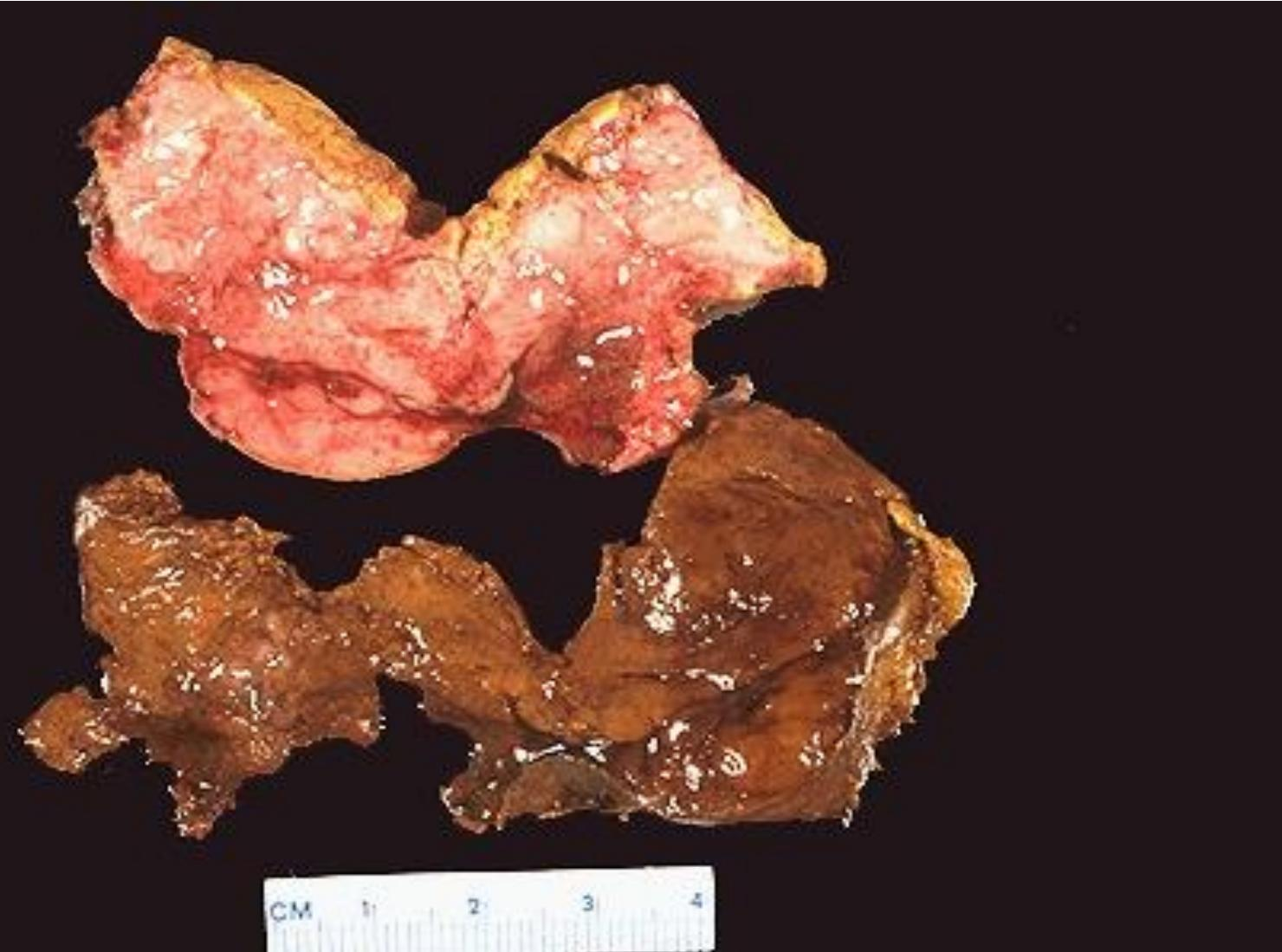

amyloid in many of the islet cells in type II diabetes mellitus.

