

*Dr. J. M. / Dr. A. B. A.*

Please examine the following jars in pathology lab:

- 22/18 → lung infarction
- 32/14 → bowel infarction
- 21/17 → early atherosclerosis (fatty streaks)
- 27/17 → advanced atherosclerosis
- 46/17 → aortic dissection
- 25/17 → lt ventricular hypertrophy
- 4/17 → old myocardial infarction



22/18 -Lung infarction



32/14 - Bowel infarction



21/17 -Early Atherosclerosis

27/17 -Advanced Atherosclerosis



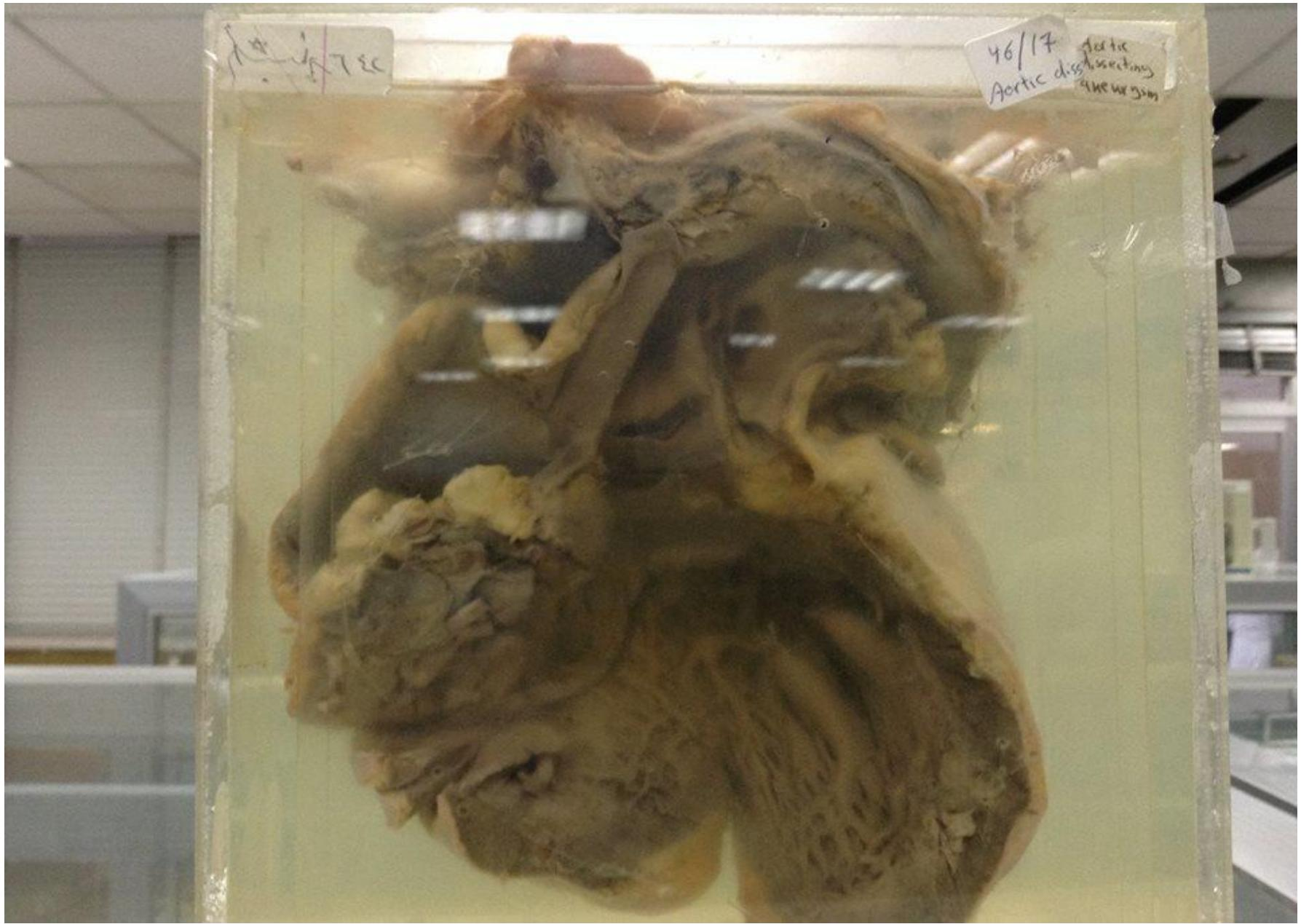

46/17 -Aortic dissection

25/17  
A

Left ventricle  
<sup>or</sup>  
hypertrophy



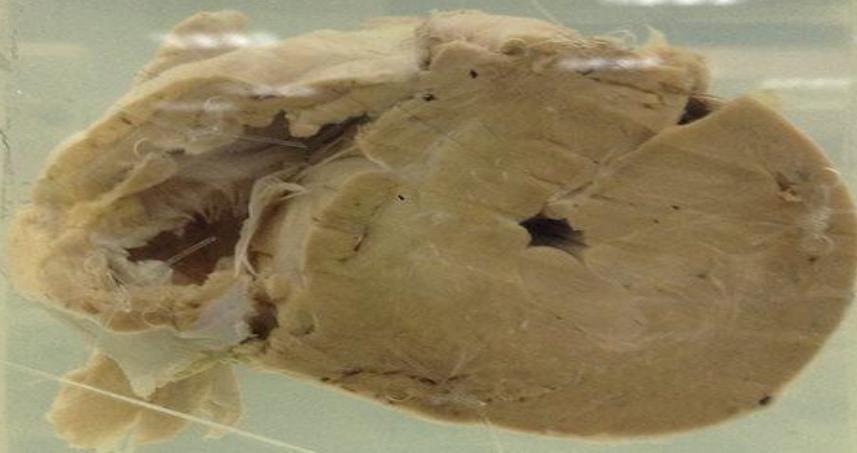

PREPARED - MOUNTED BY DR. / READ MORKOS.

25/17 -Left ventricular hypertrophy



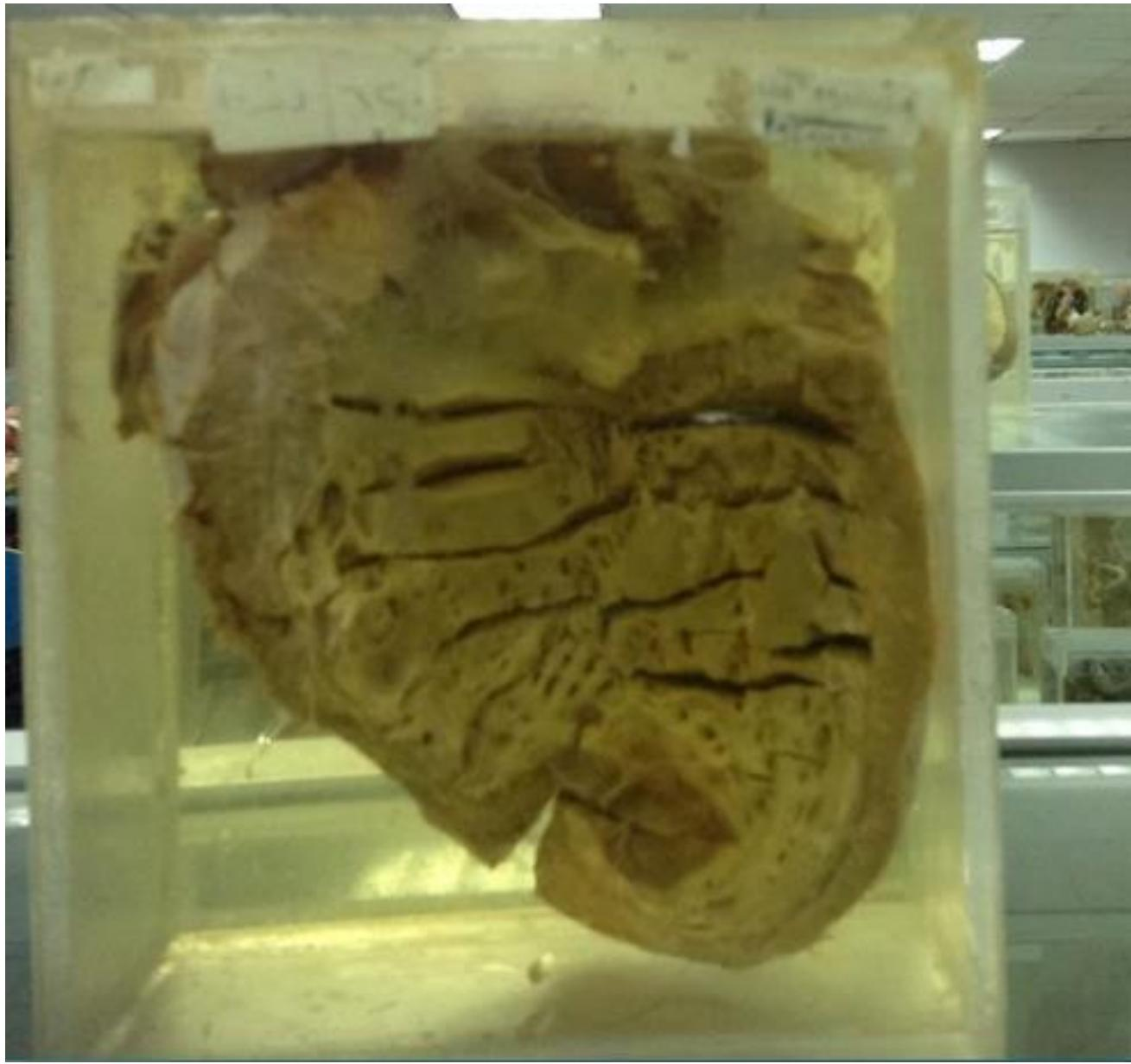

4/17 -Old myocardial infarction